



ГАСТРОСКОПИЯ



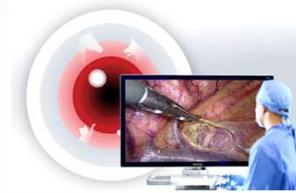

Показания:

- **Vomitus chronica**
- **Hematemesis**
- **Melena**
- **Observatio:**
 - **Corpora aliena**
 - **Gastritis**
 - **Neoplasia**

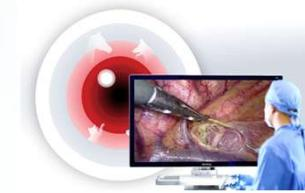

- **Избор на диагностичен план**
 - **АНАМНЕЗА И КЛИНИЧЕН ПРЕГЛЕД**
 - **ПАРАКЛИНИЧНИ ИЗСЛЕДВАНИЯ**
 - **НАТИВНА РЕНТГЕНОГРАФИЯ**
 - **ЕХОГРАФСКО ИЗСЛЕДВАНЕ**
 - **КОНТРАСТНА РЕНТГЕНОГРАФИЯ**
 - **ГАСТРОСКОПИЯ**



АНАТОМИЧНИ БЕЛЕЖКИ





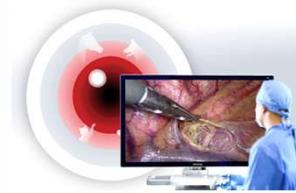

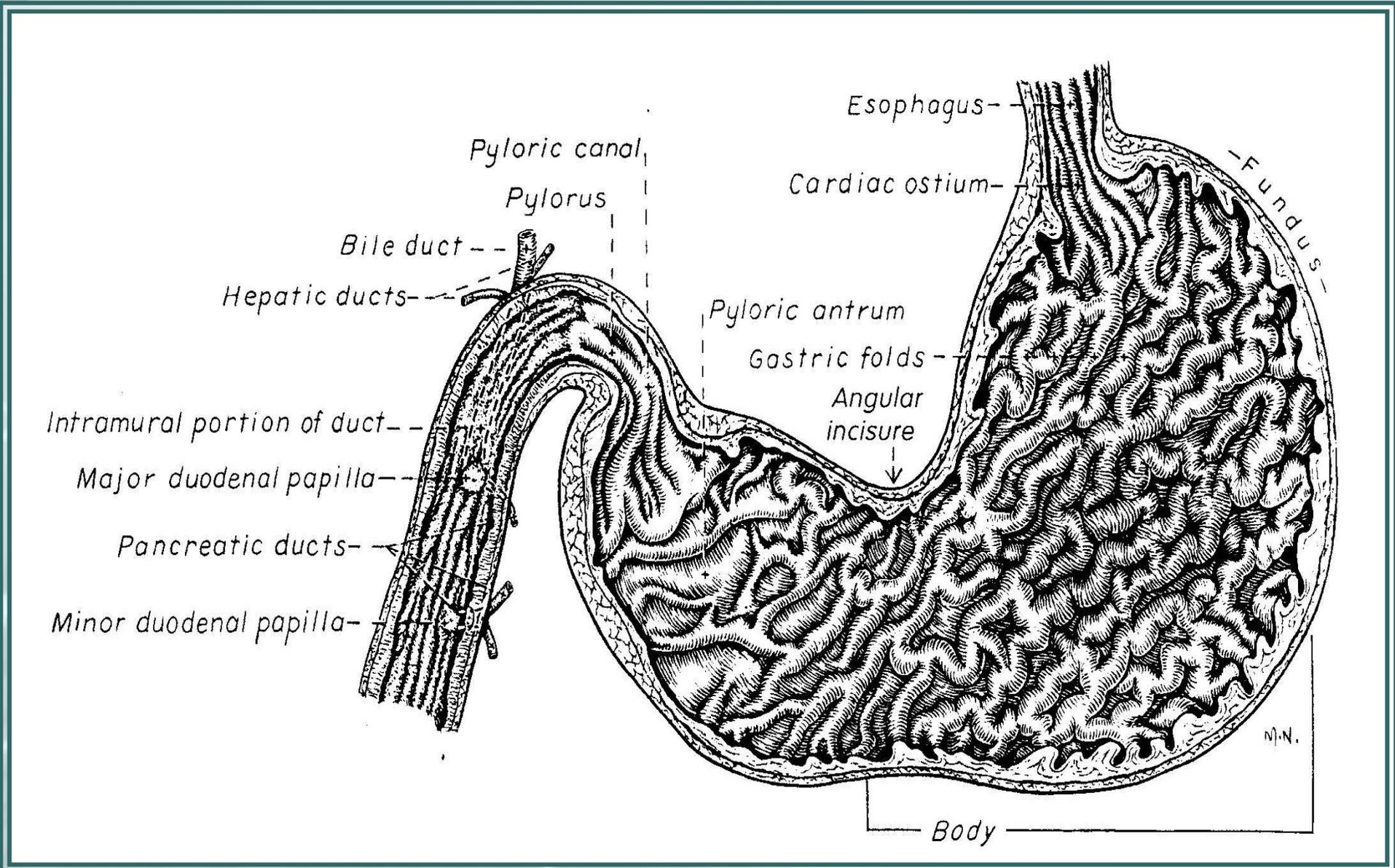

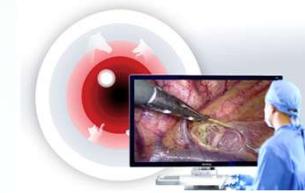

esophagus

fundus

antrum pyloricum

corpus

pylorus

omentum

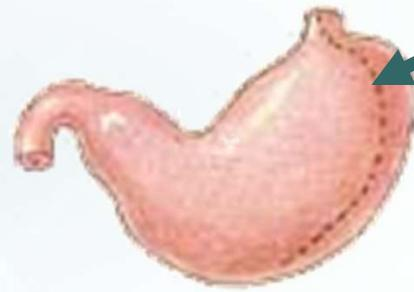

линия на
пазреза
хранопрово

Д

Фундусна част
на стомаха

кардиална
част на
стомаха



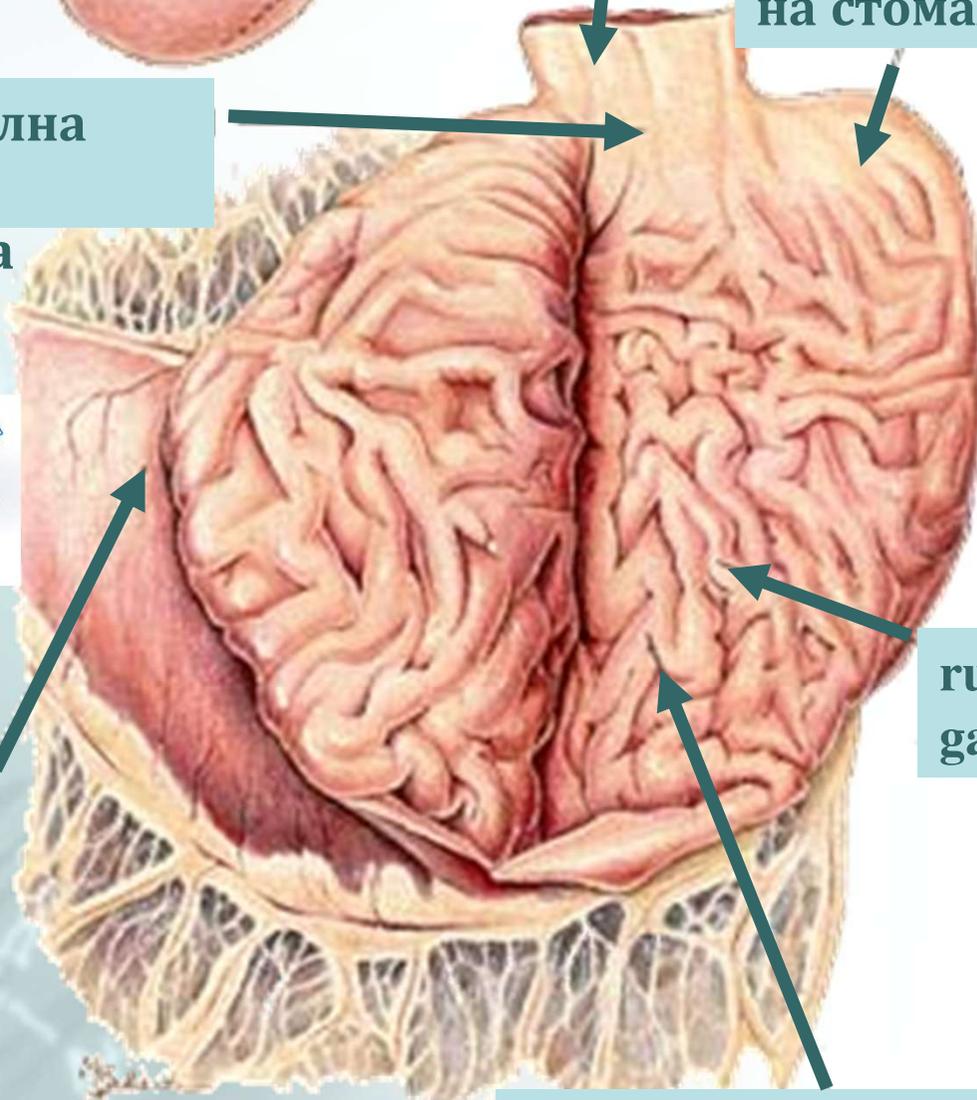

rugae
gastricae

antrum
pyloricum

ТЯЛО на стомаха

Проф. Диан Канъко

infinita
academy
Въведение в ендоскопията
ОСНОВНО НИВО
10-11 март 2026 г.







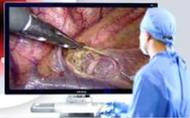

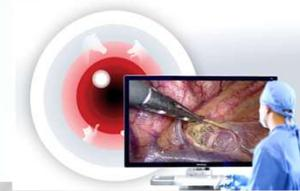

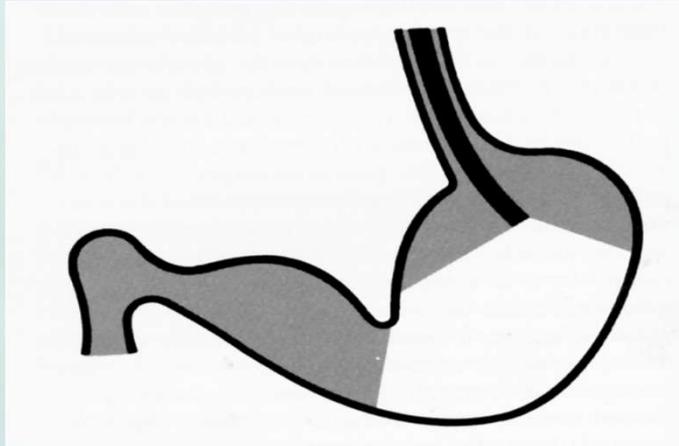

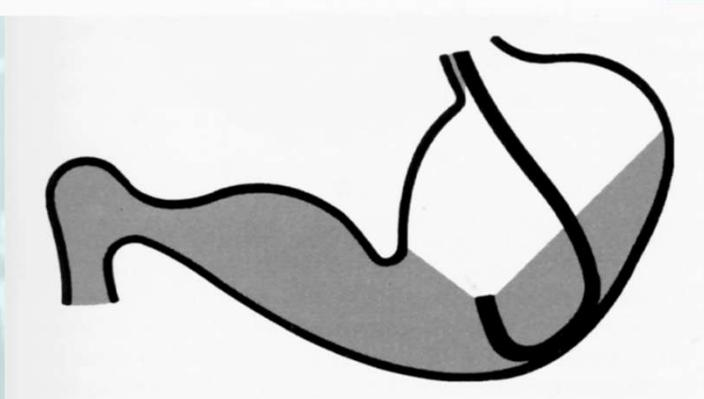

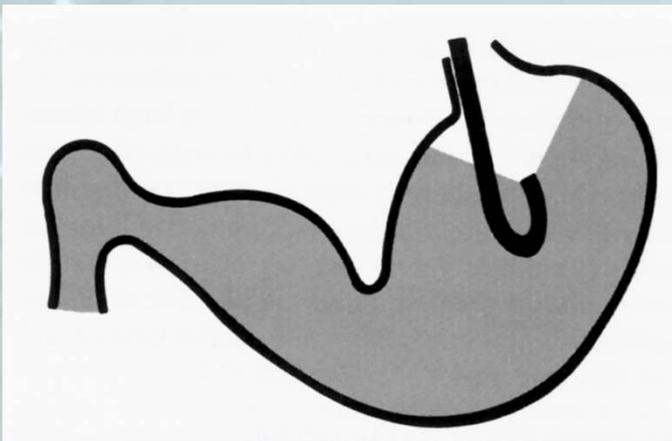

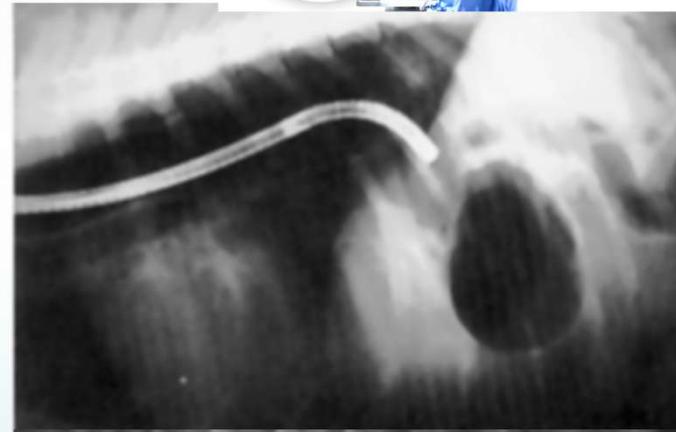

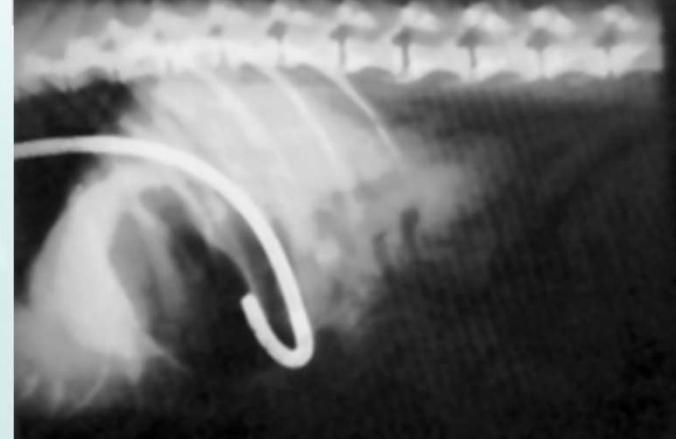

СТОМАХ



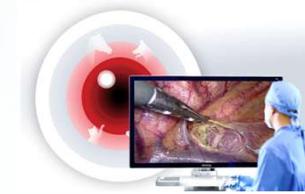

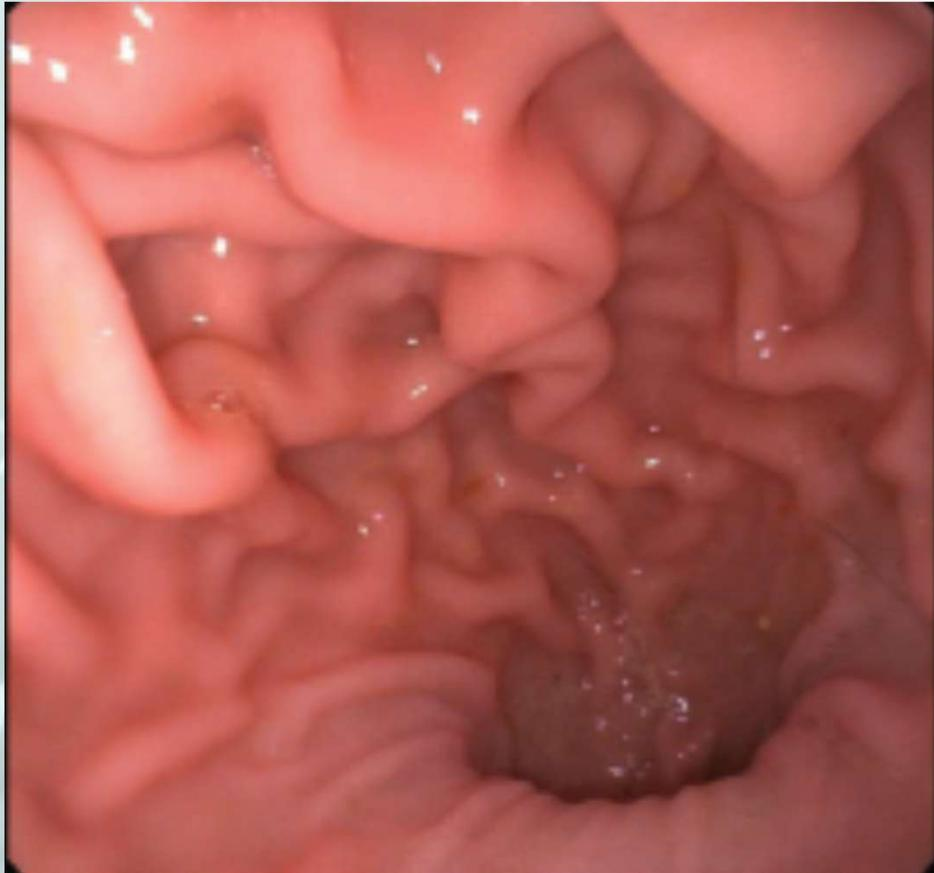

КОТКА

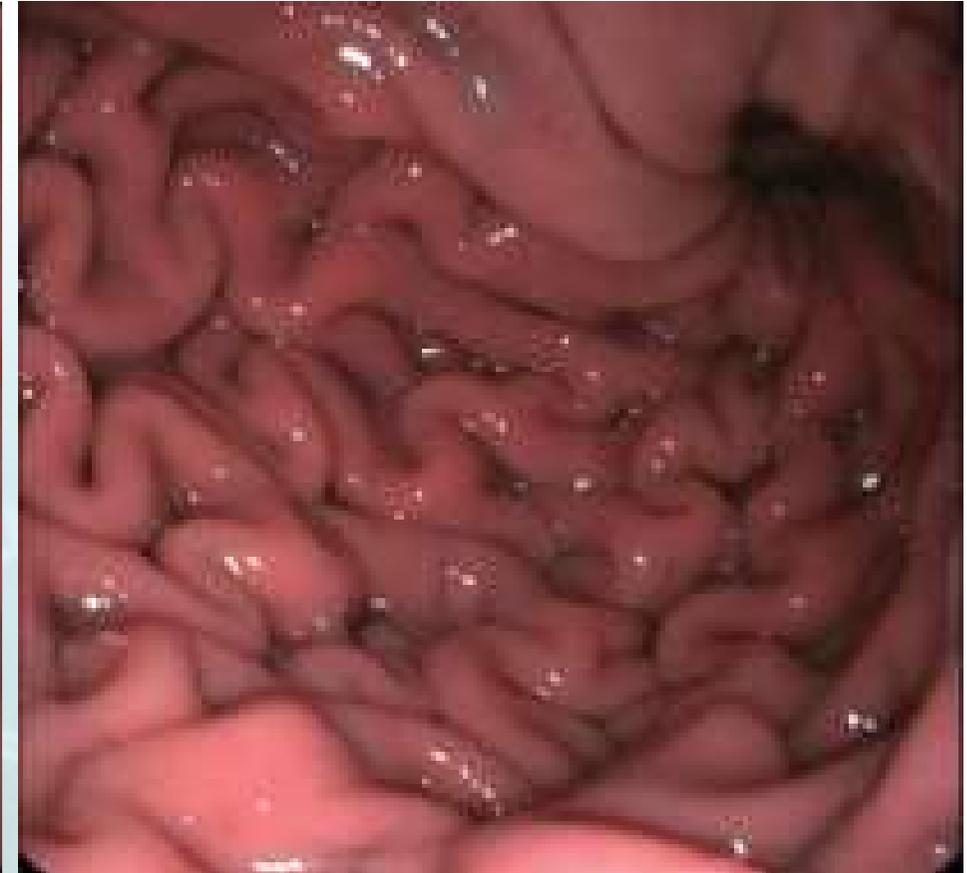

КУЧЕ



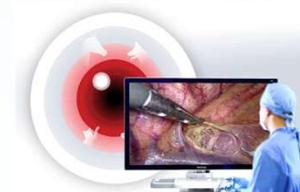

DILATATIO





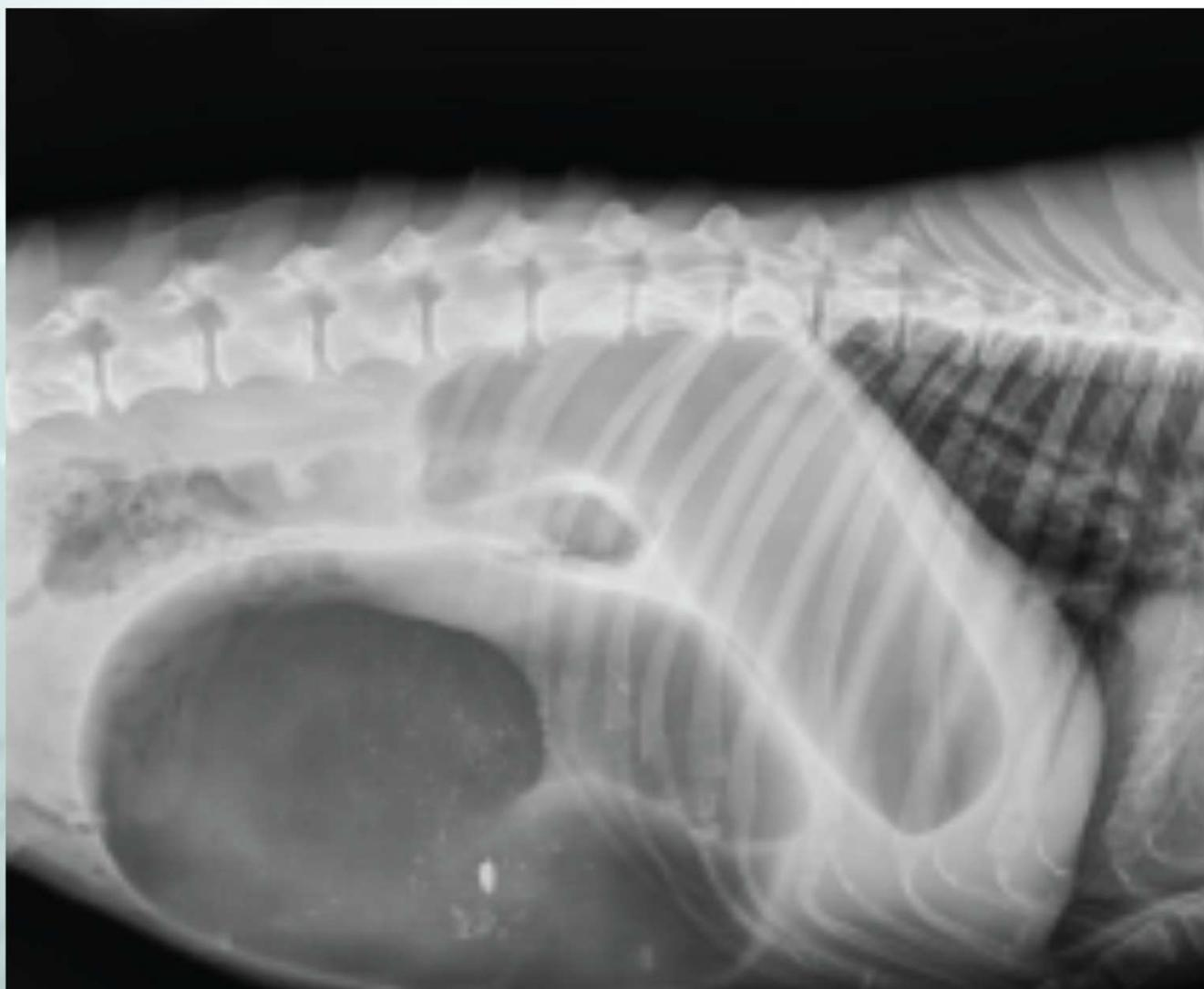

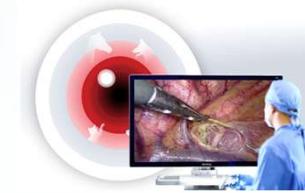

значително количество стомашна течност



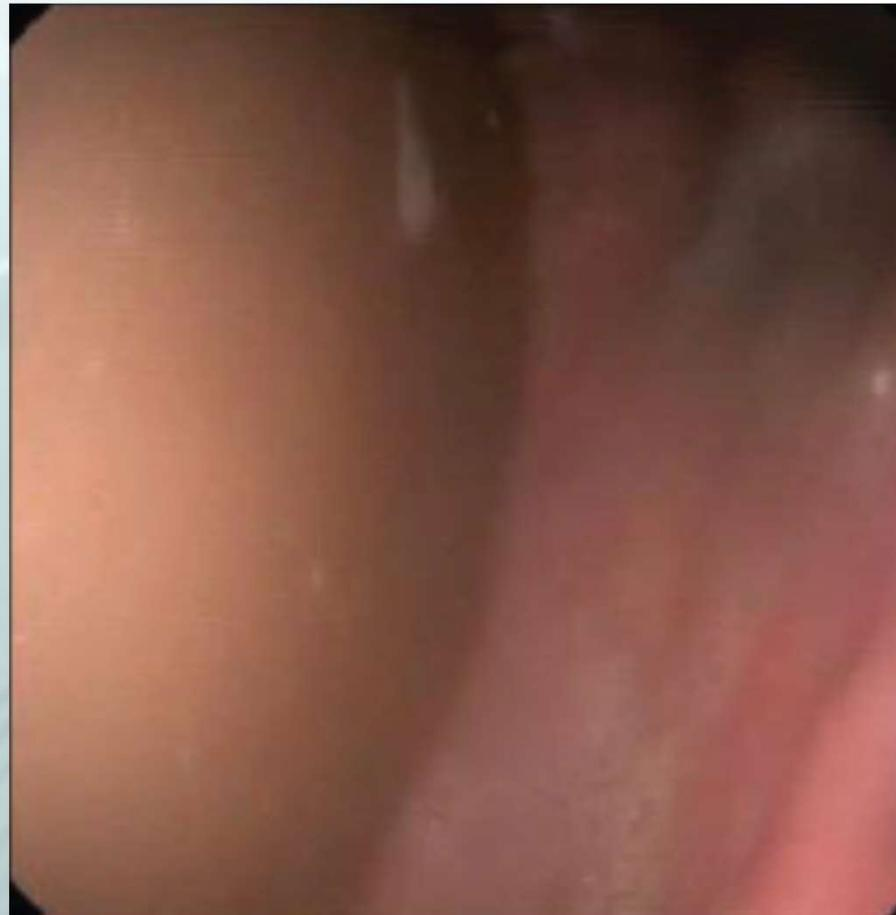

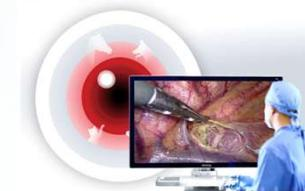

Засмукване при аспирация

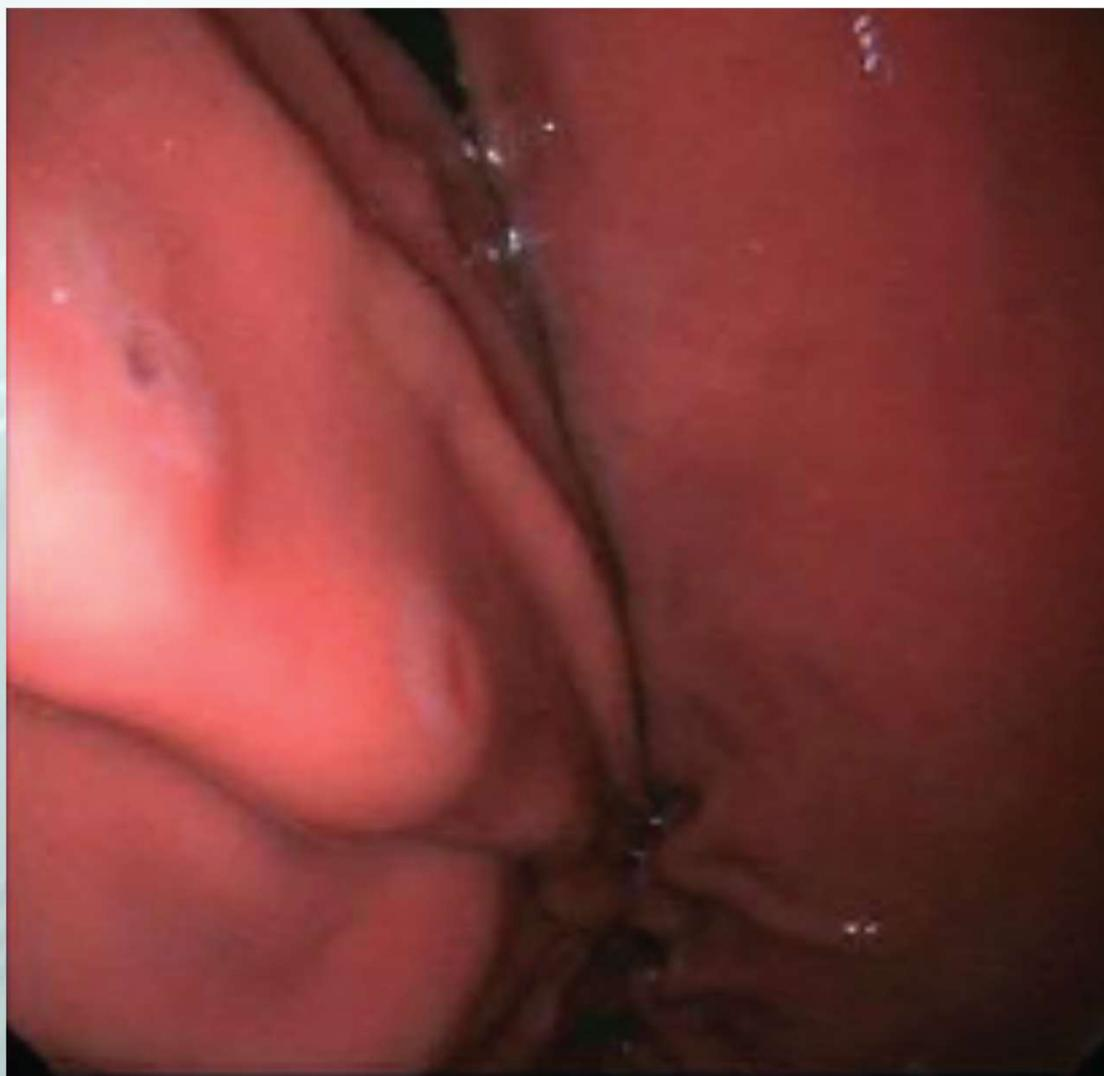

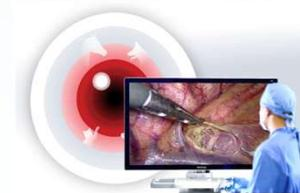

Дренажна стомашна сонда





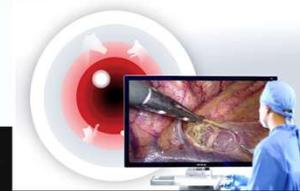

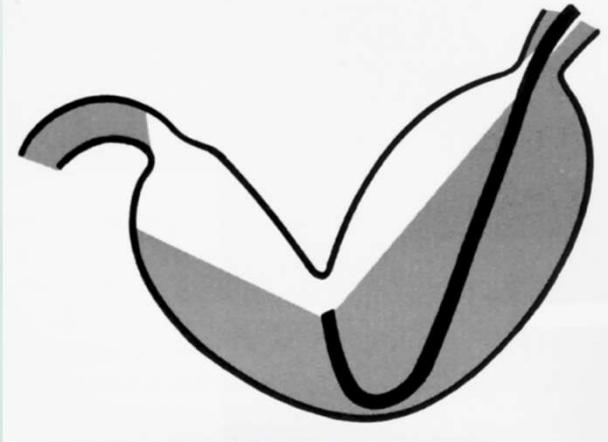

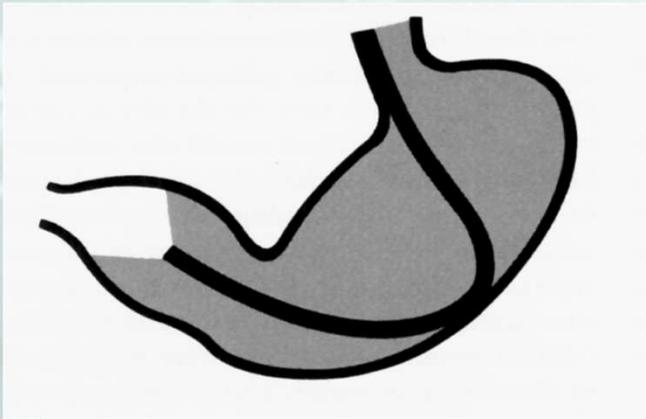

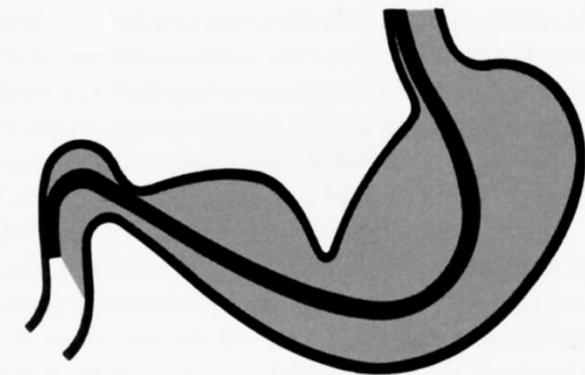

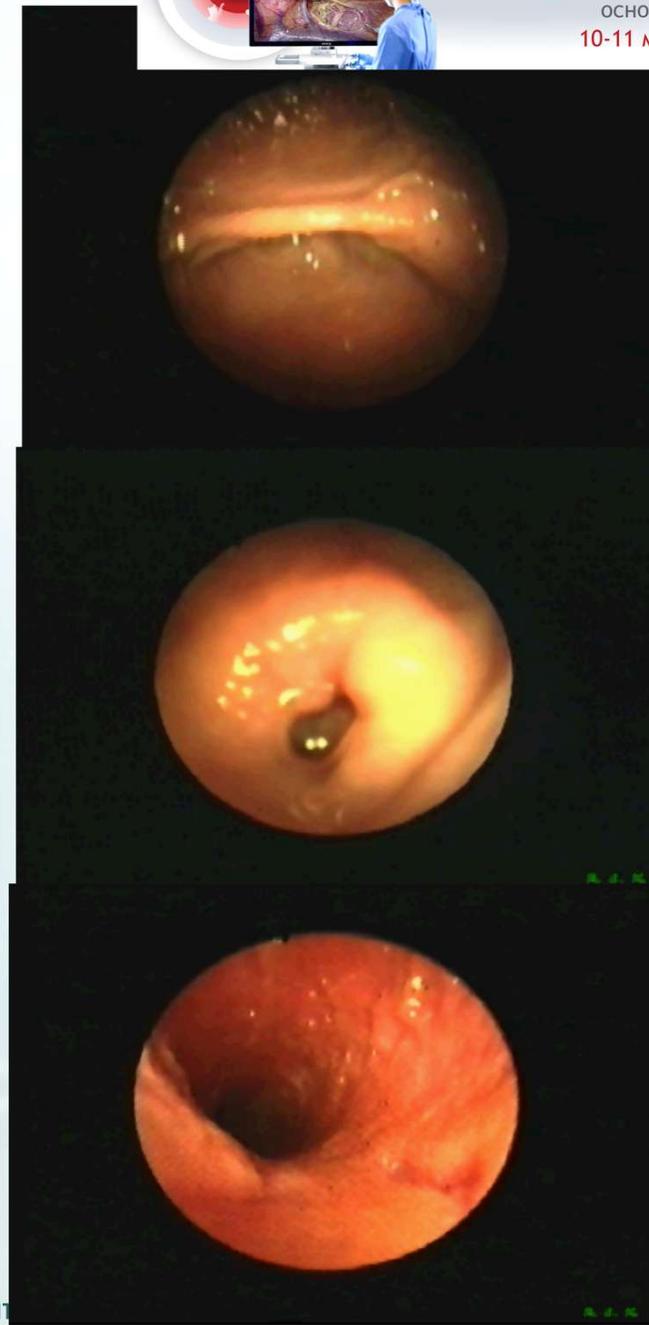

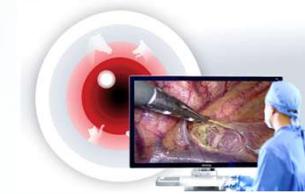

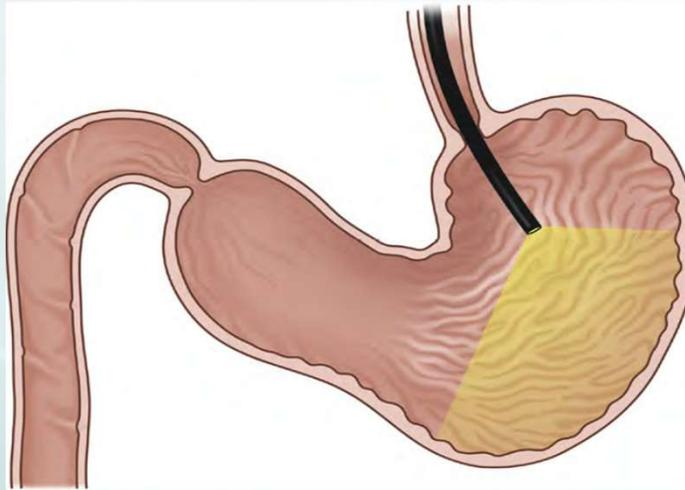

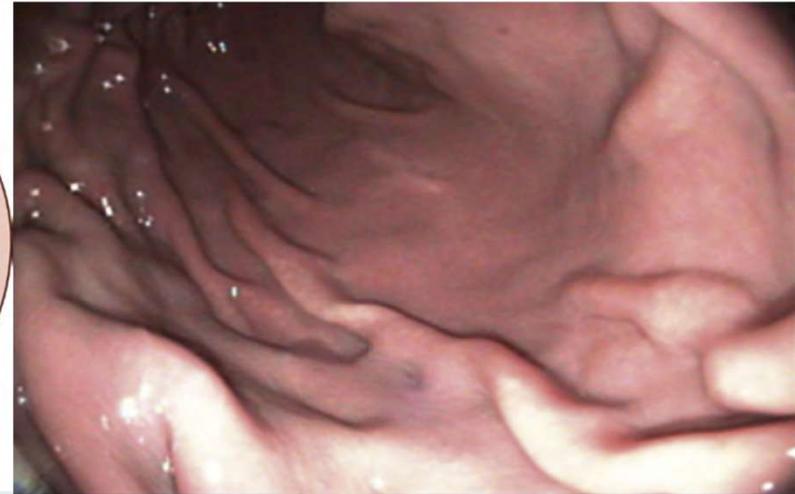

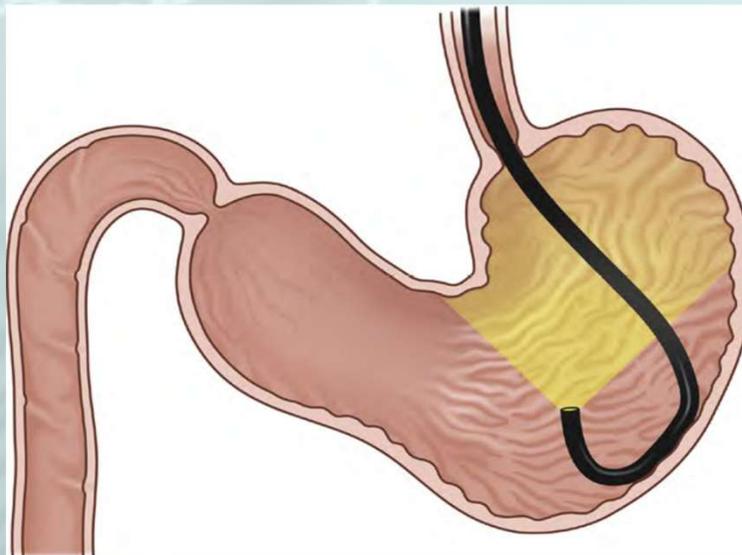

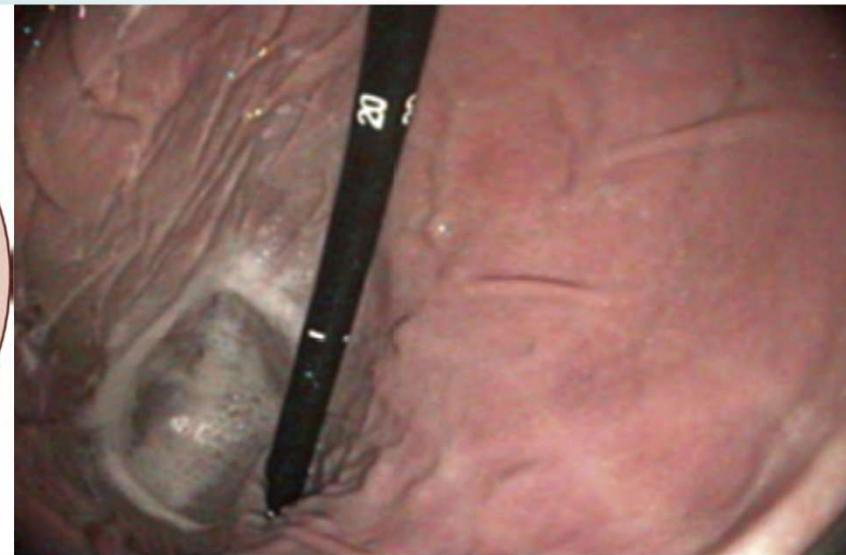

АНГУЛУС



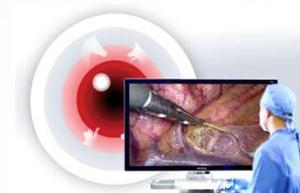

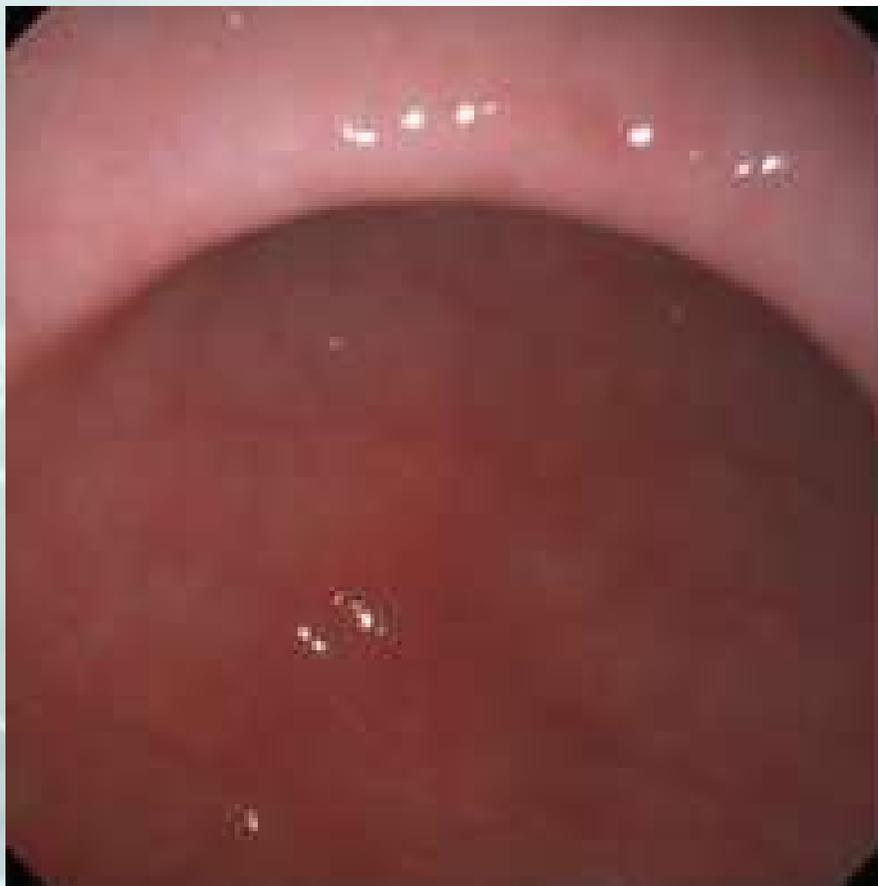

КОТКА

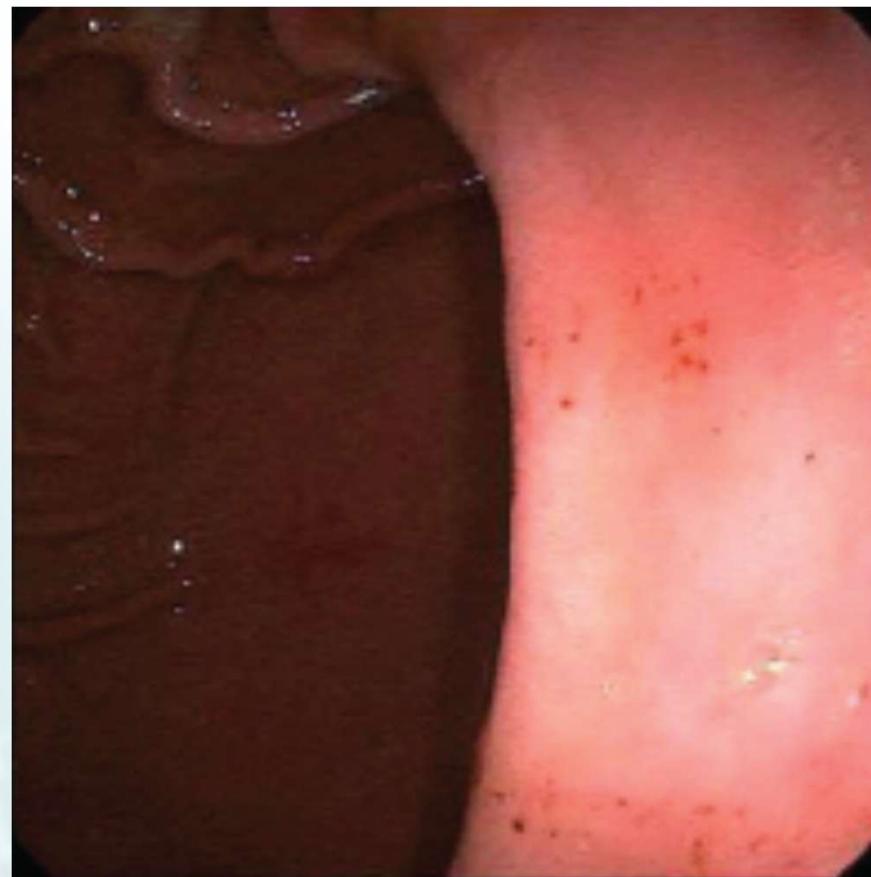

КУЧЕ



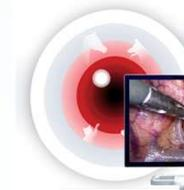

АНГУЛУС ФРОНТАЛНО







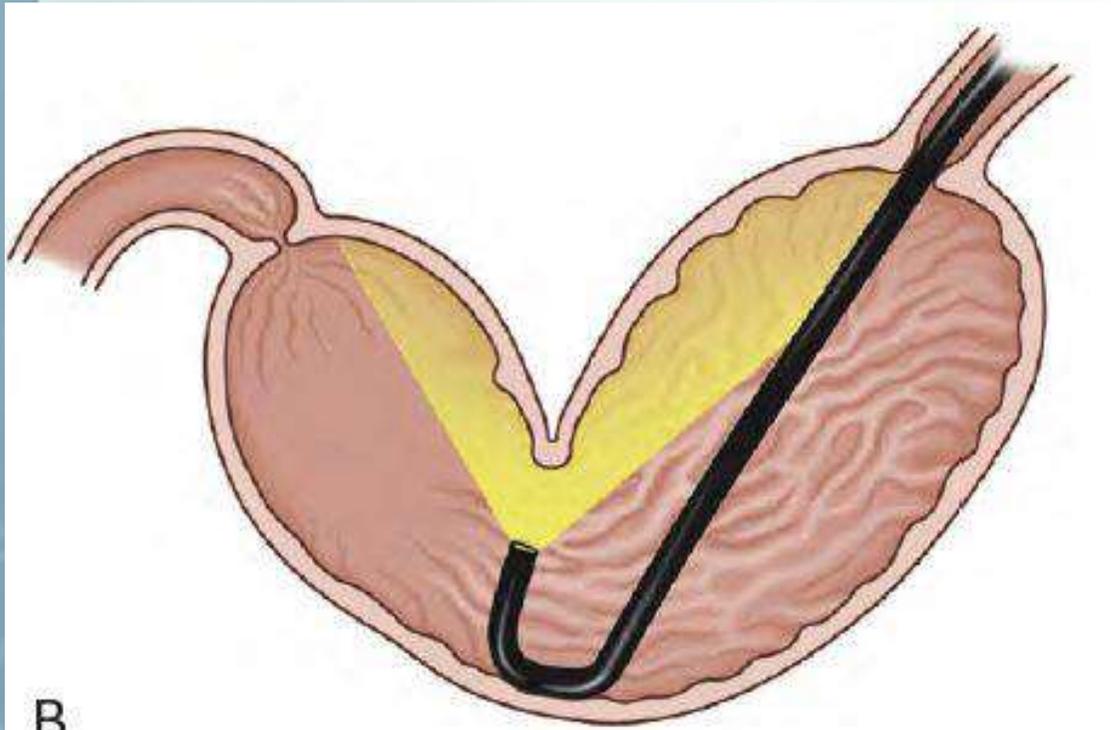

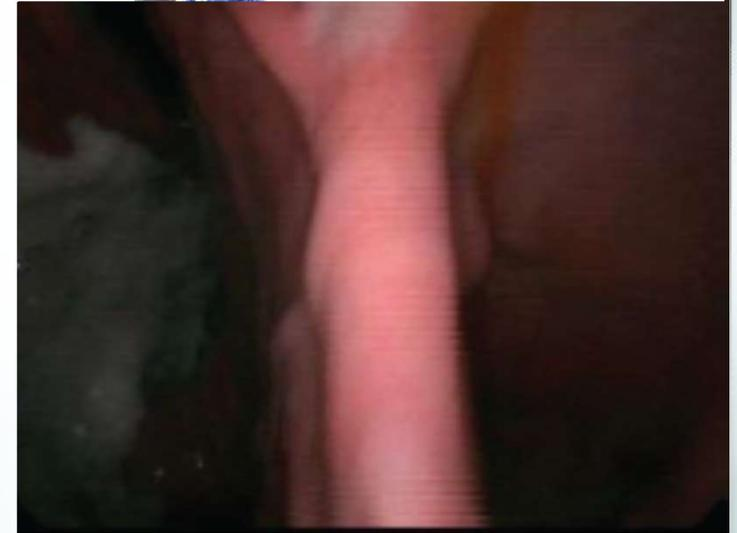

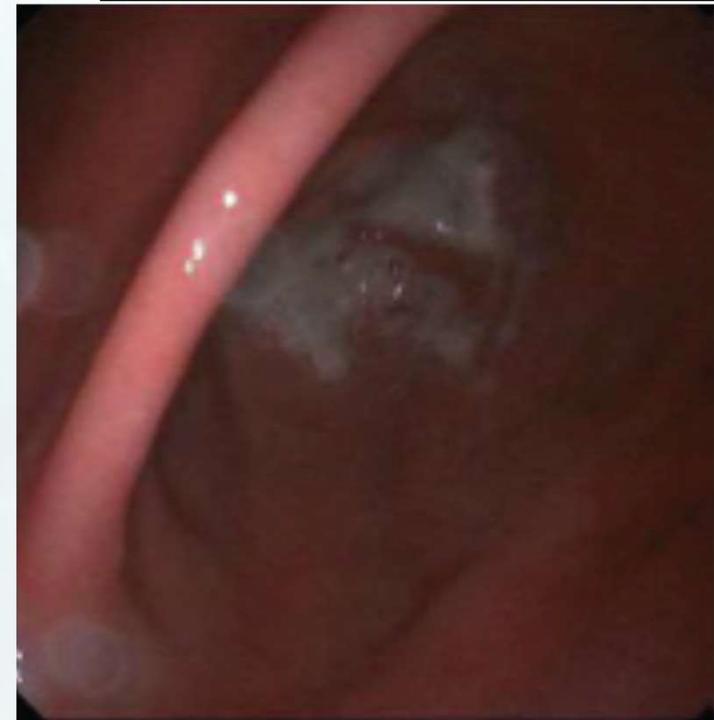

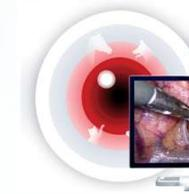

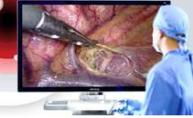

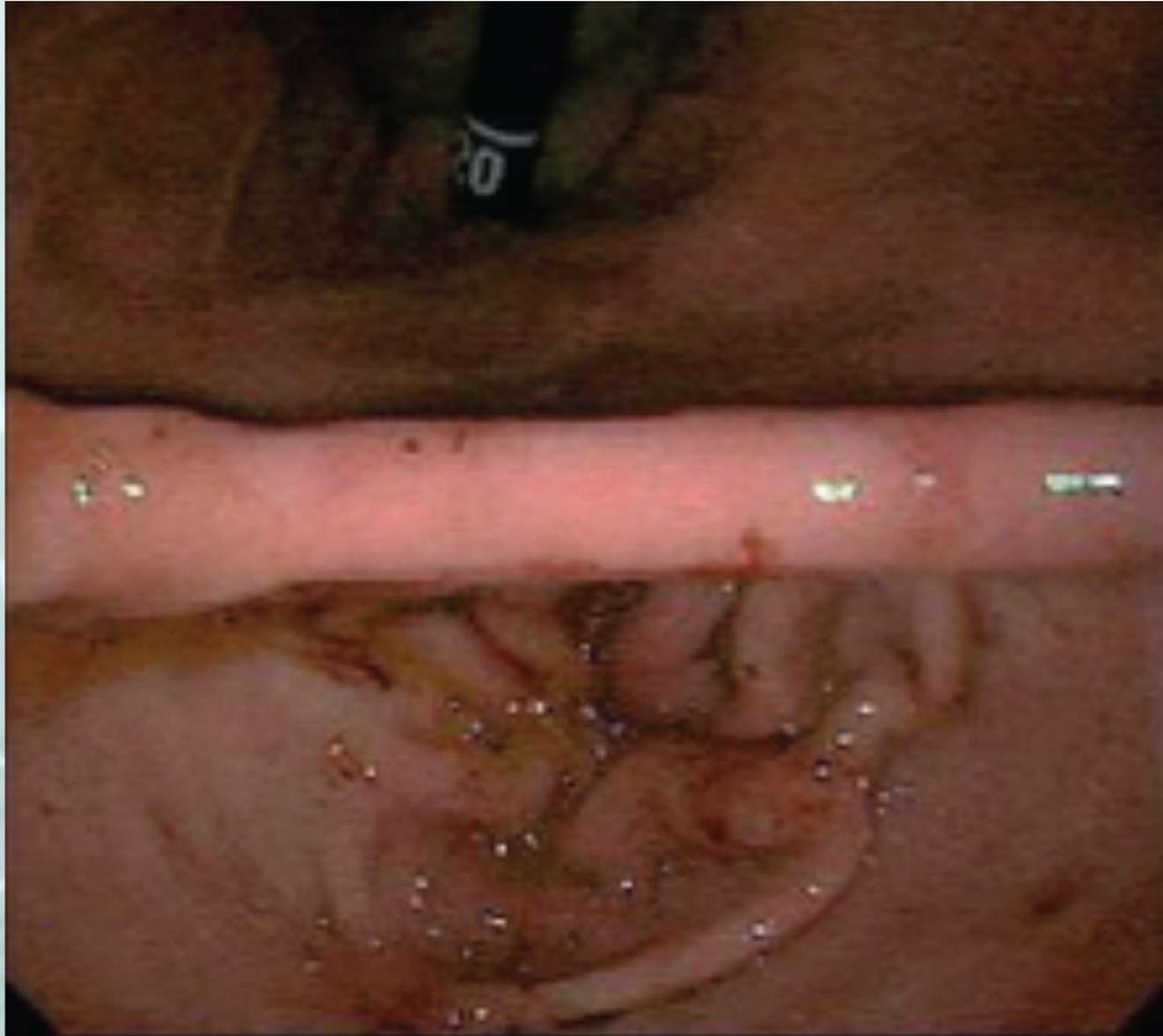

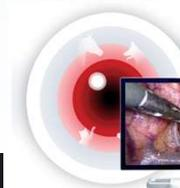

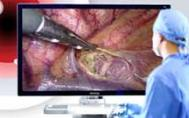

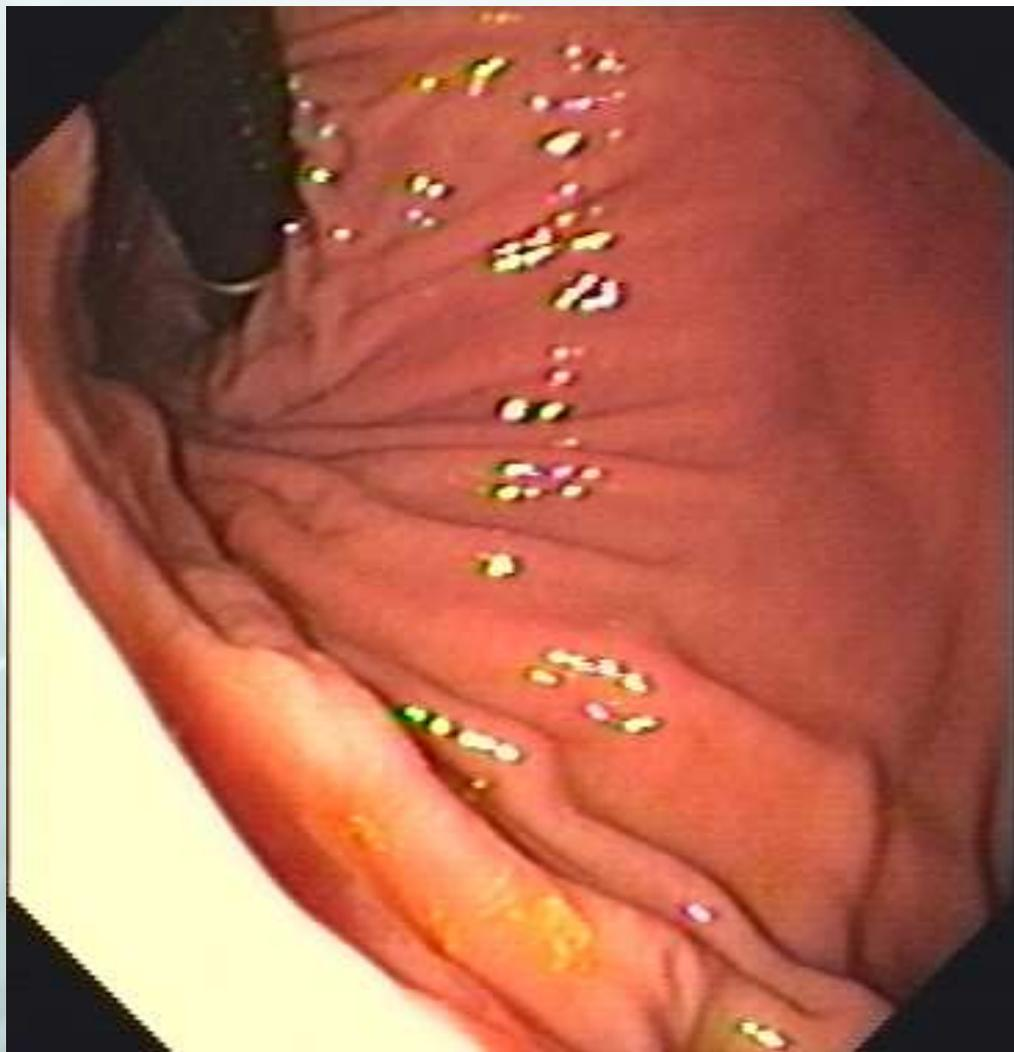

FUNDUS



N.B.



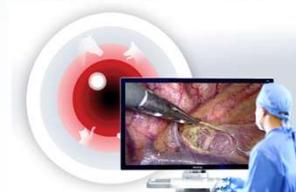

CARDIA



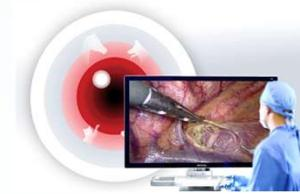

КУЧЕ

КОТКА

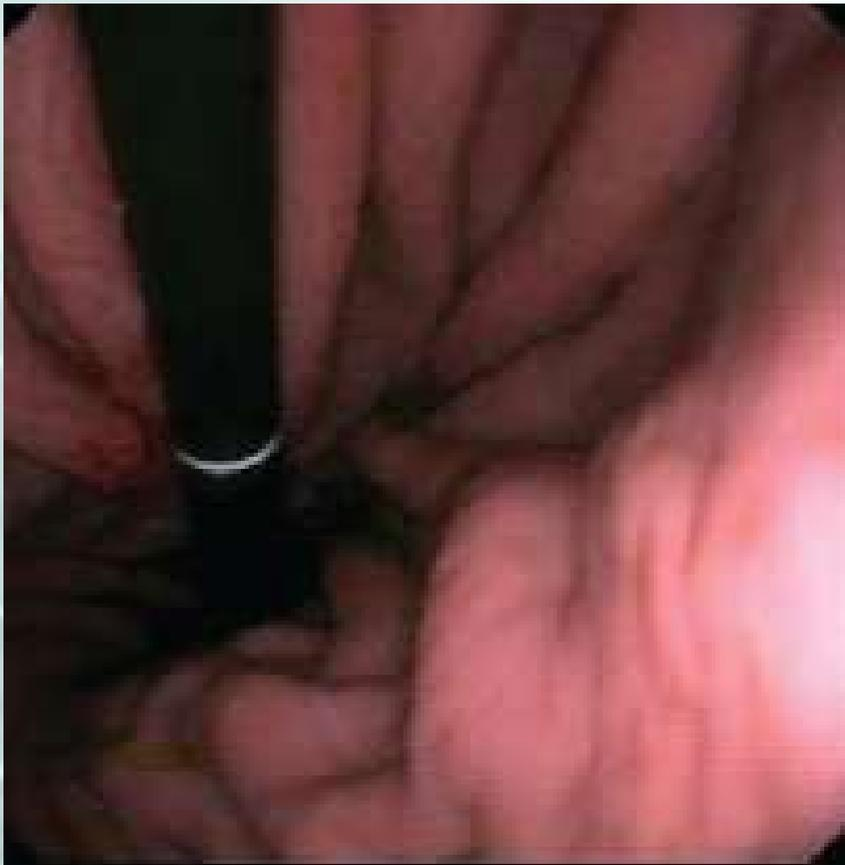

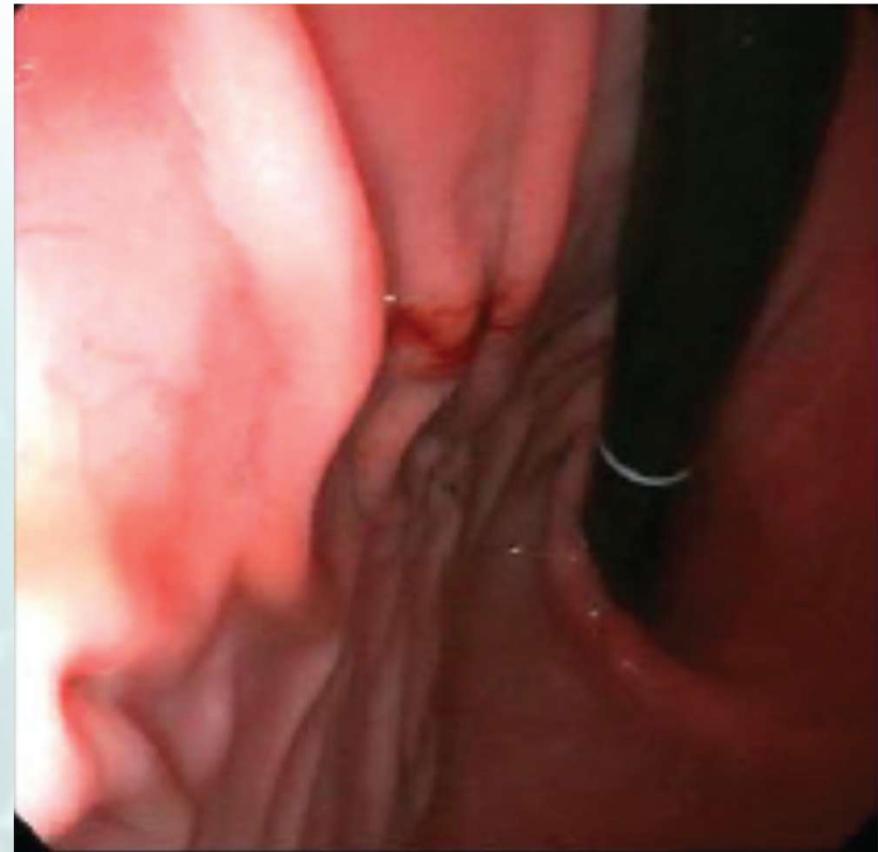

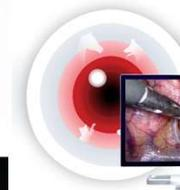

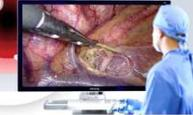

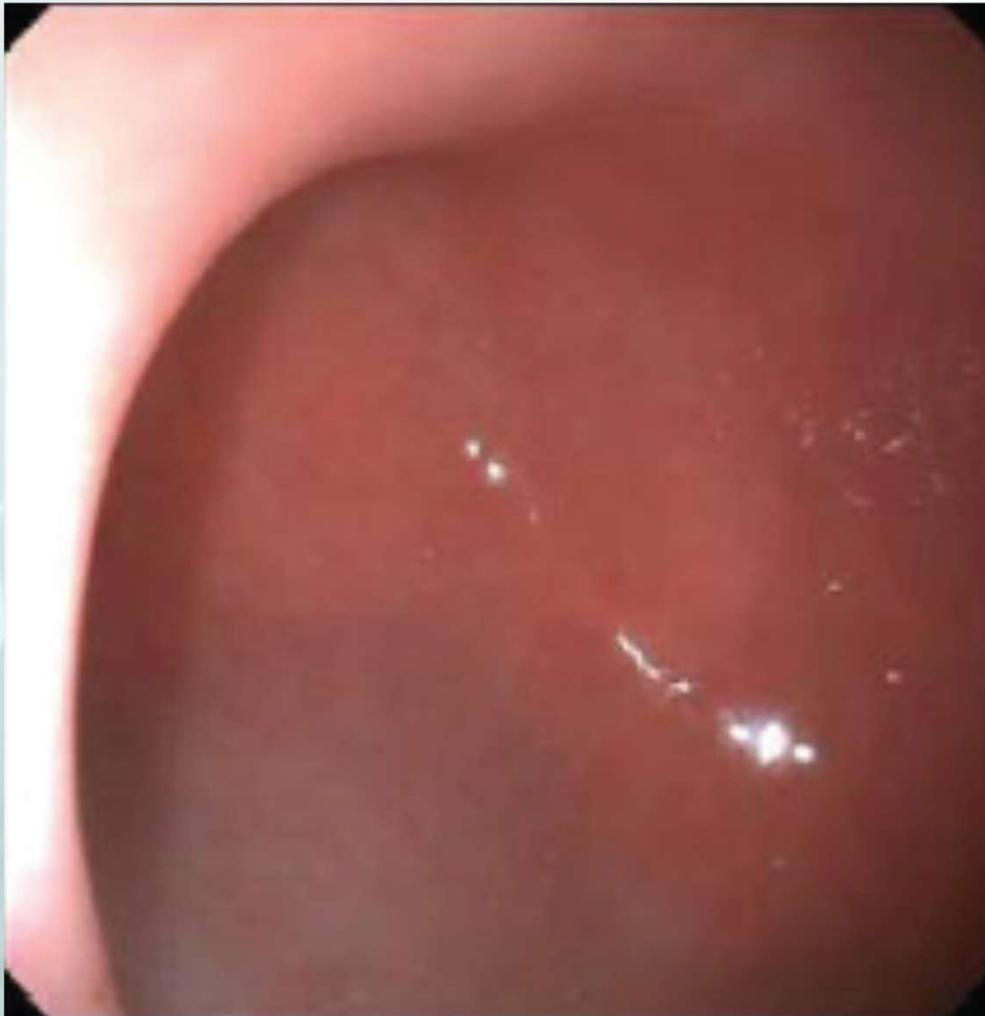

ЗАХОД КЪМ ПИЛОРА КОТКА

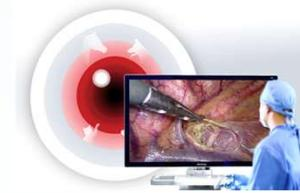

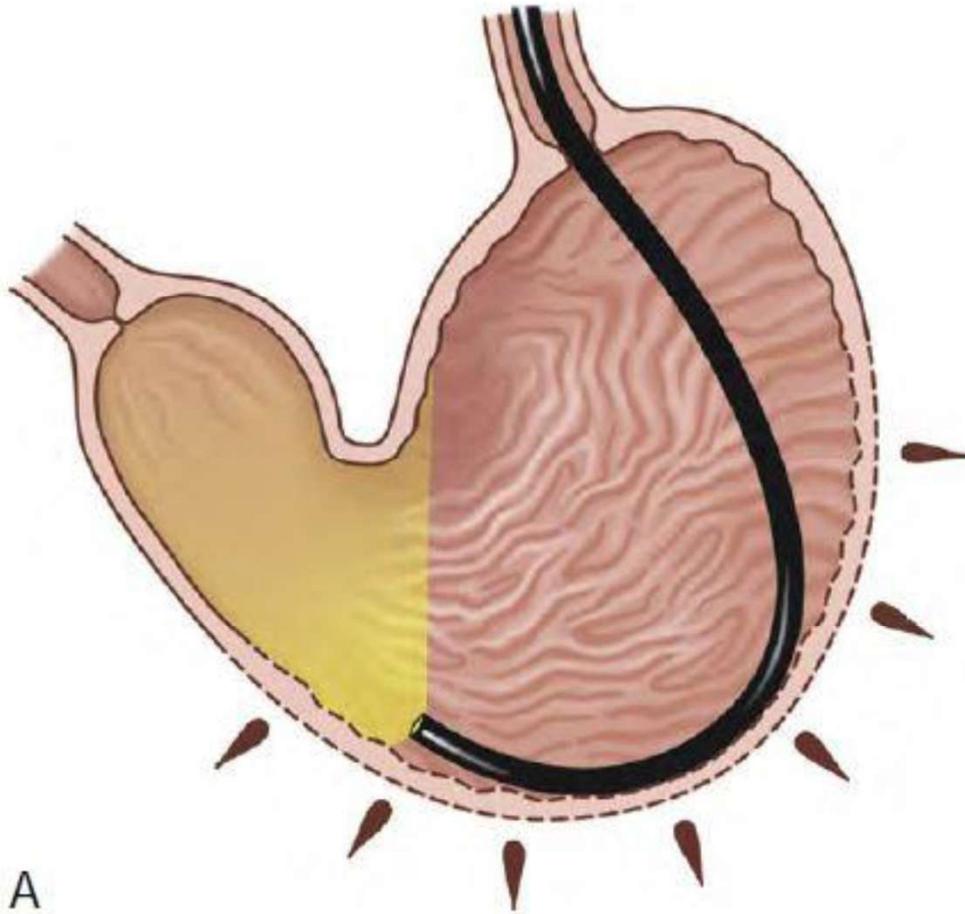

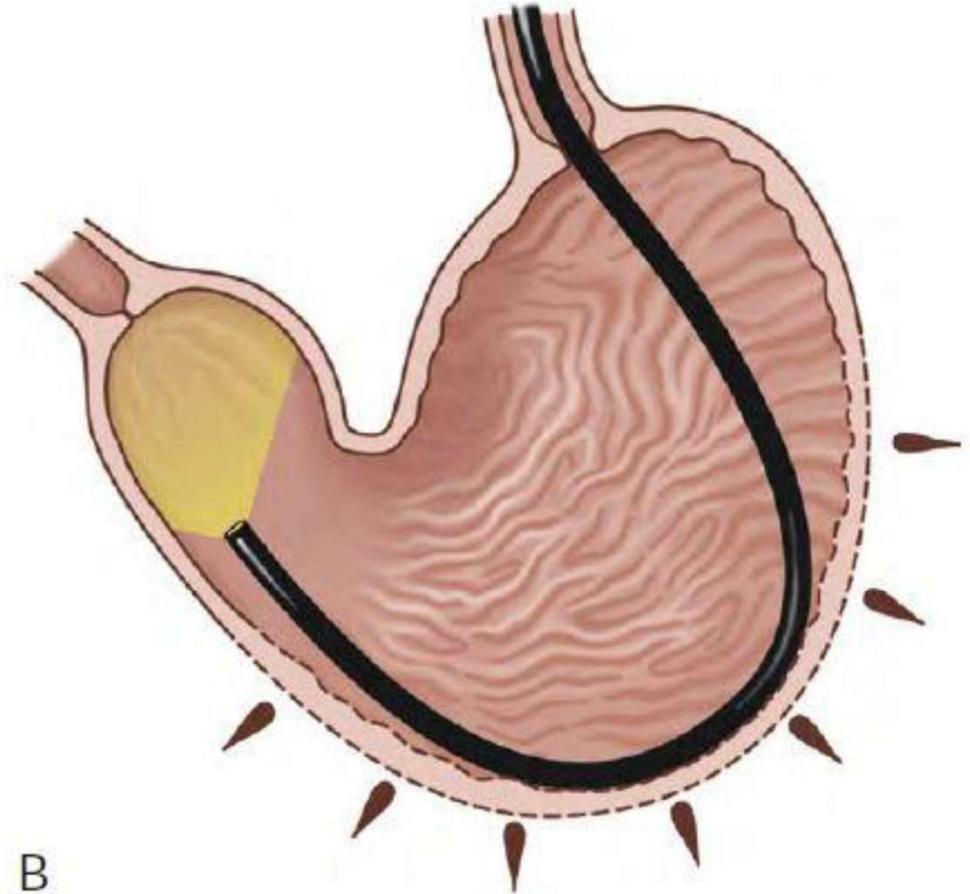

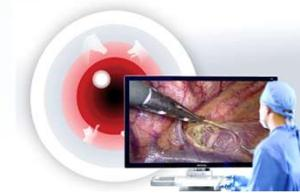

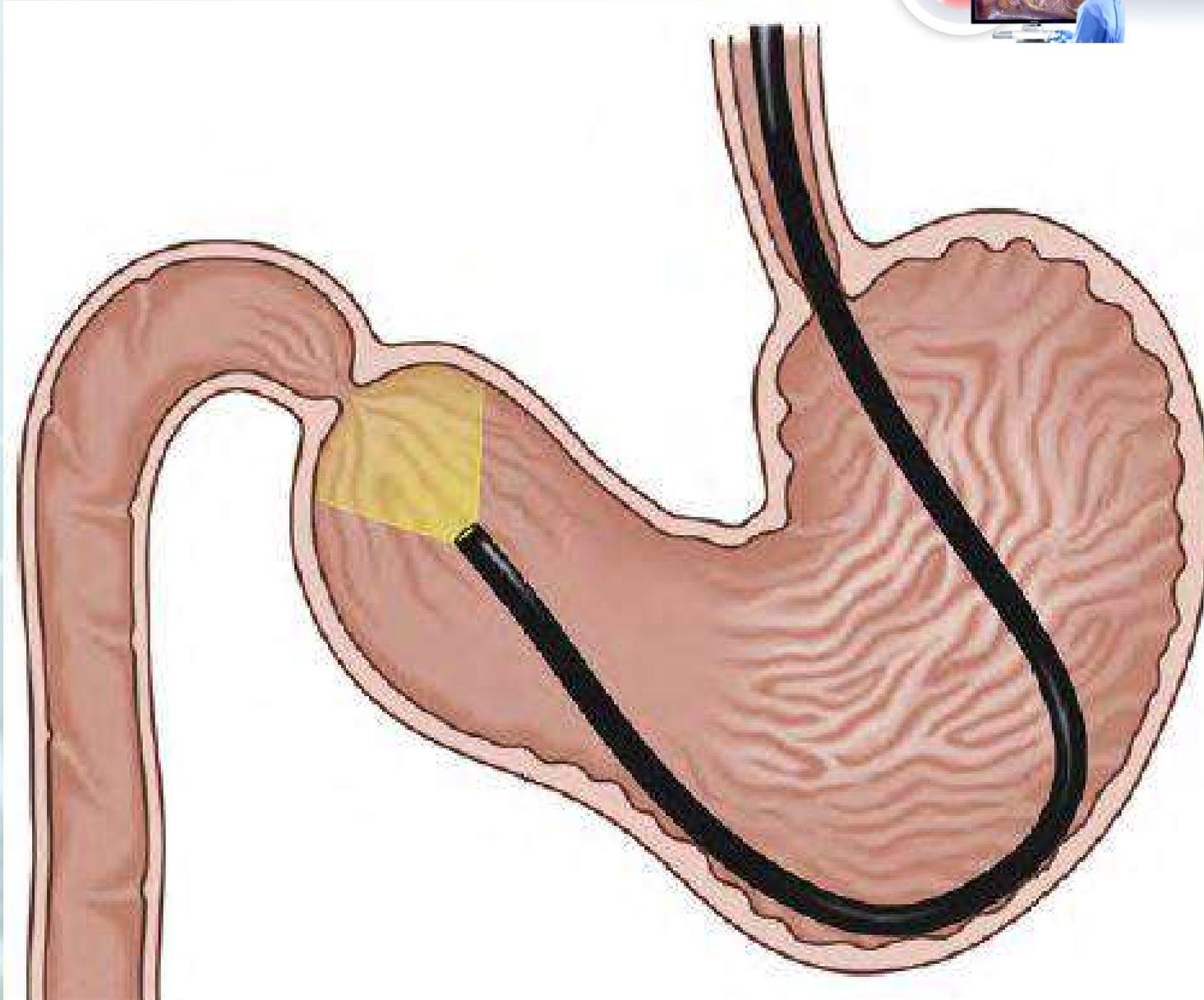

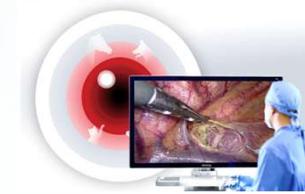

ANTRUM PYLORI





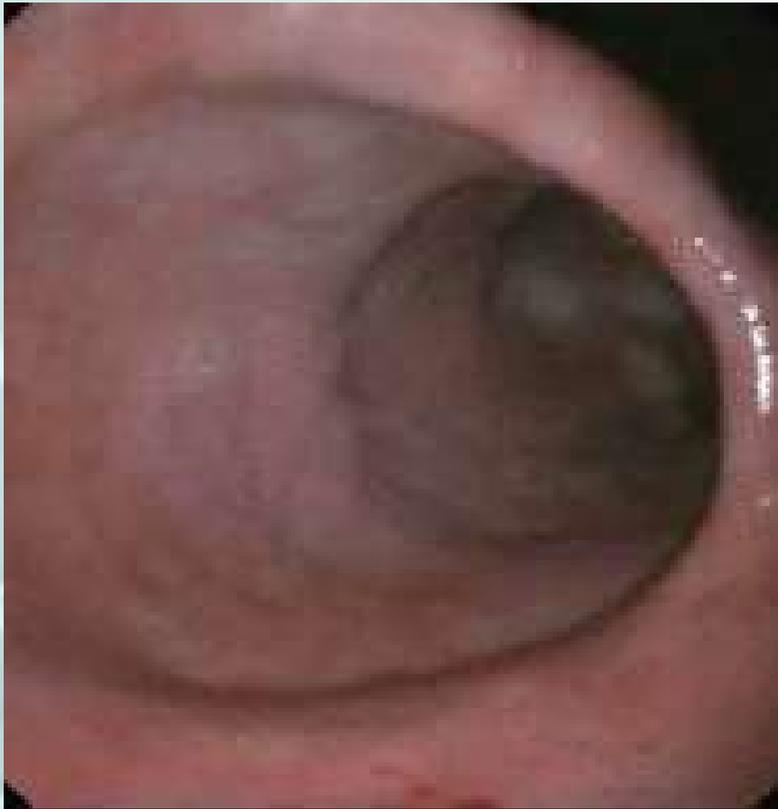

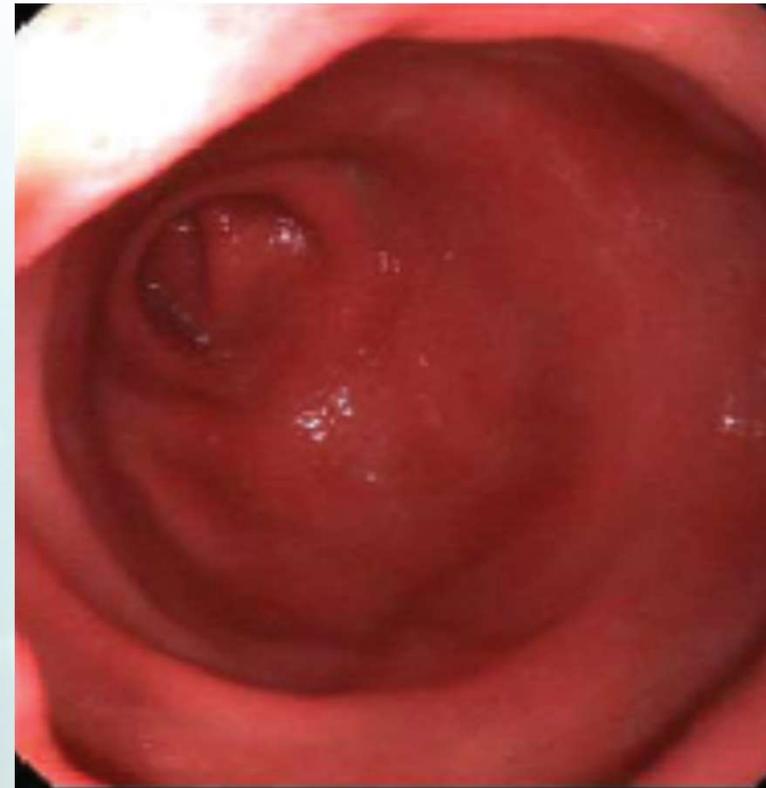

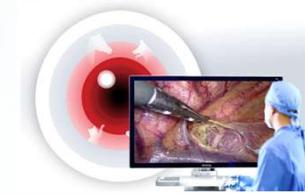

Антрални перисталтични вълни

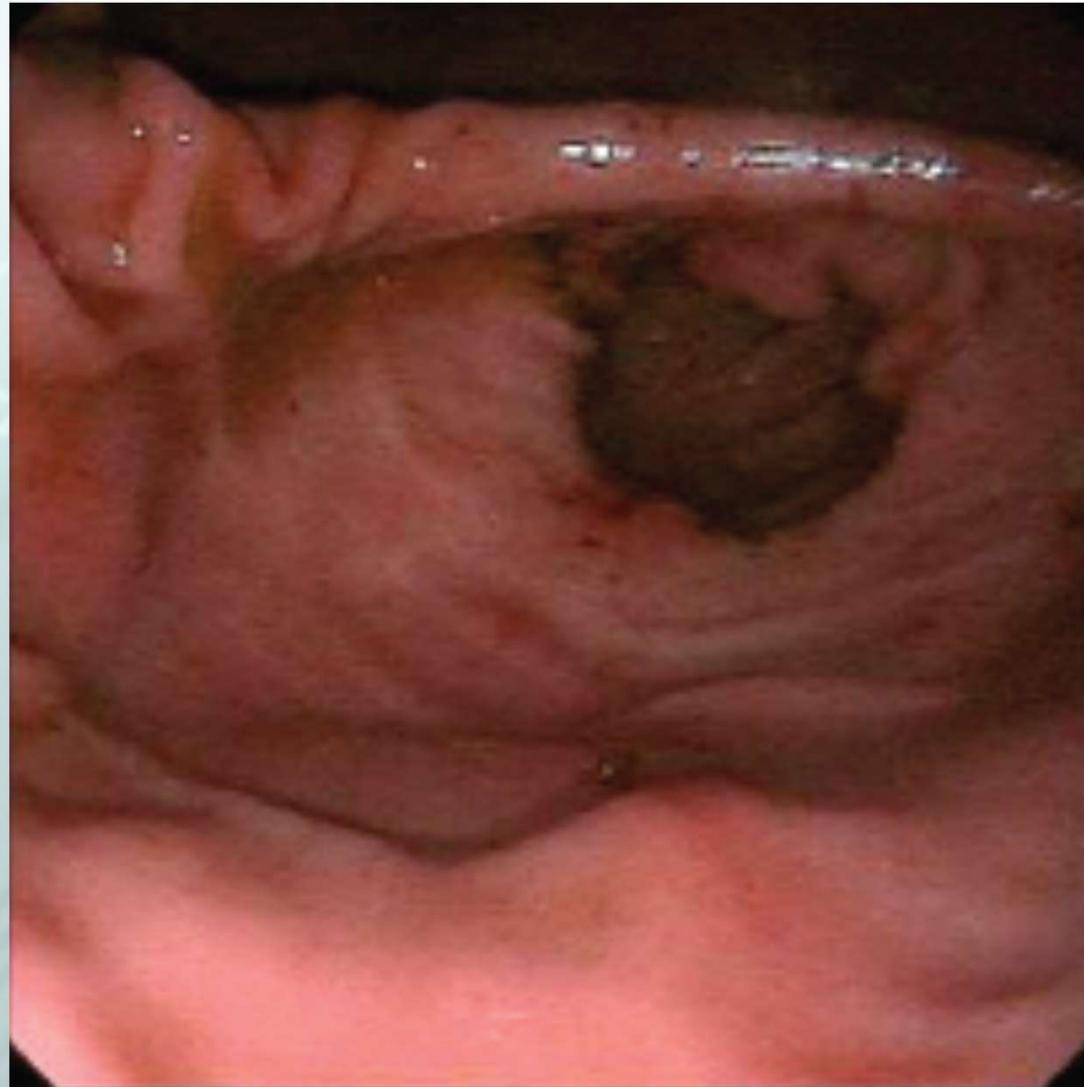

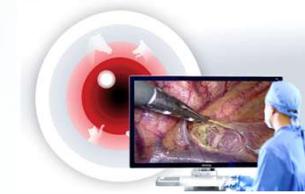

PYLOR

КУЧЕ

КОТКА



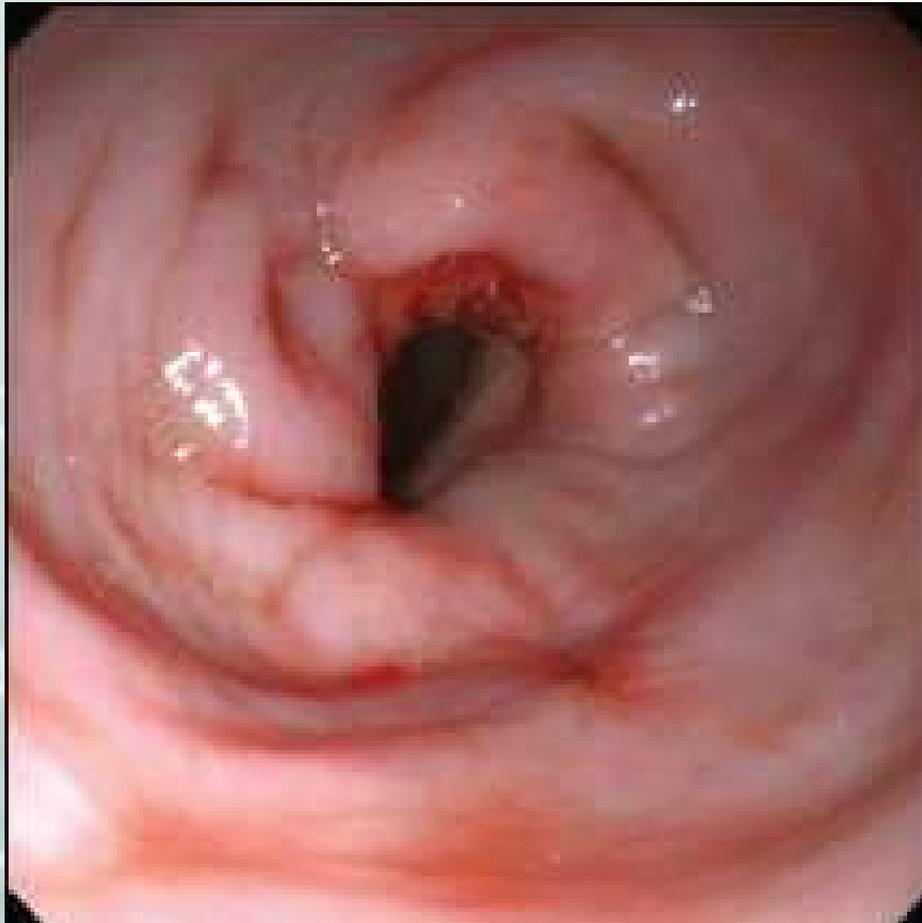

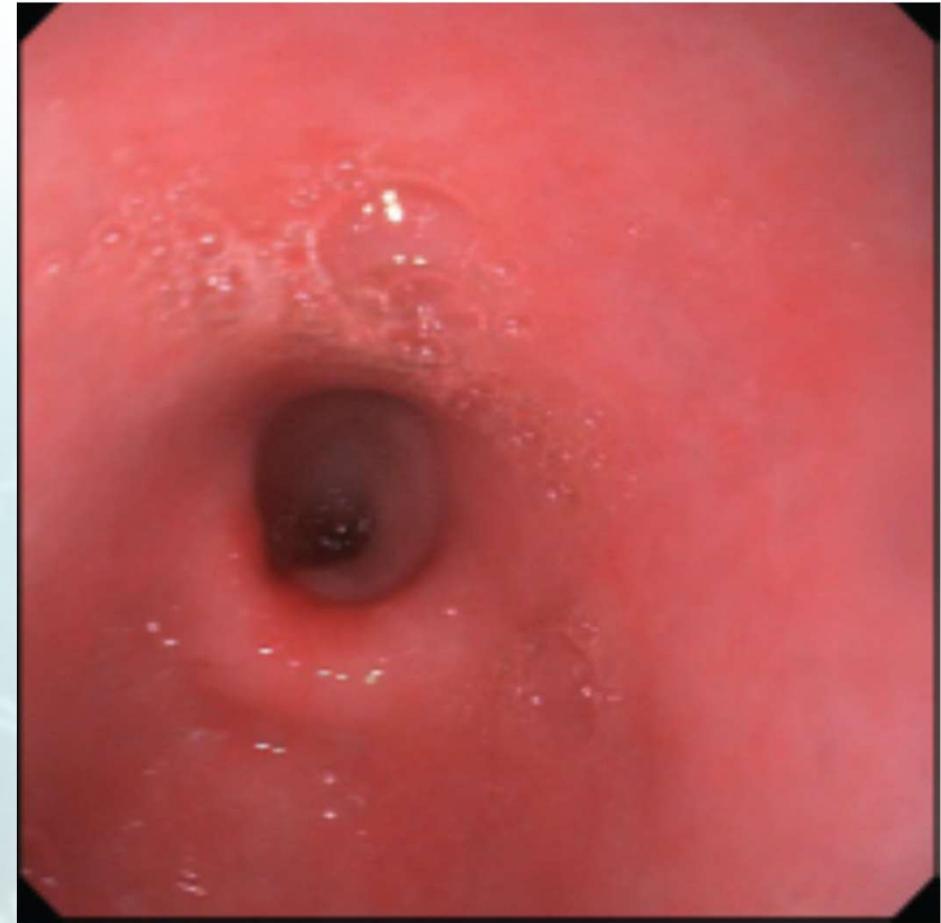

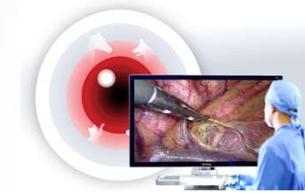

Хипертрофични лигавични гънки при пилора на куче





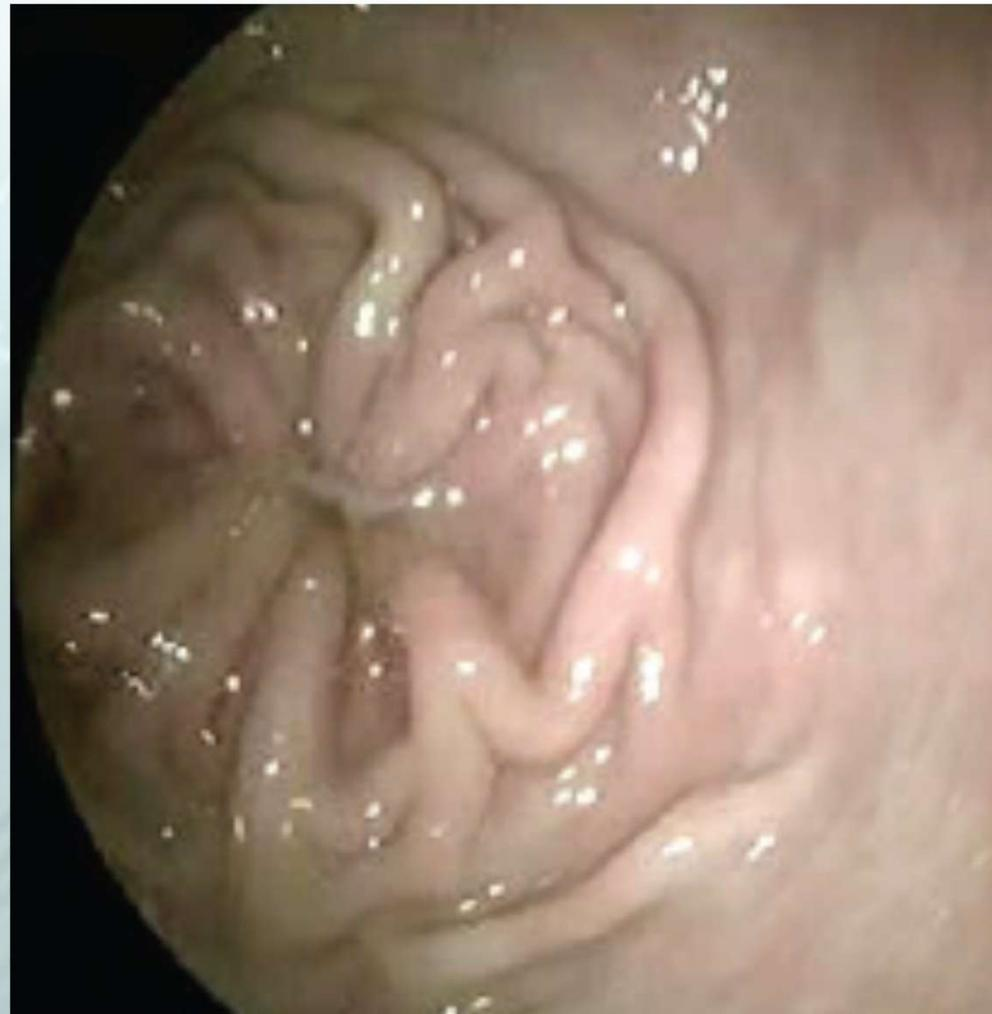

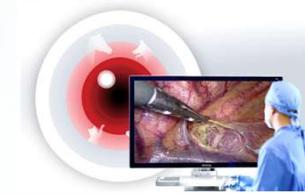

Полипи в препилорната област при куче





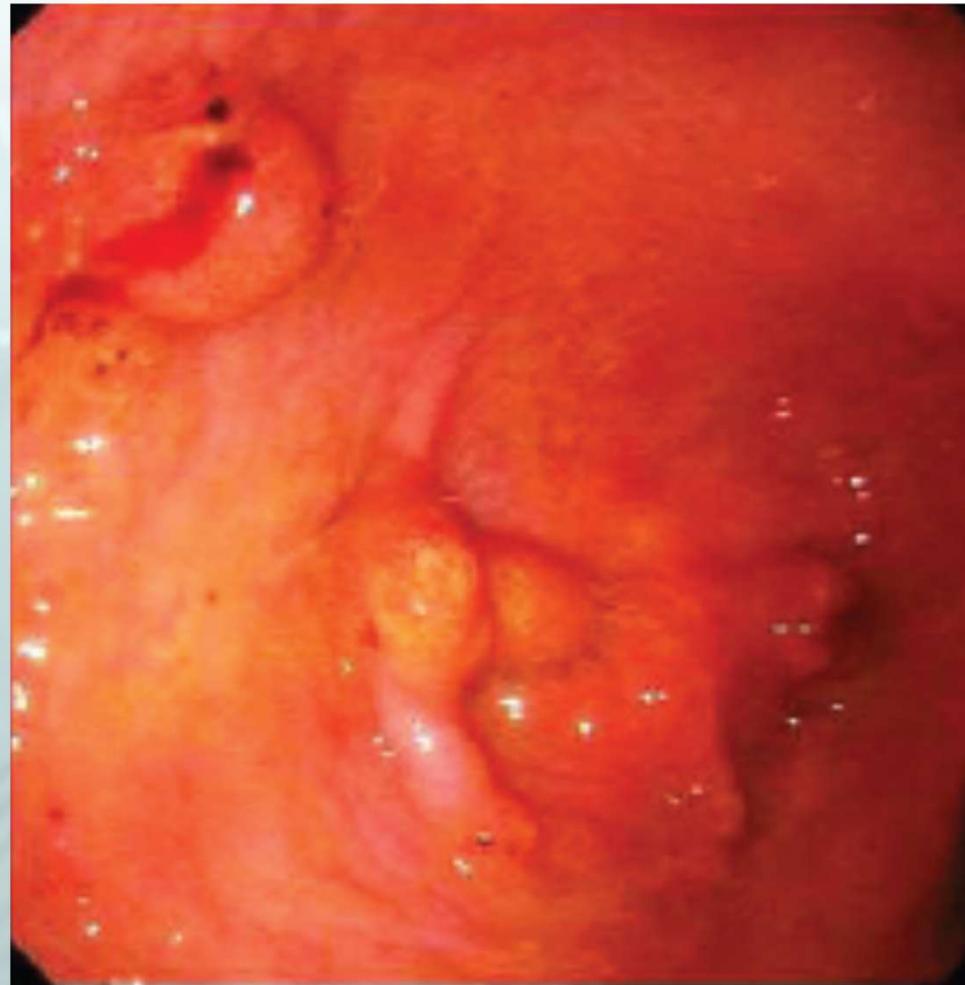

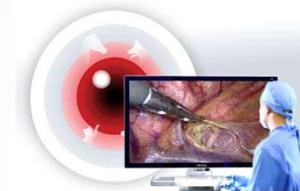

Въведение в ендоскопията

ОСНОВНО НИВО

10-11 март 2026 г.

Силно проминиращи лигавични гънки около пилора (неоплазия)





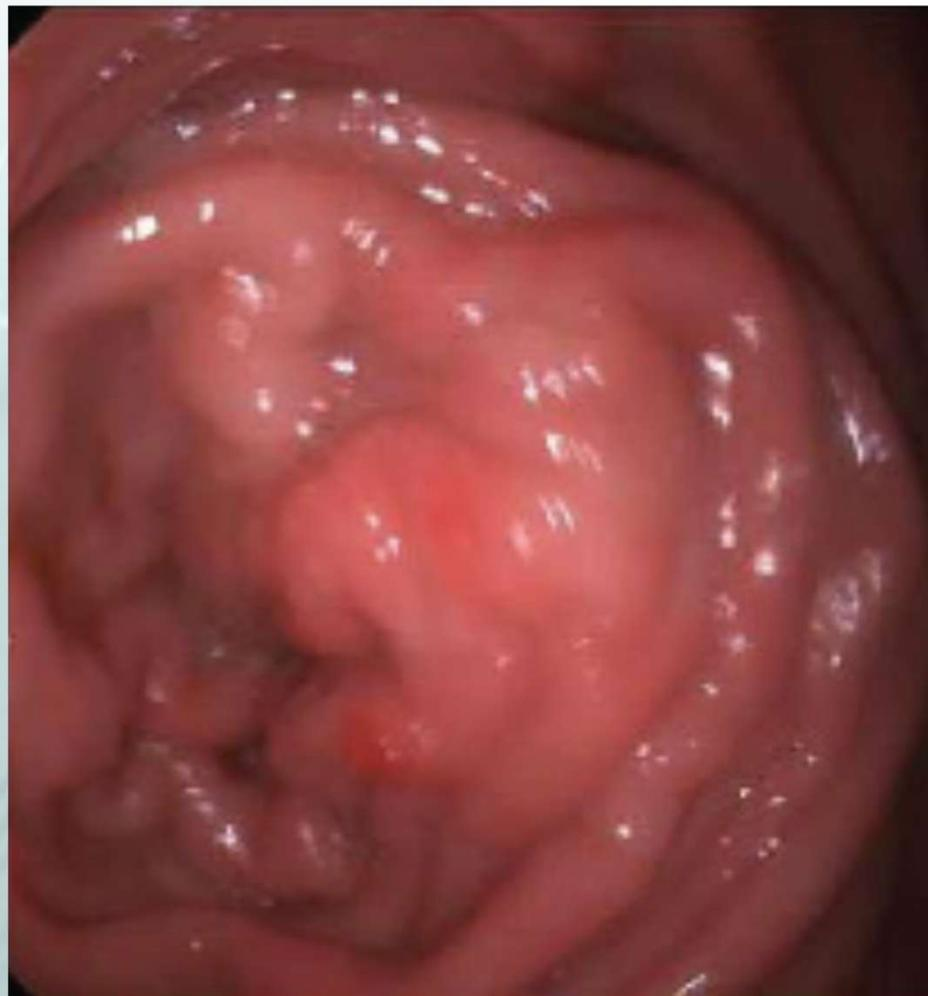

СТОМАХ

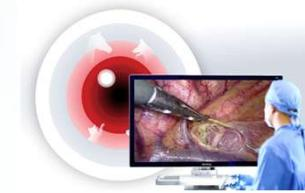

ПАТОЛОГИЧНИ НАХОДКИ:

- **Gastritis**
- **Erosio, ulcus**
- **Corpora aliena**
- **Parasites**
- **Neoplasms**
- **Retencio ventriculi**



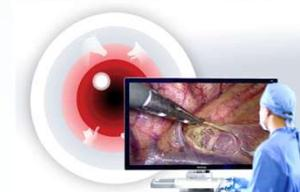

Corpora aliena



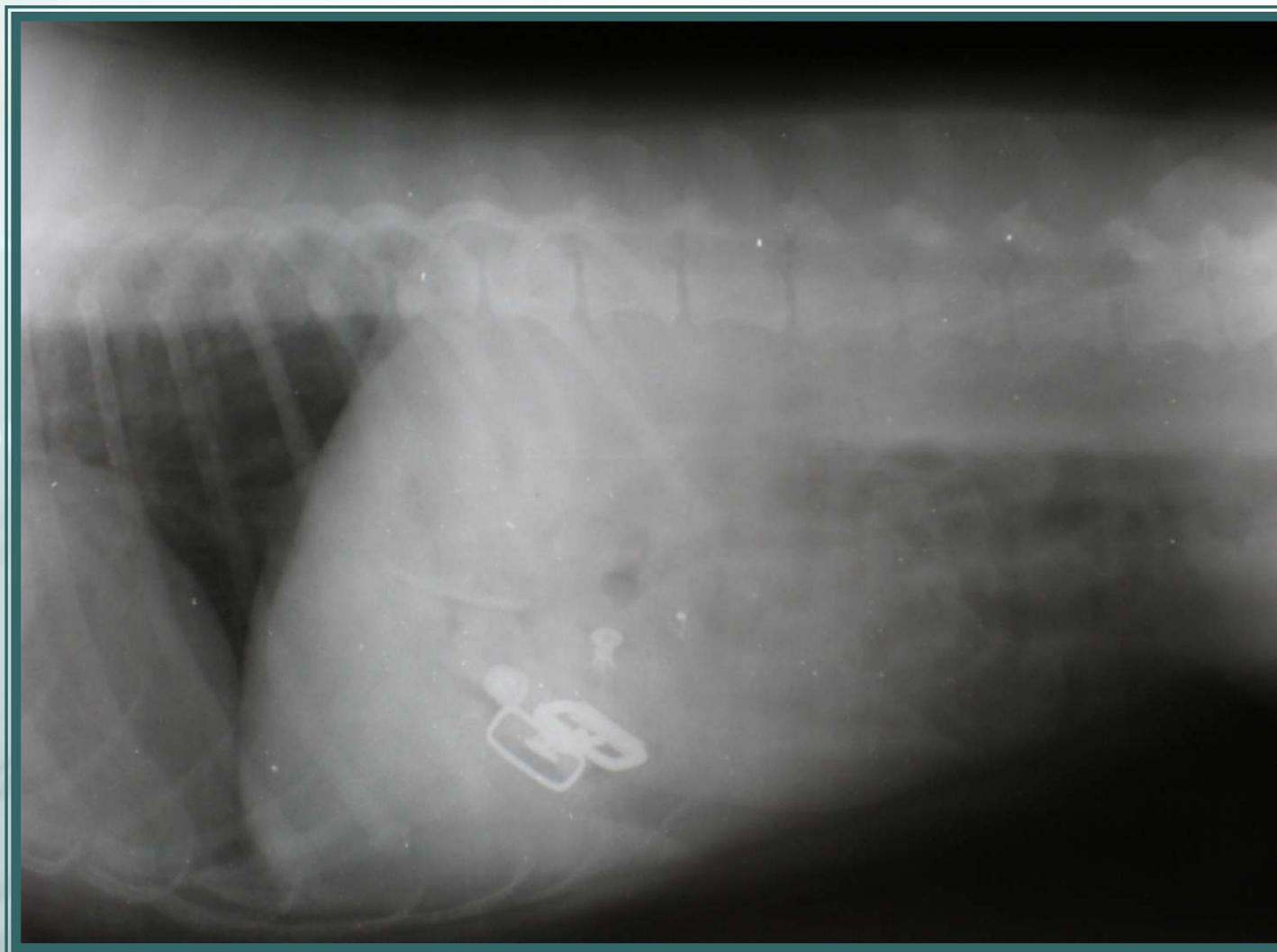

Corpora aliena





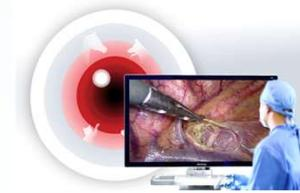

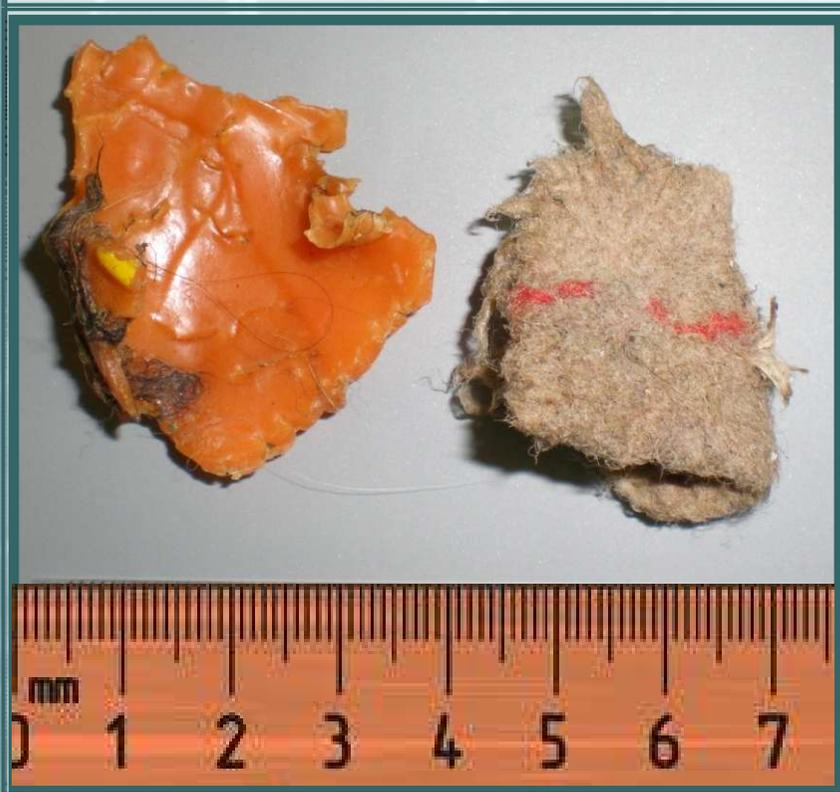

Corpora aliena



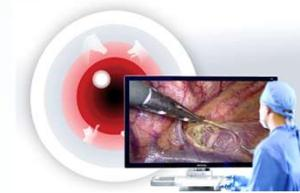

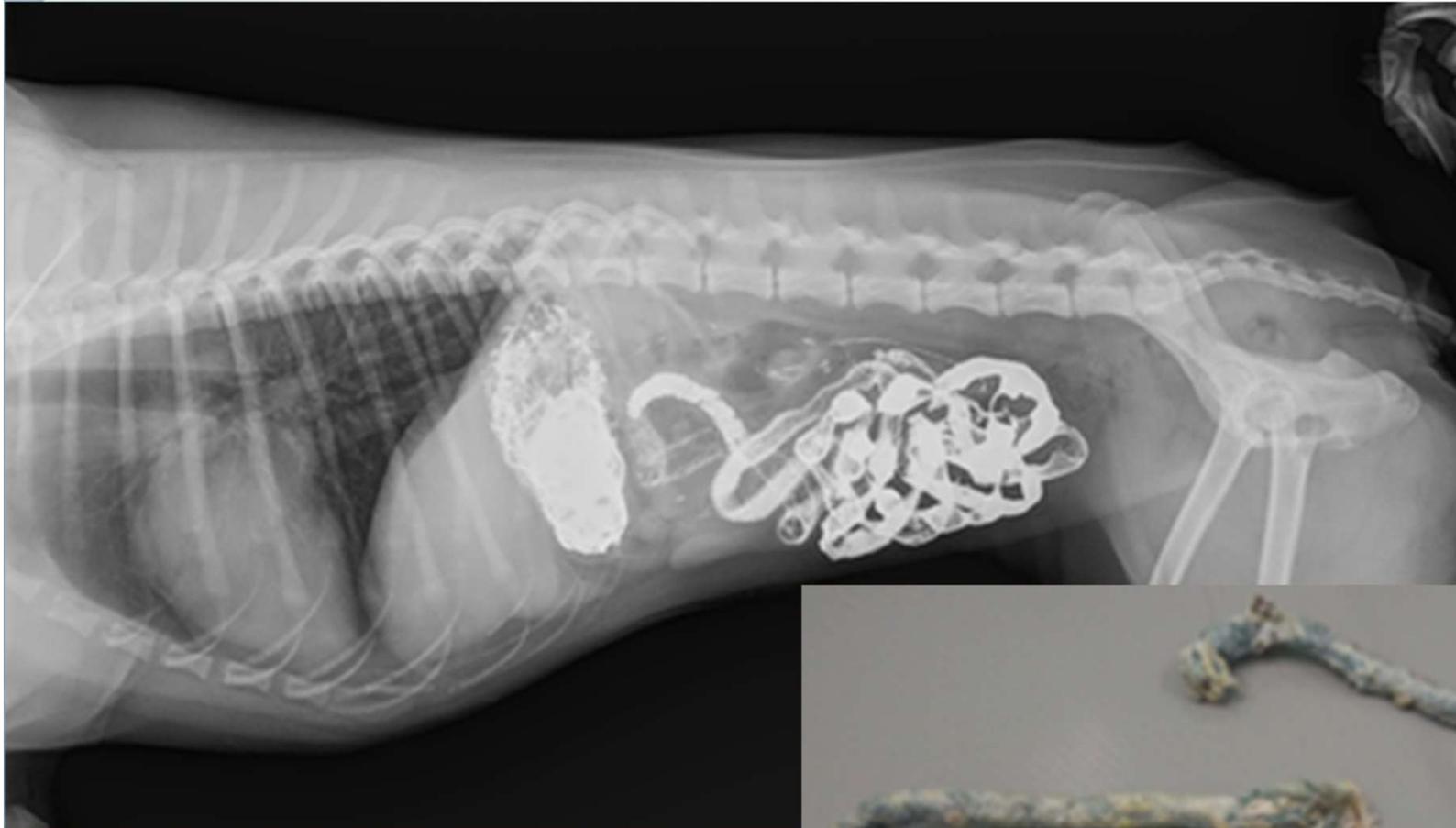

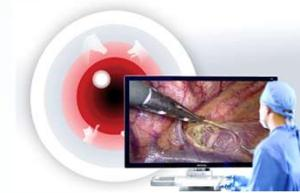

Corpora aliena





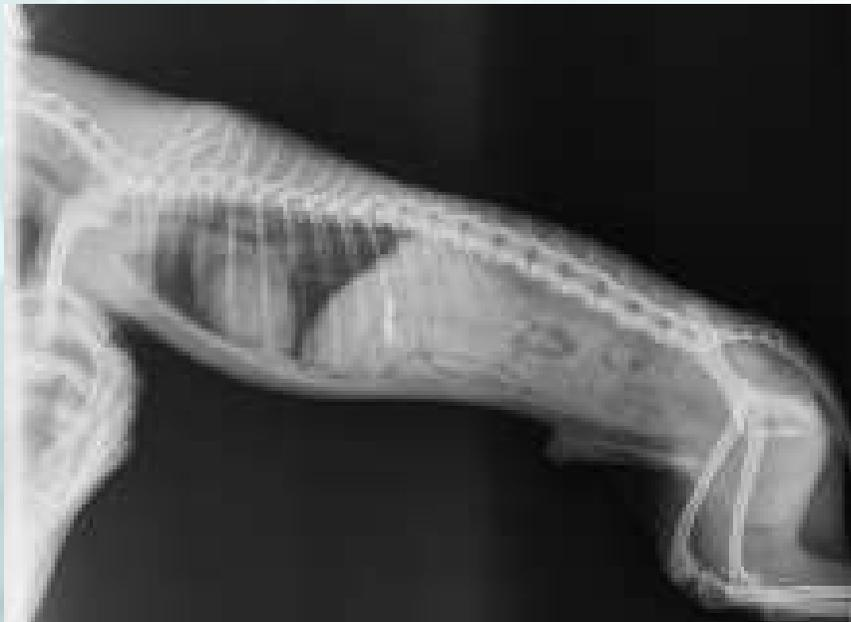

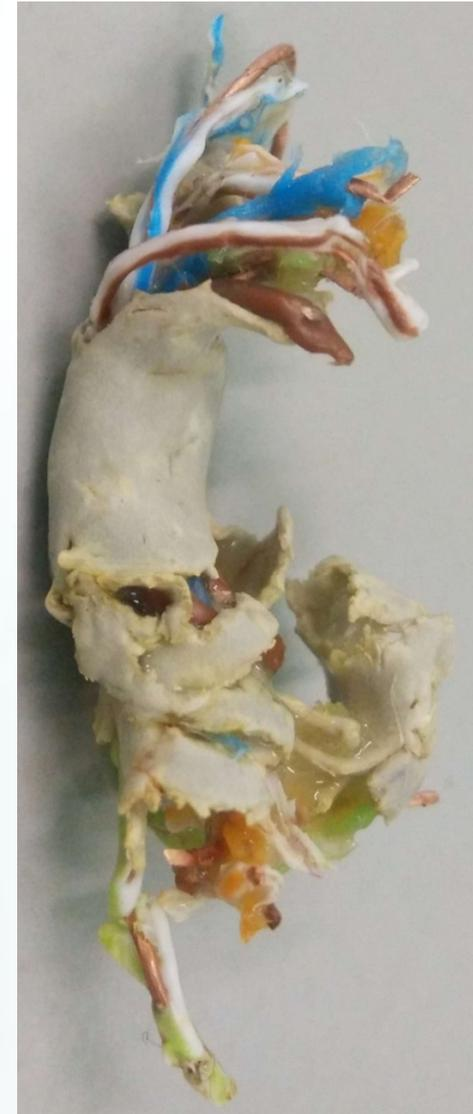

Corpora aliena

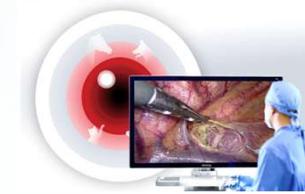

infinita
academy

Въведение в ендоскопията

ОСНОВНО НИВО

10-11 март 2026 г.





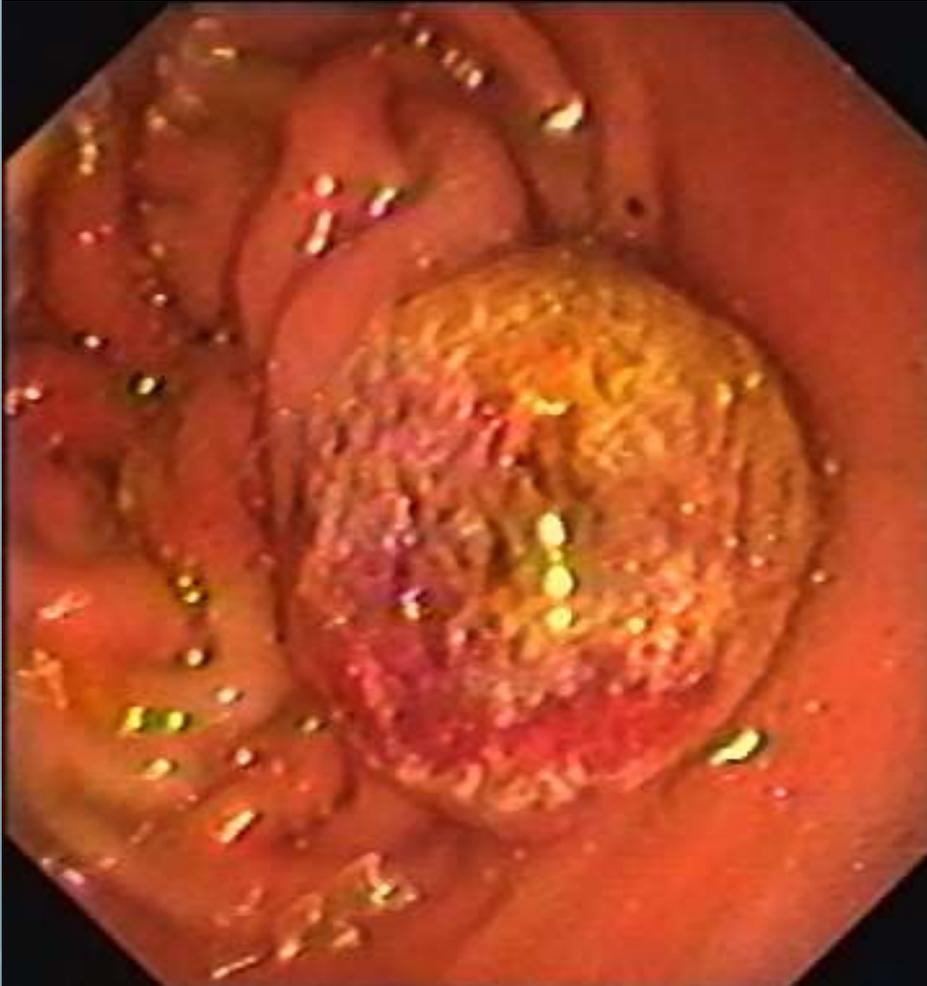

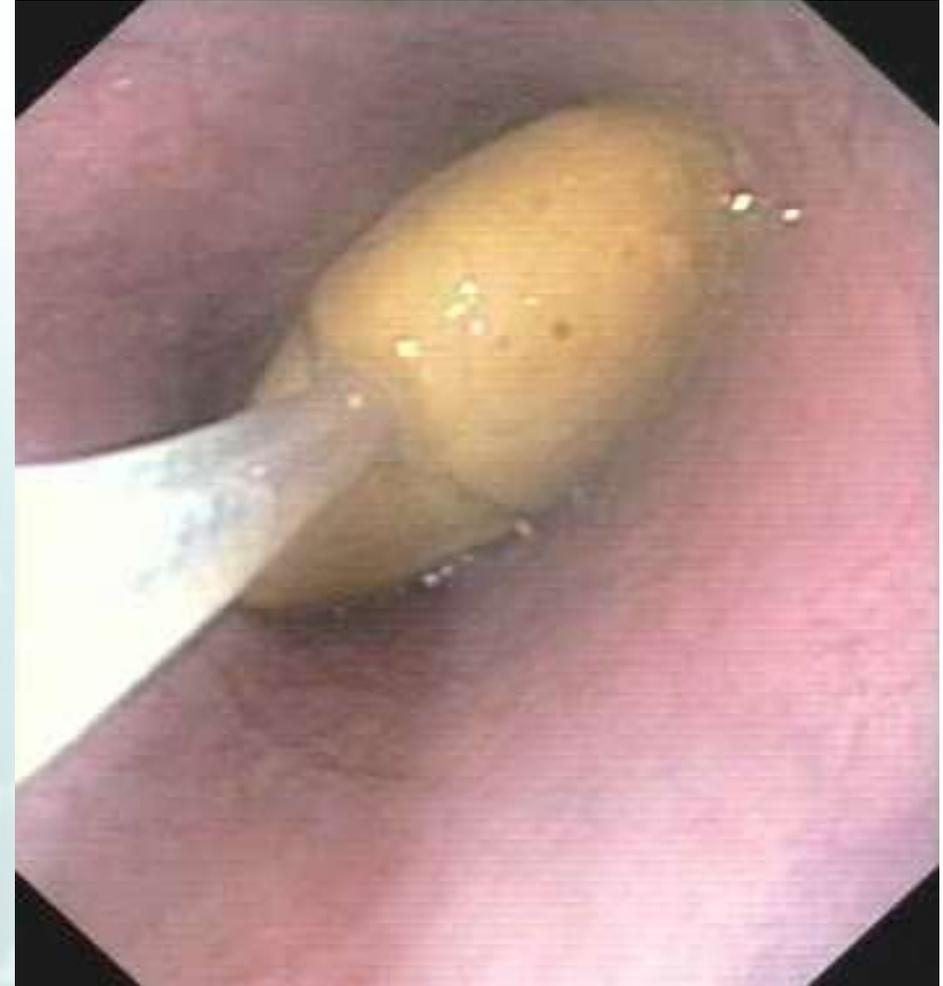

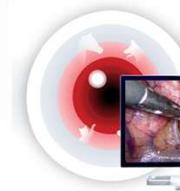

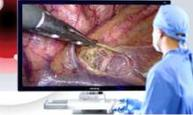

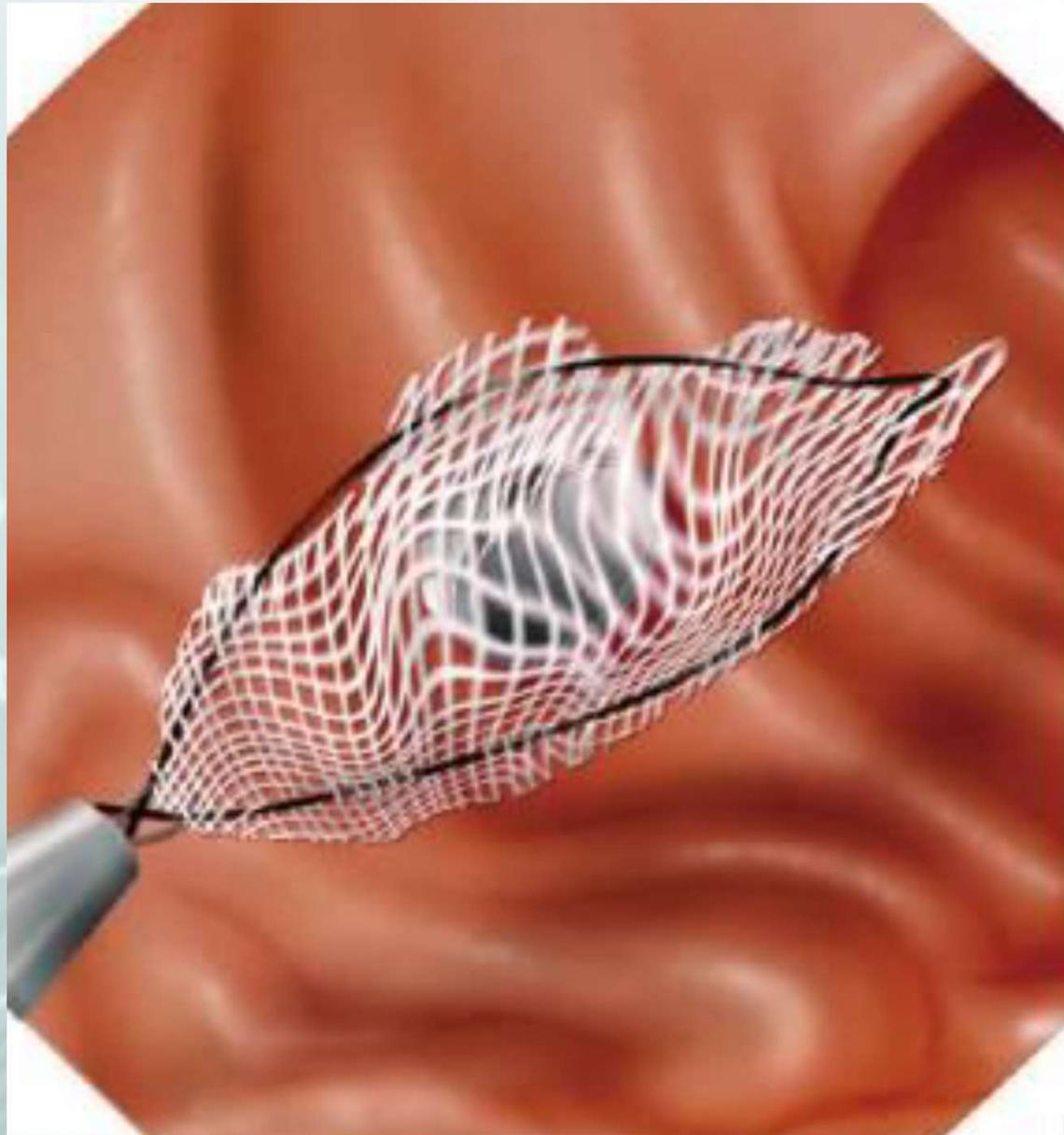

Corpora aliena



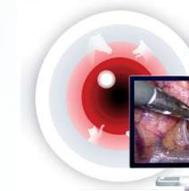

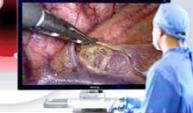

infinita
academy

Въведение в ендоскопията
ОСНОВНО НИВО
10-11 март 2026 г.





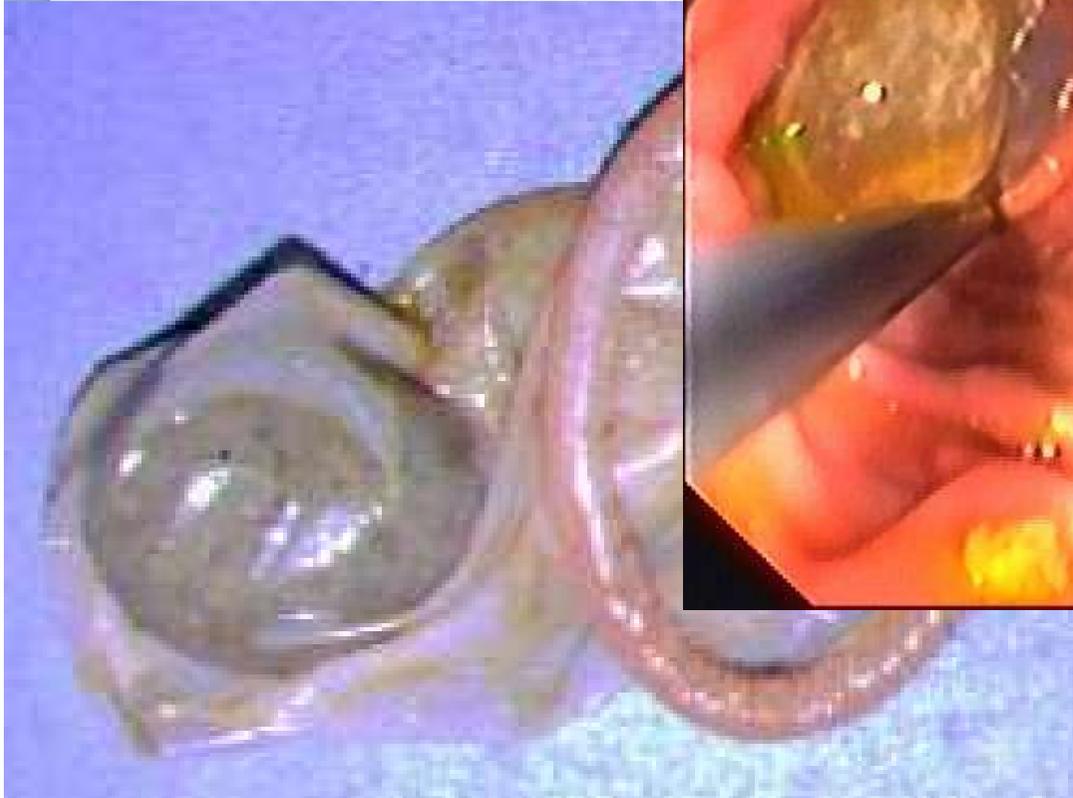

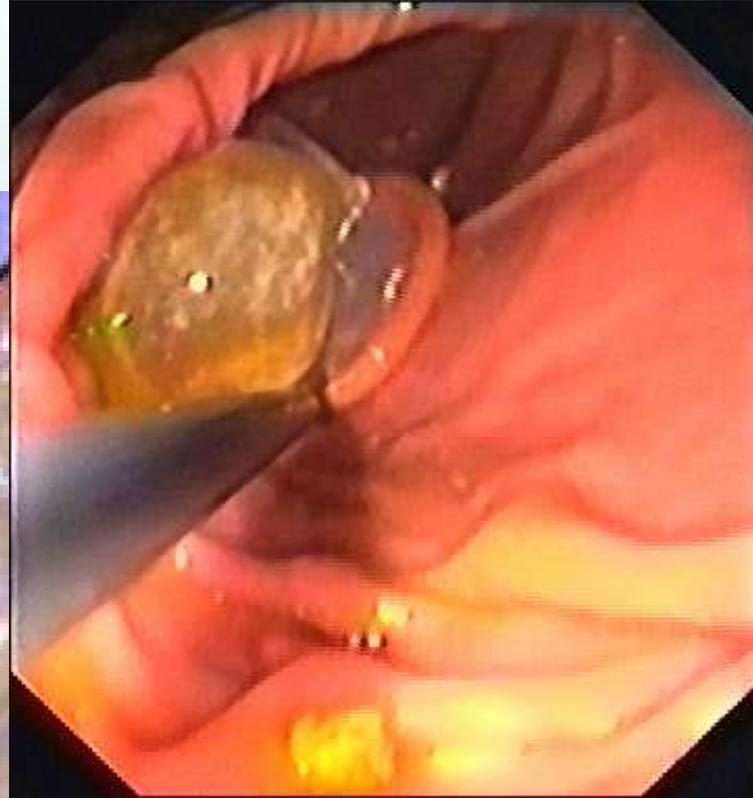

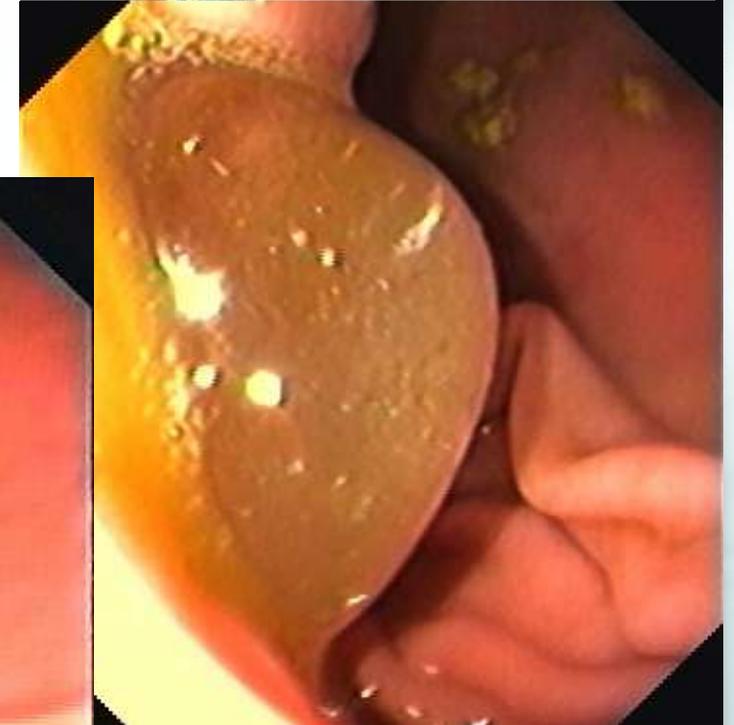

Corpora aliena

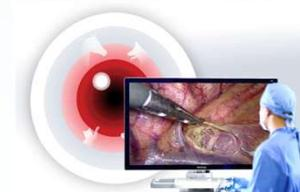

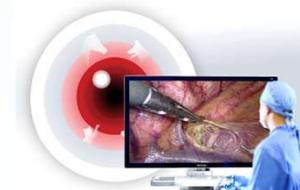

Въведение в ендоскопията

ОСНОВНО НИВО

10-11 март 2026 г.



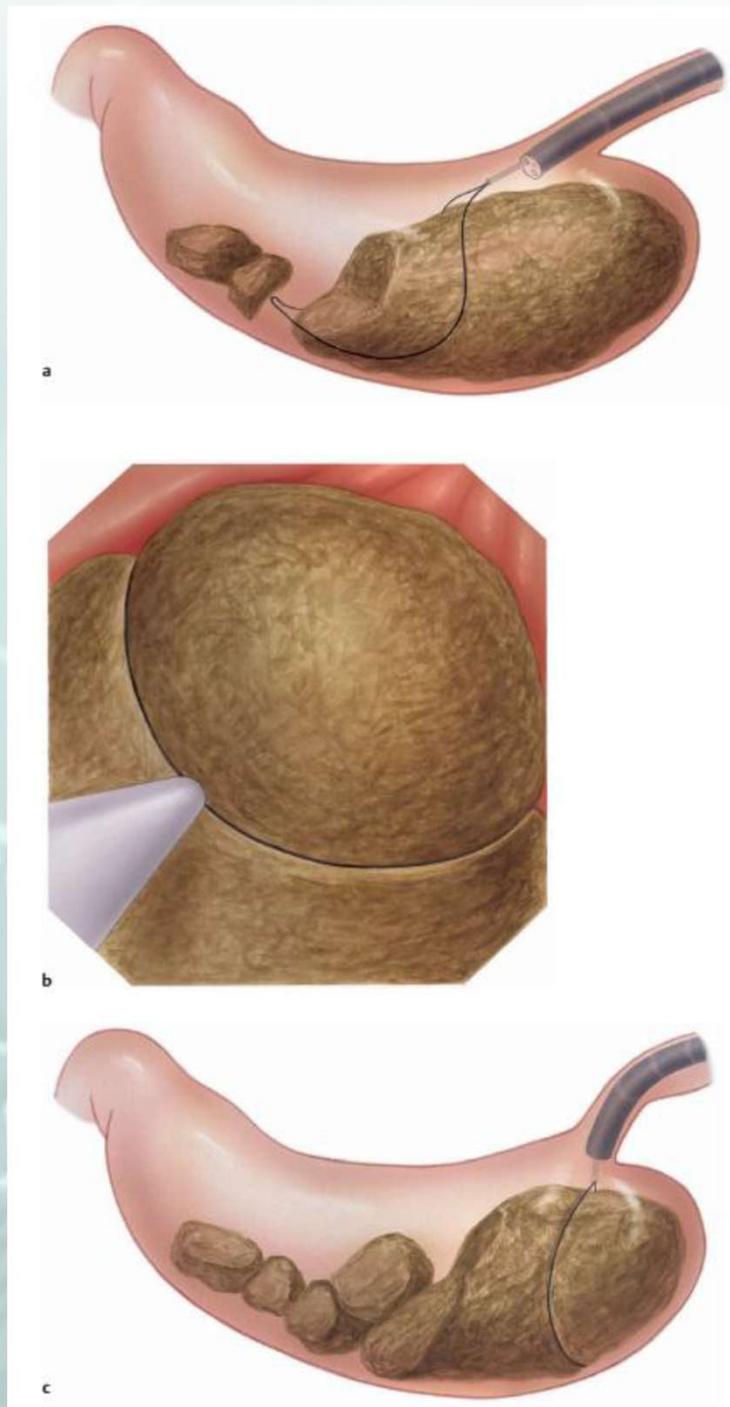

фитобезоар



Corpora aliena





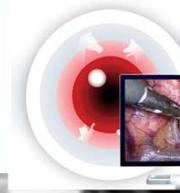

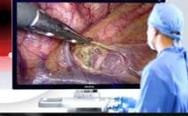

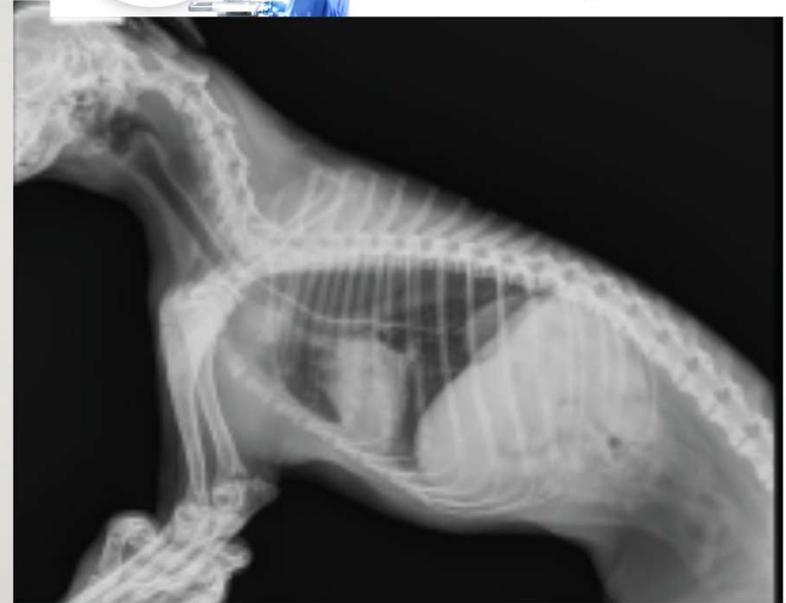

Corpora aliena



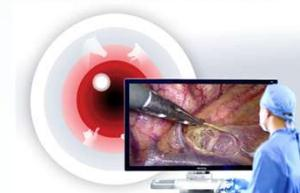

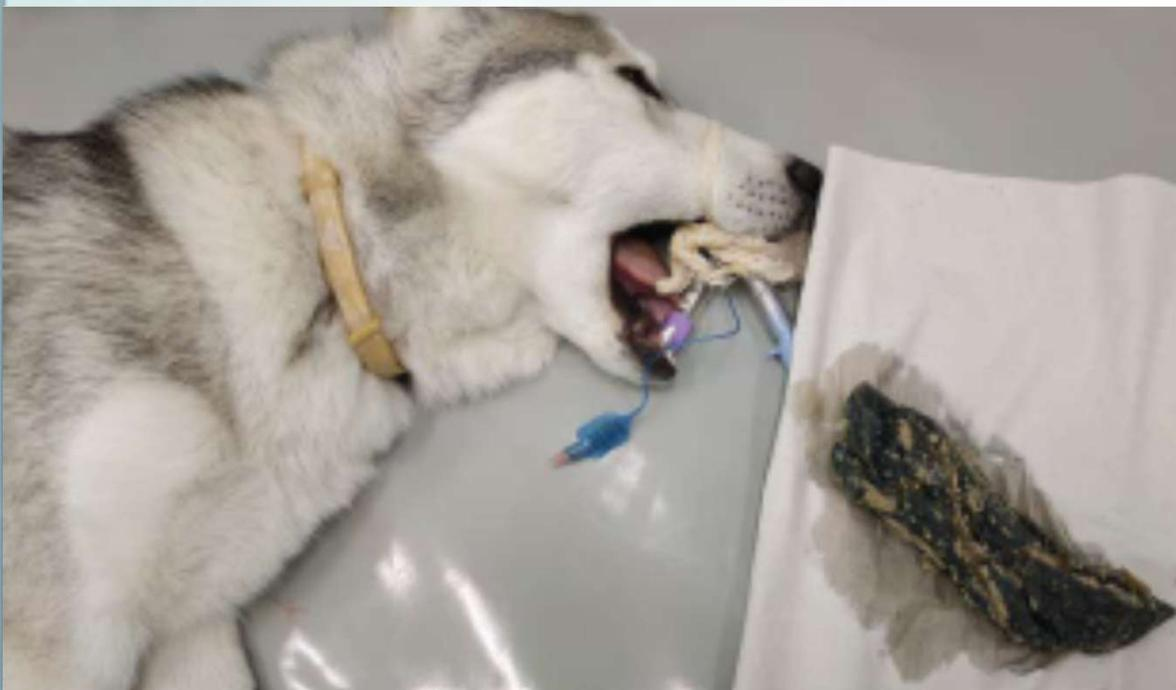

Corpora aliena





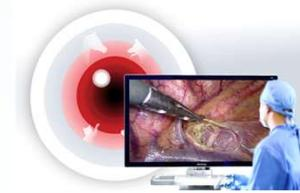

Corpora aliena







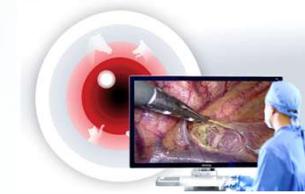

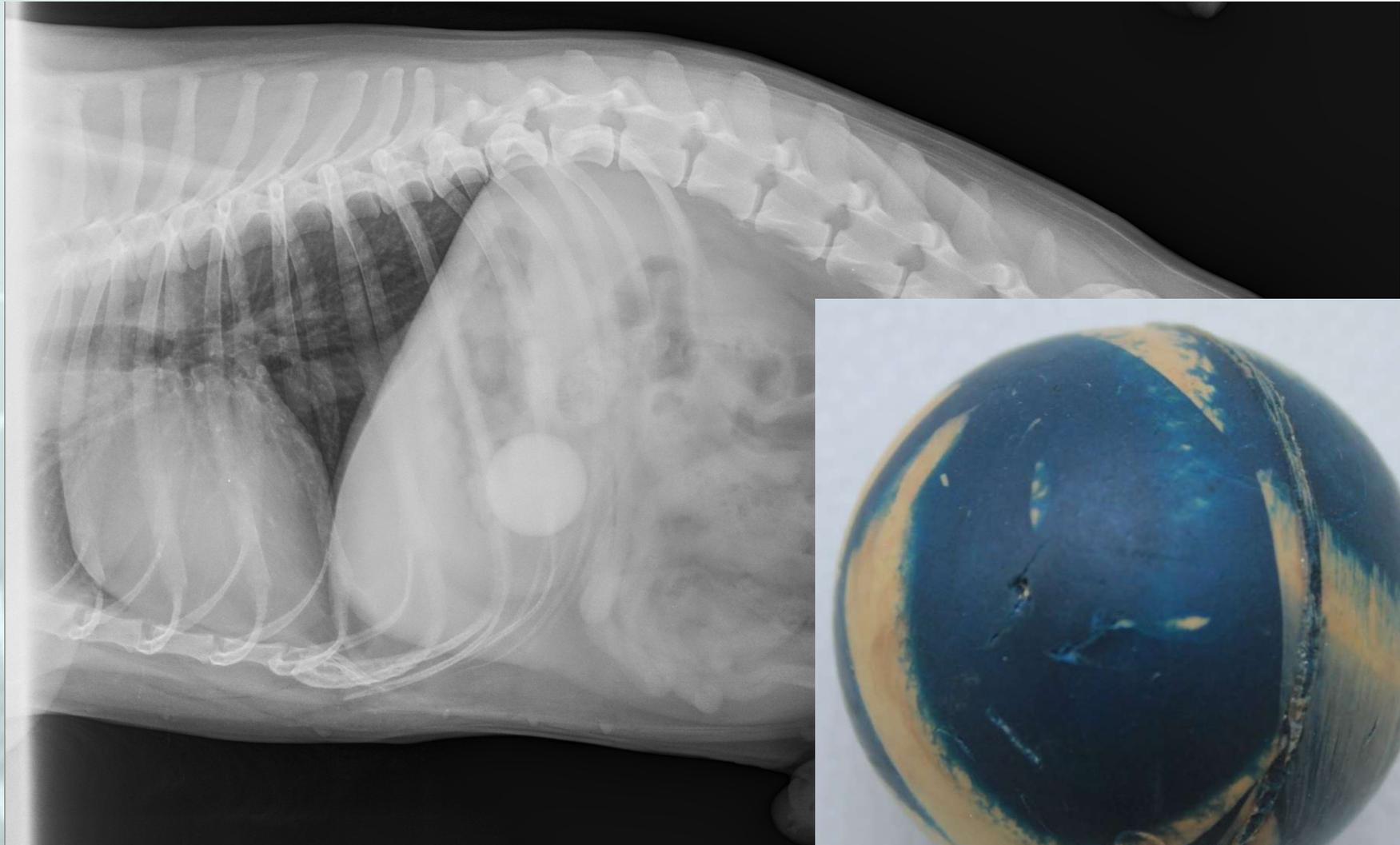

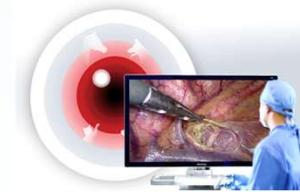

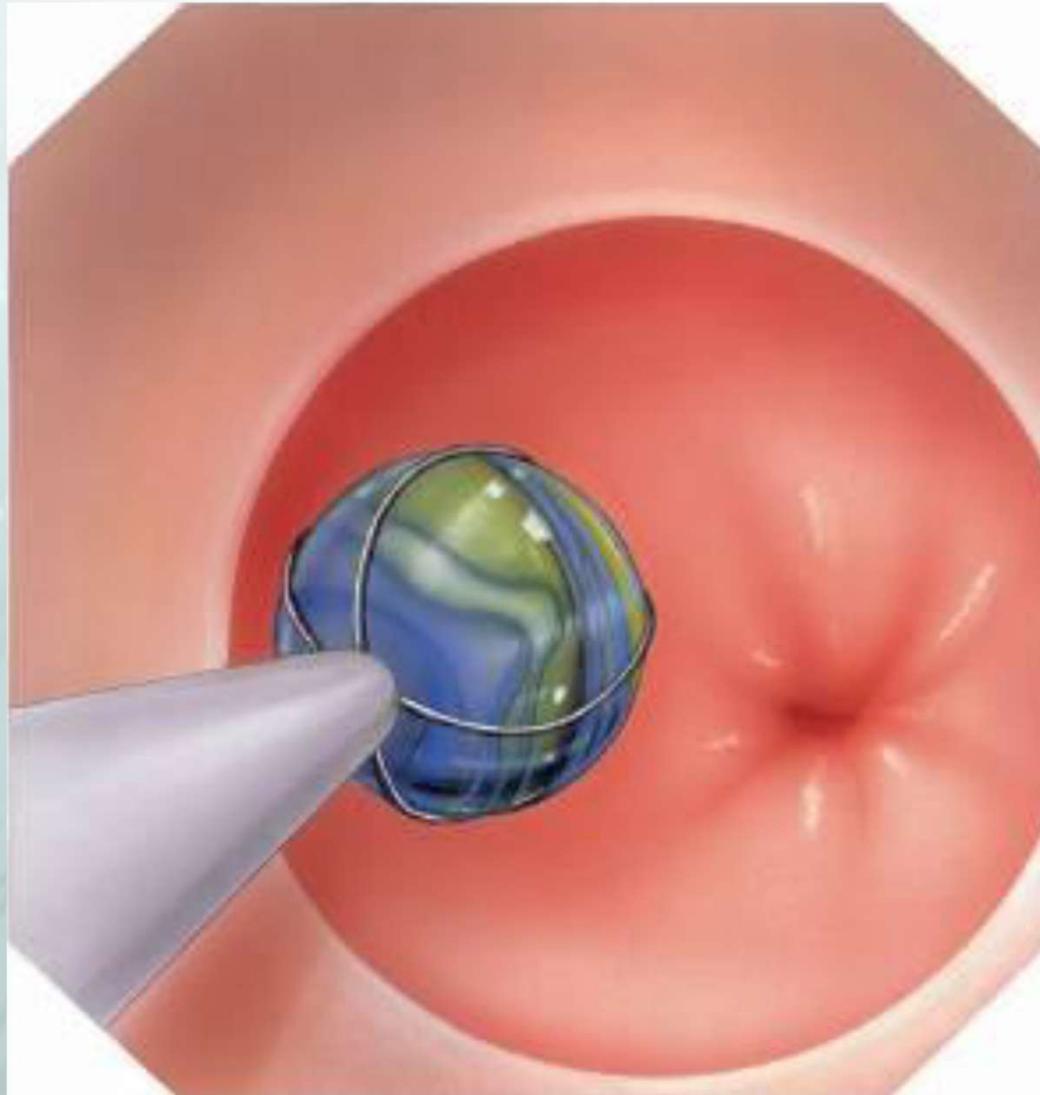

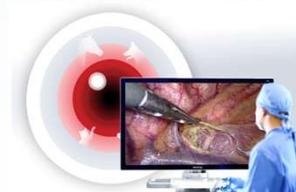

Corpora aliena



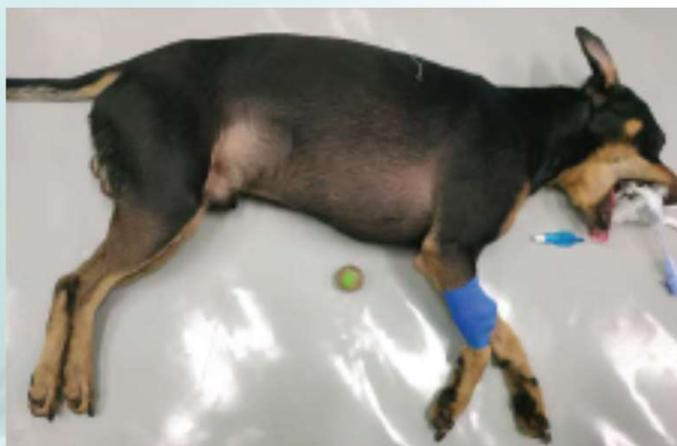

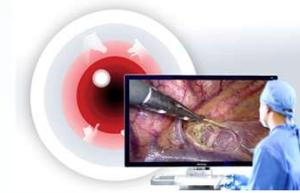

Corpora aliena





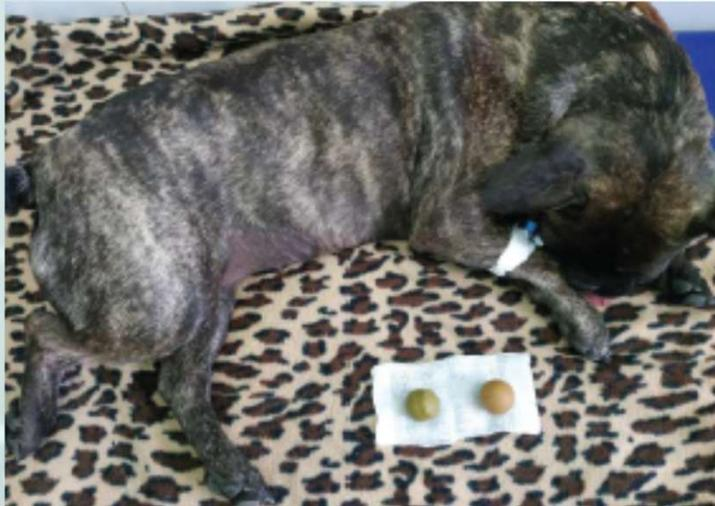

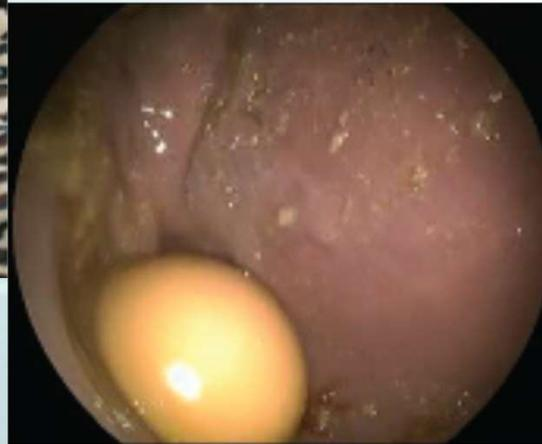

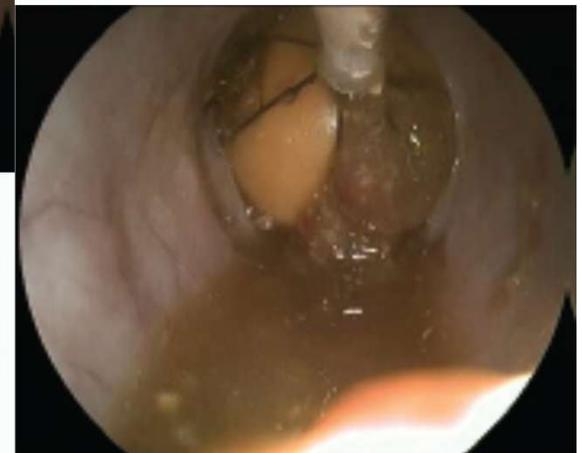

Corpora aliena





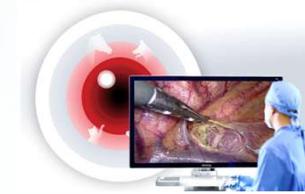

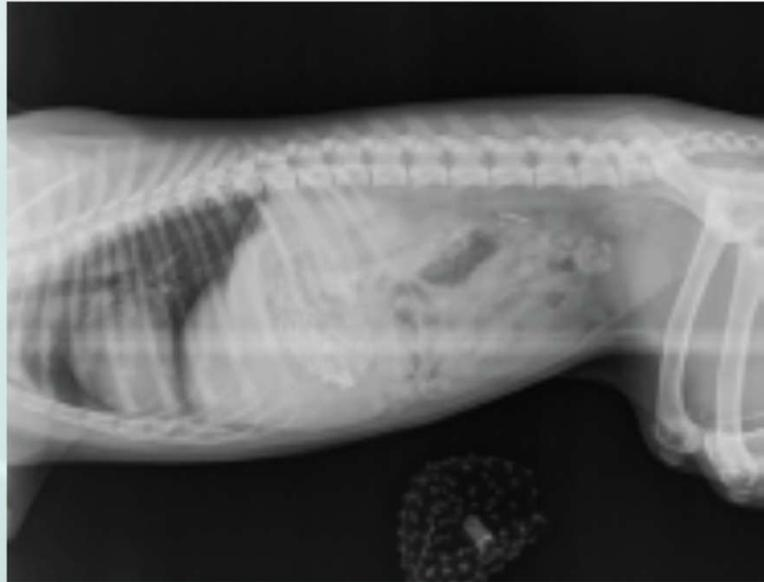

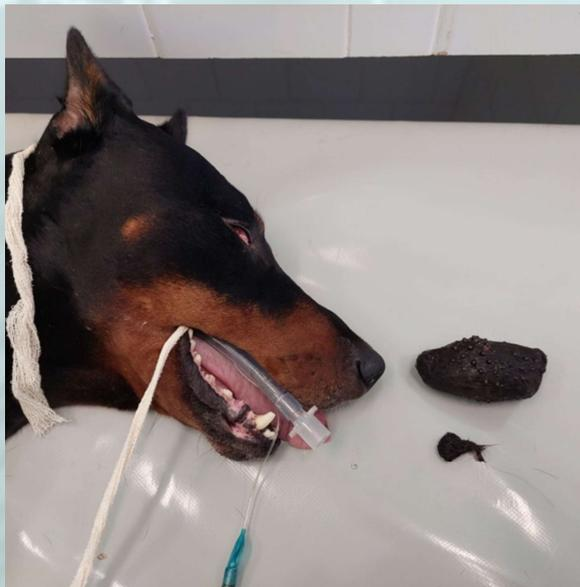

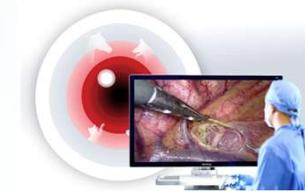

Corpora aliena



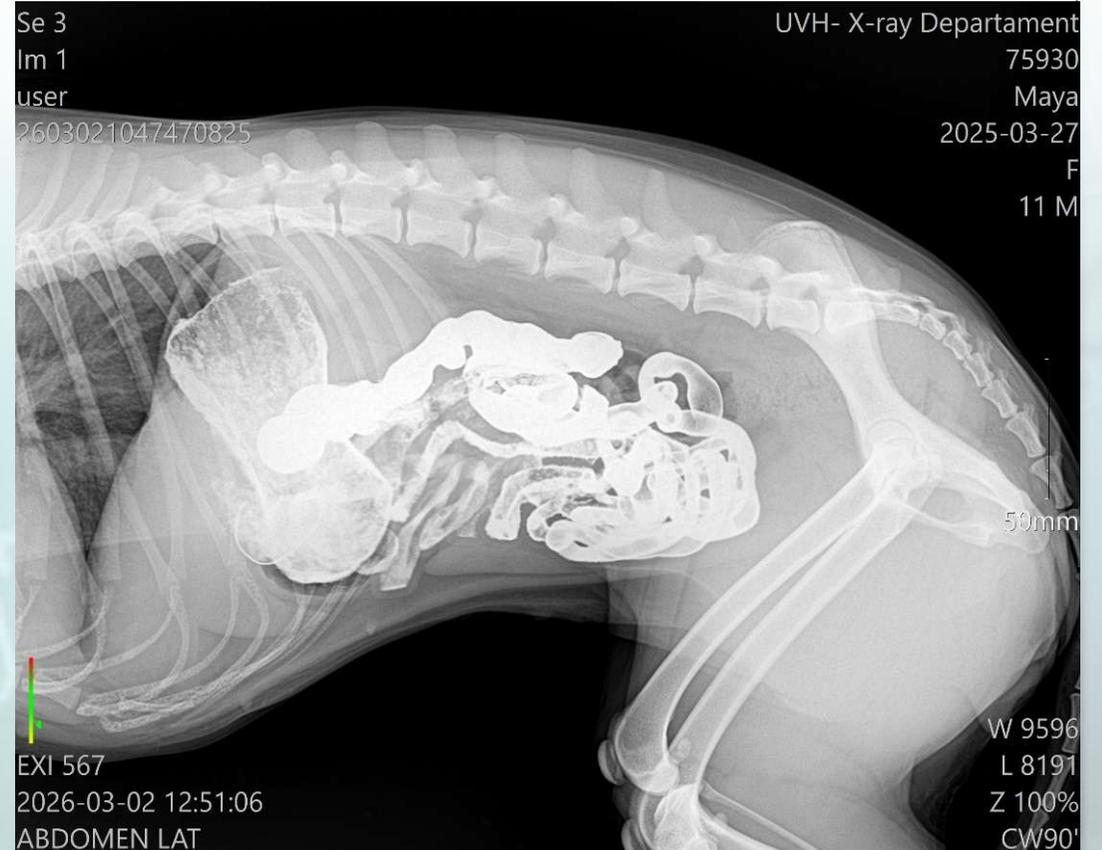

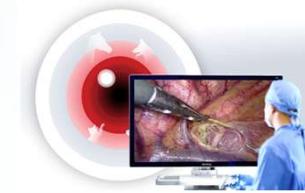

Corpora aliena





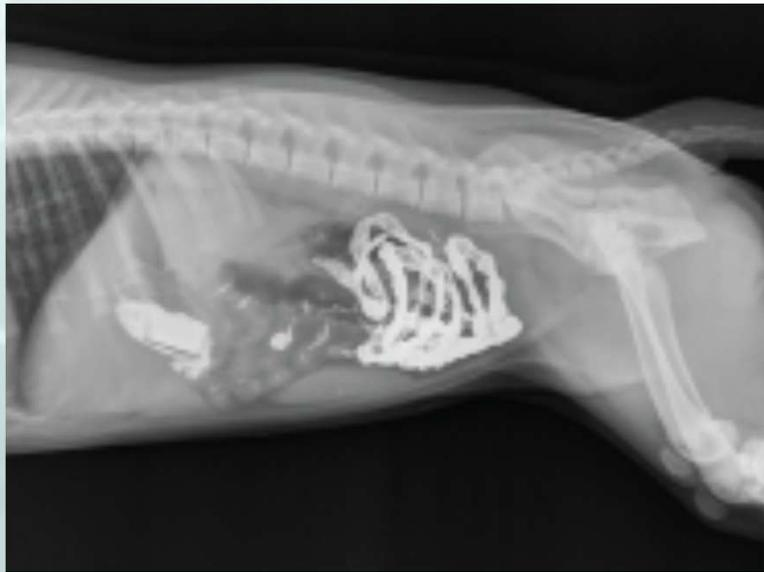

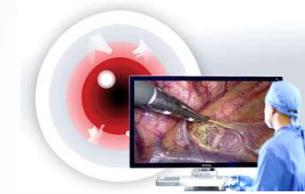

Corpora aliena



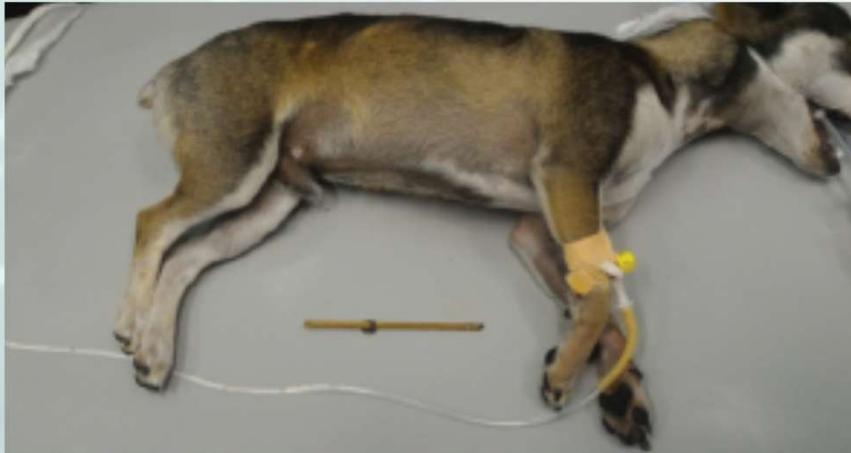

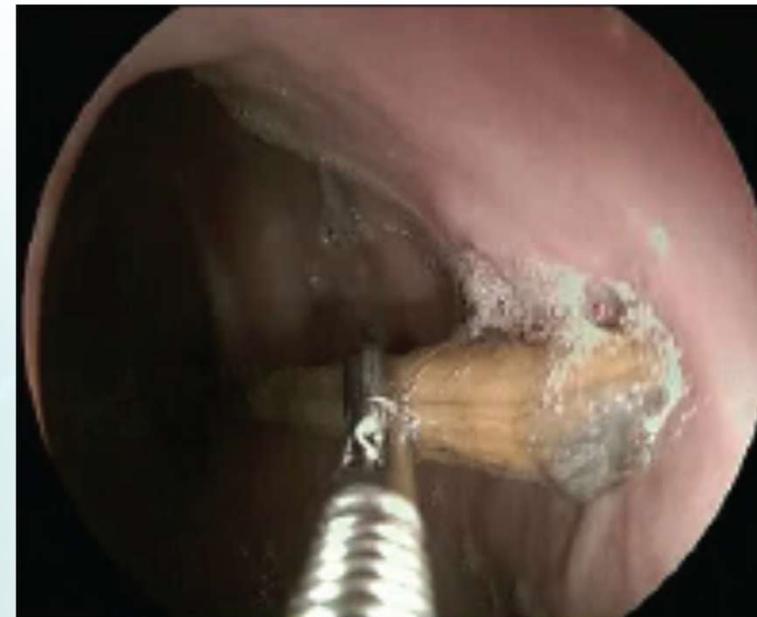

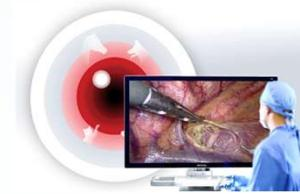

Corpora aliena



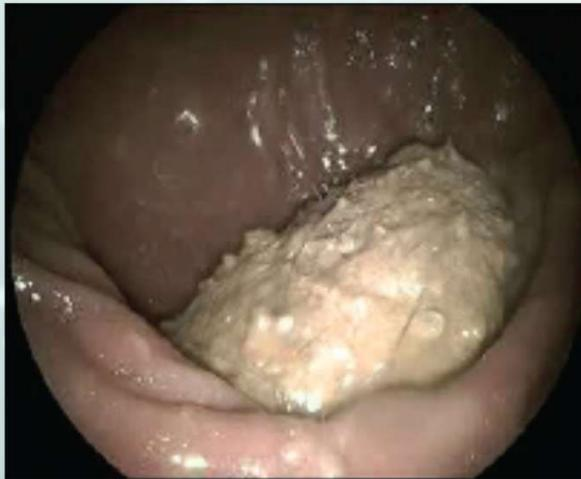

Corpora aliena





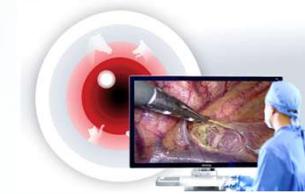

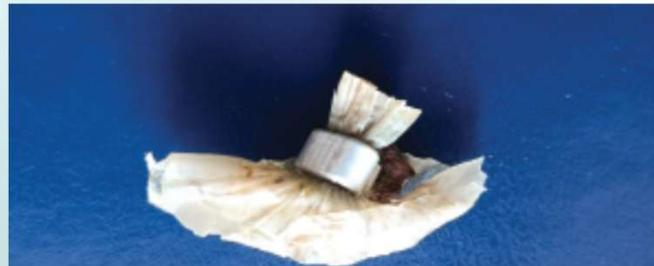

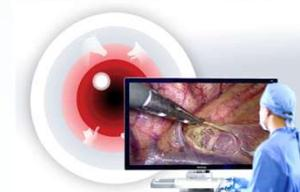

Corpora aliena

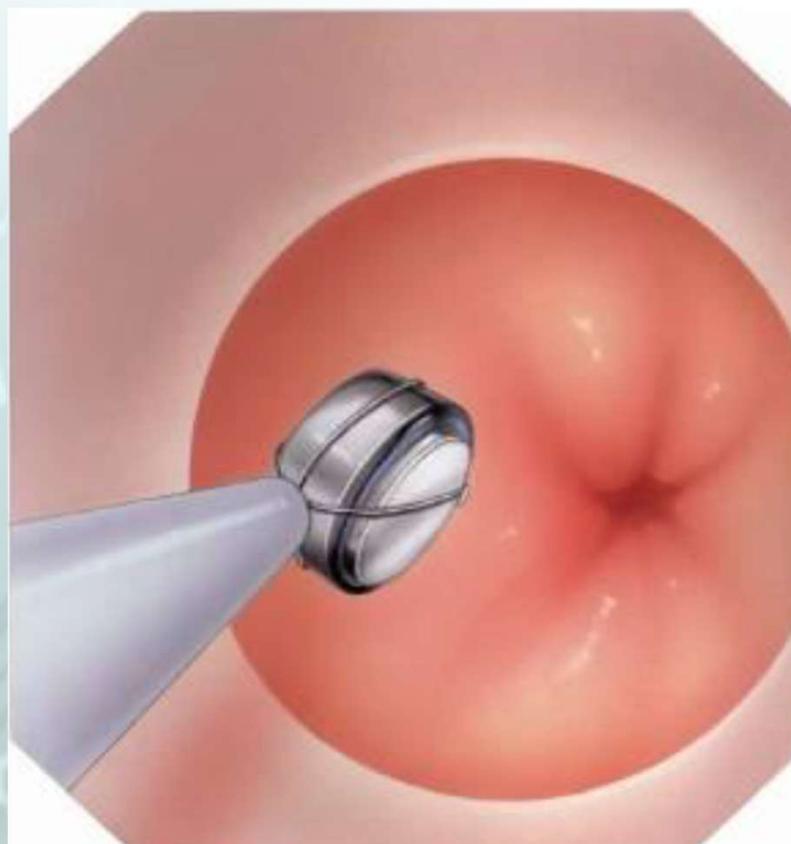

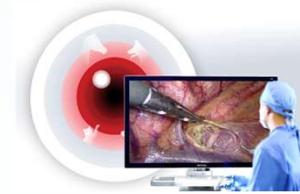

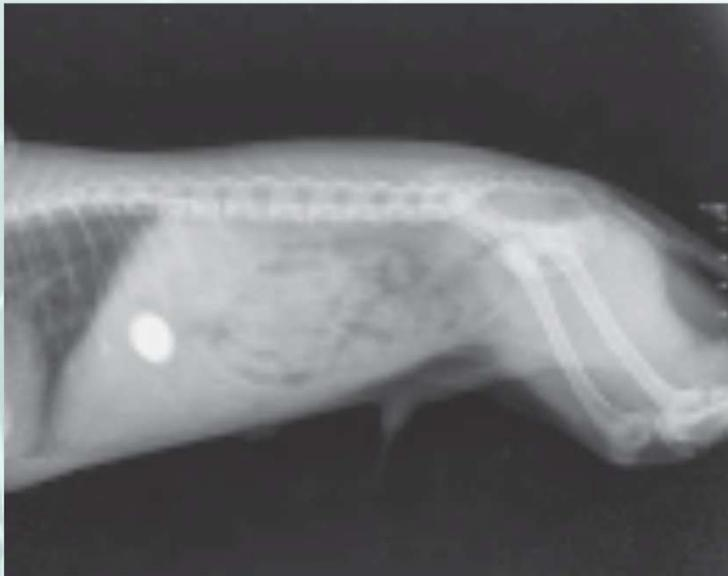

Corpora aliena



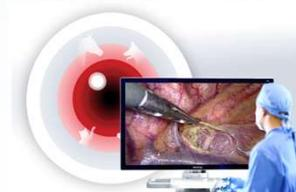

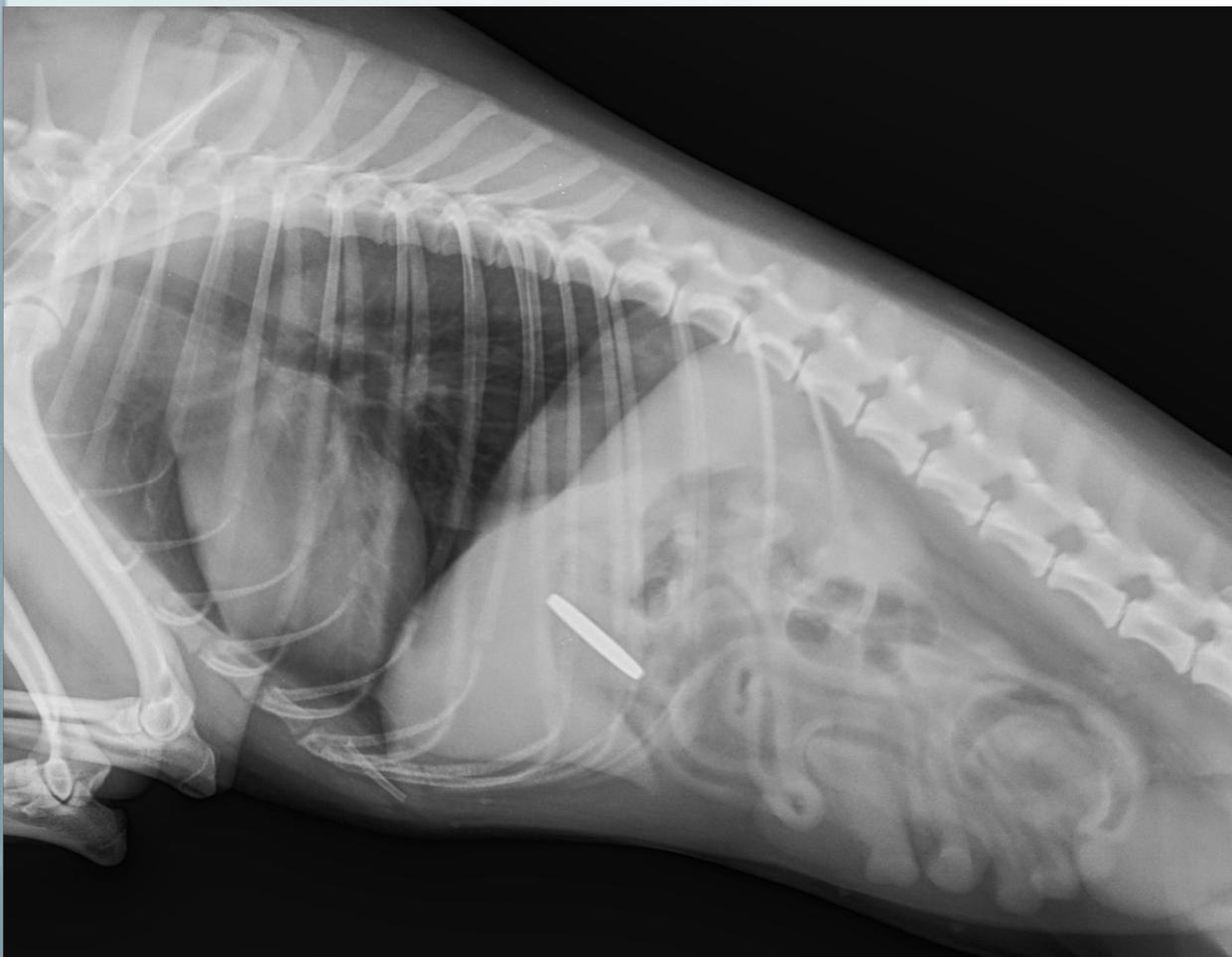

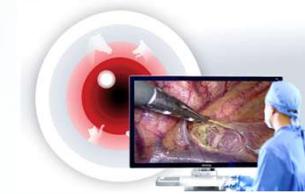

Corpora aliena



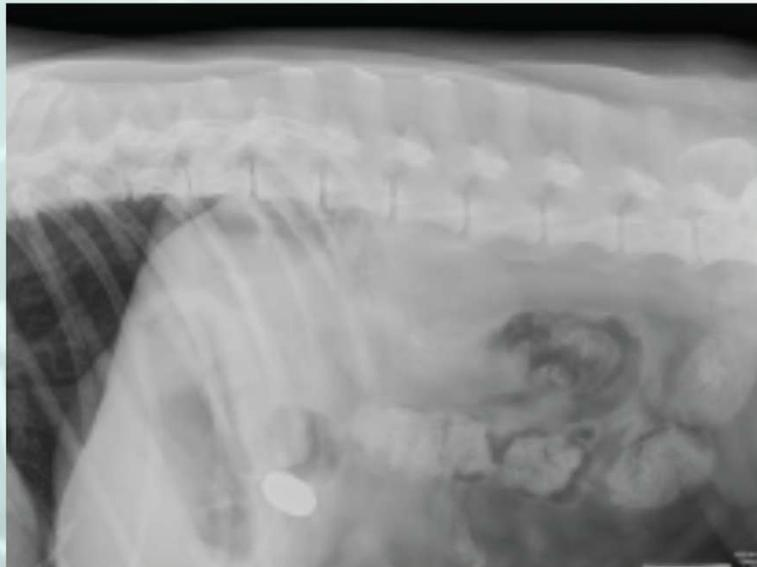

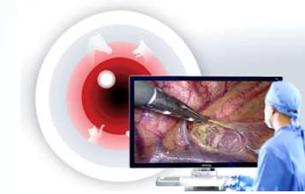

EURO





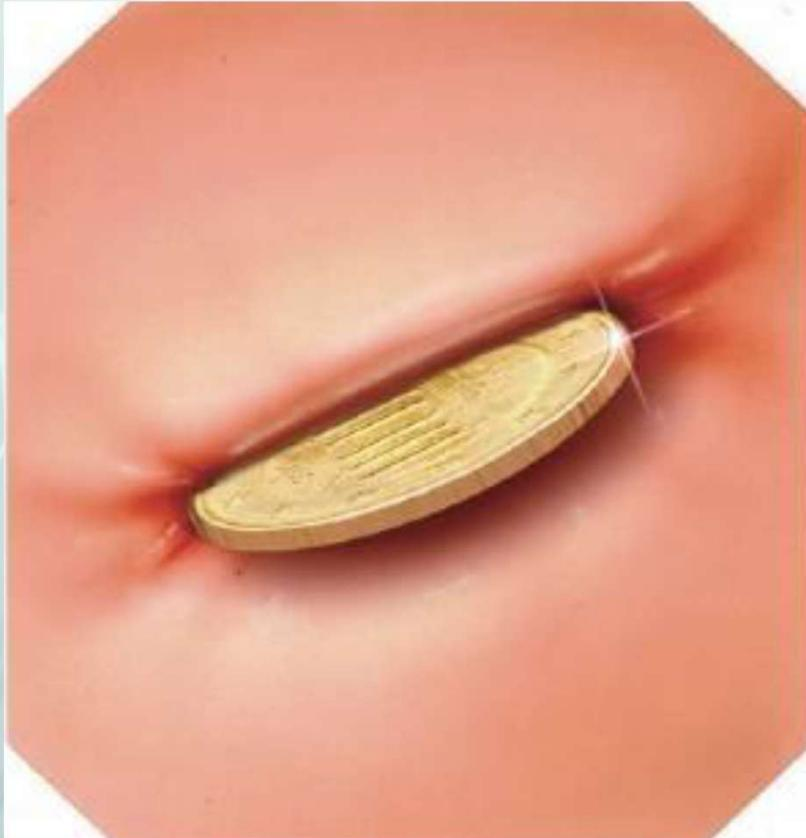

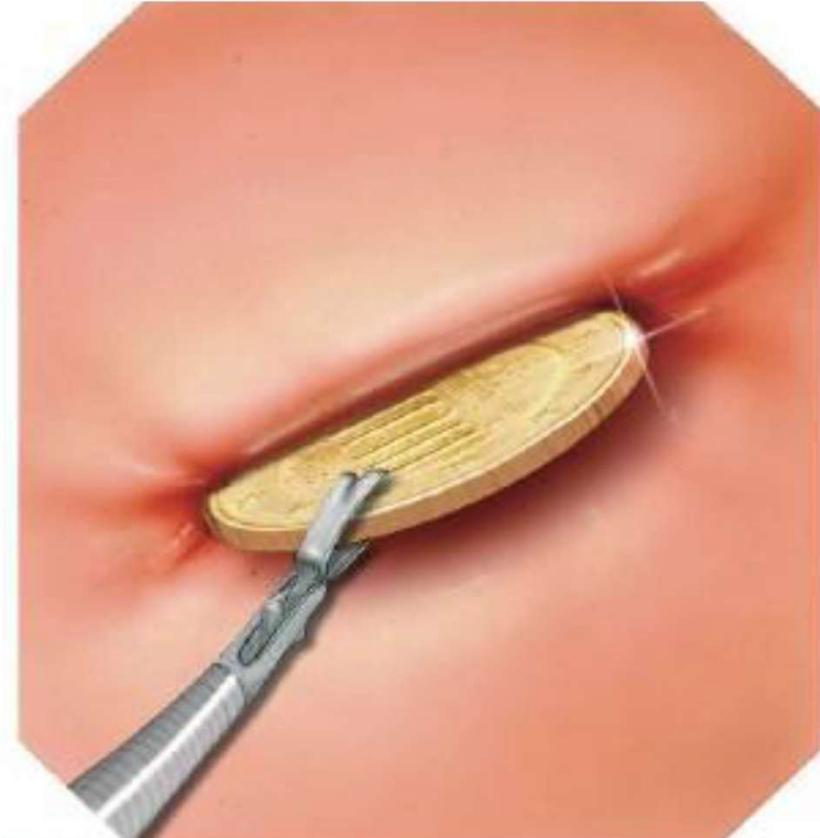

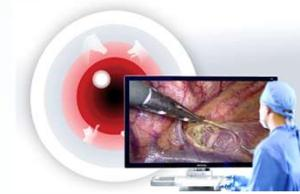

OVERTUBE





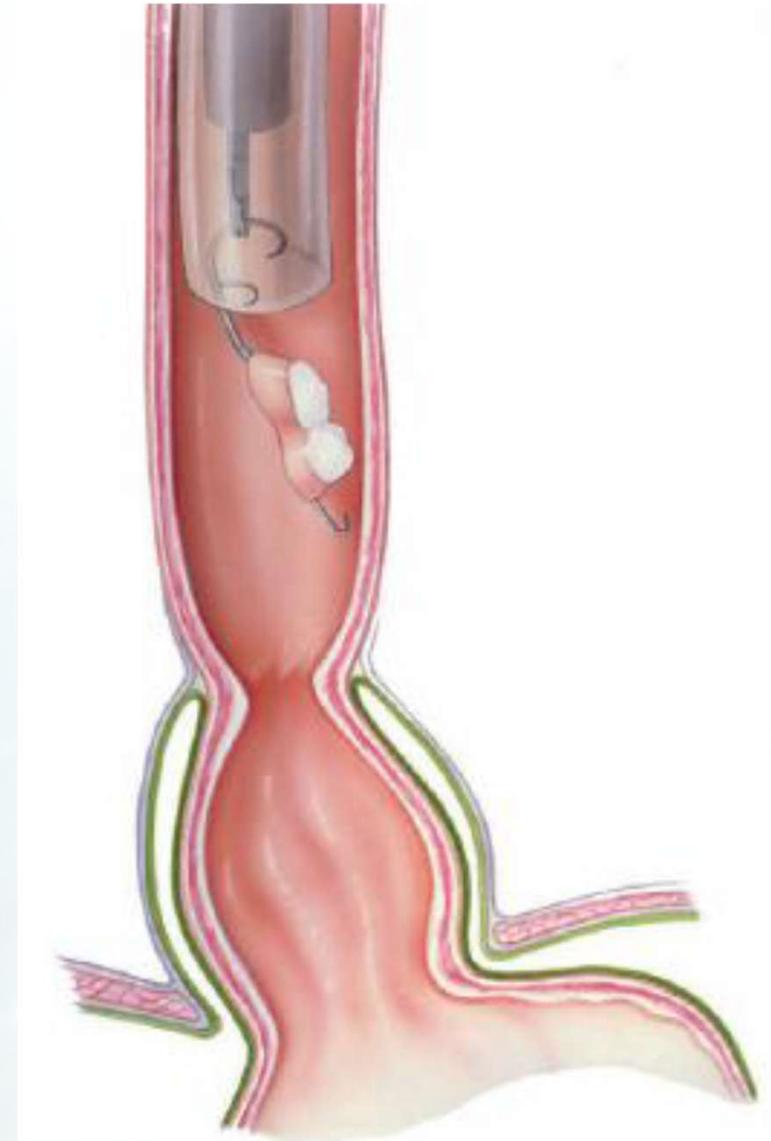

КУКИЧКА

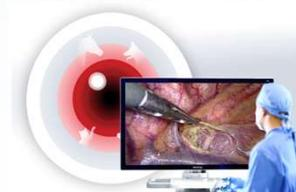

infinita
academy

Въведение в ендоскопията

ОСНОВНО НИВО

10-11 март 2026 г.





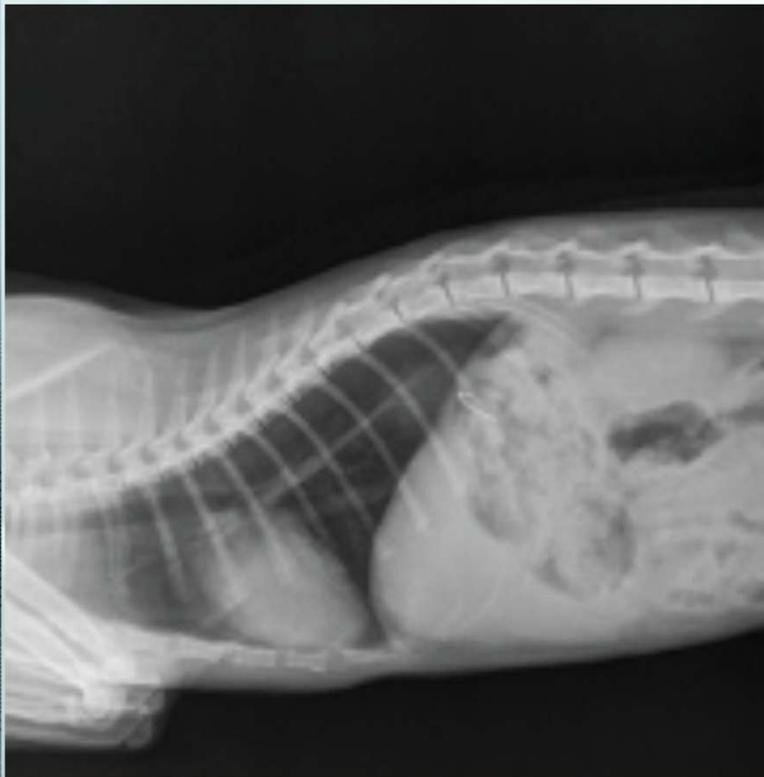

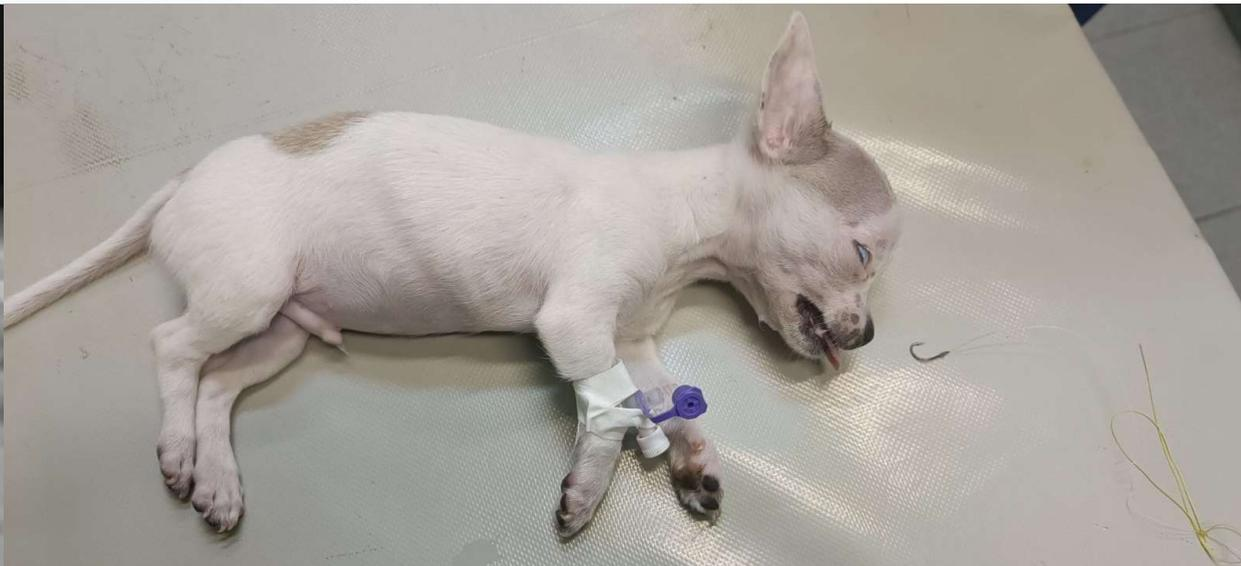

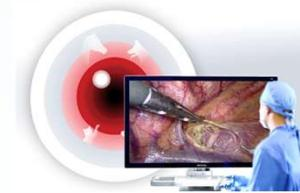

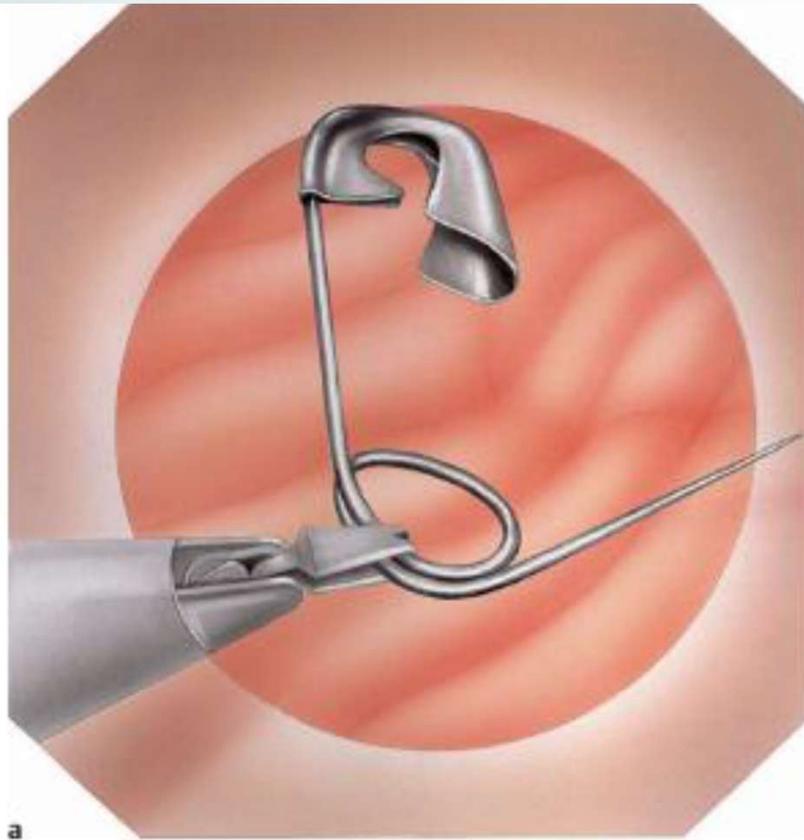

a





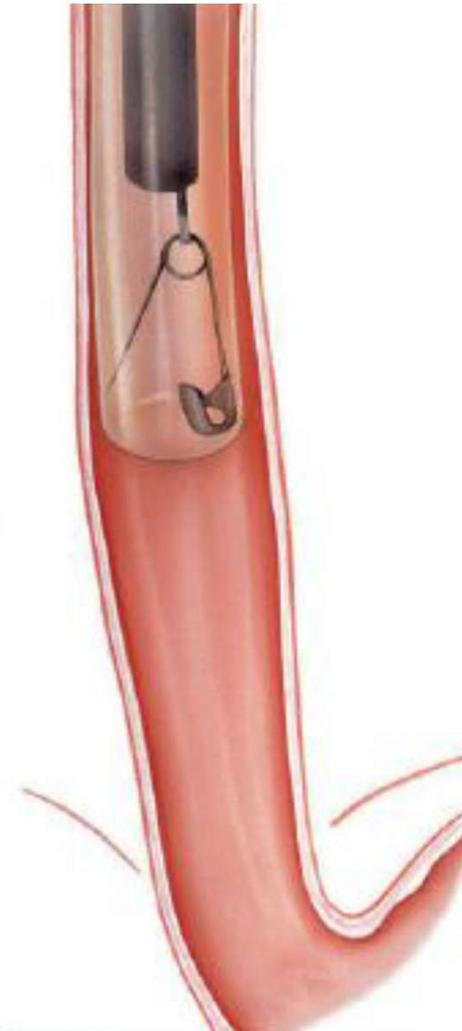

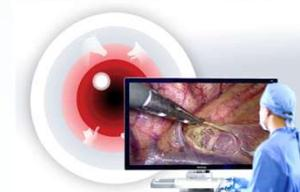

Дръжте на дистанция





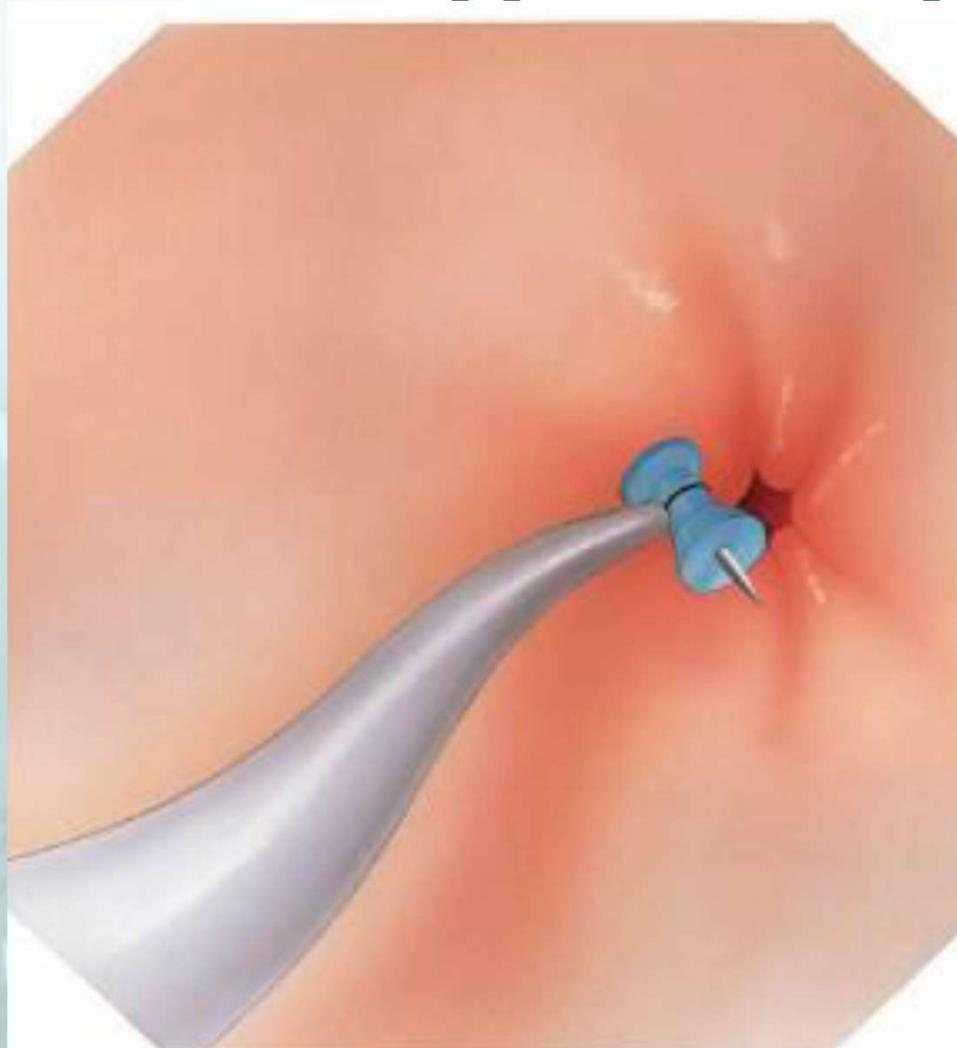

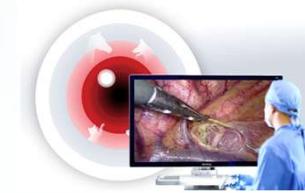

Corpora aliena



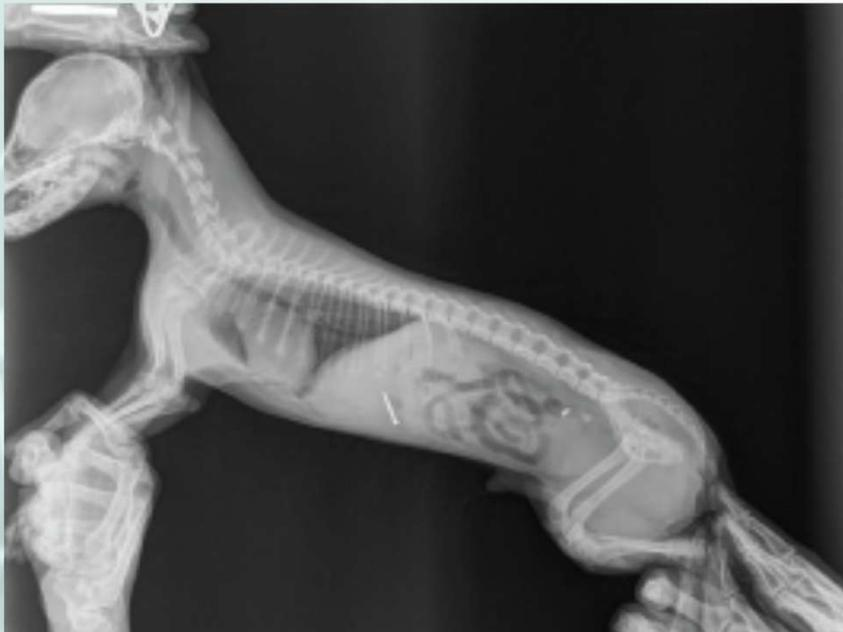

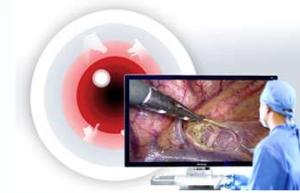

Torsio ventriculi



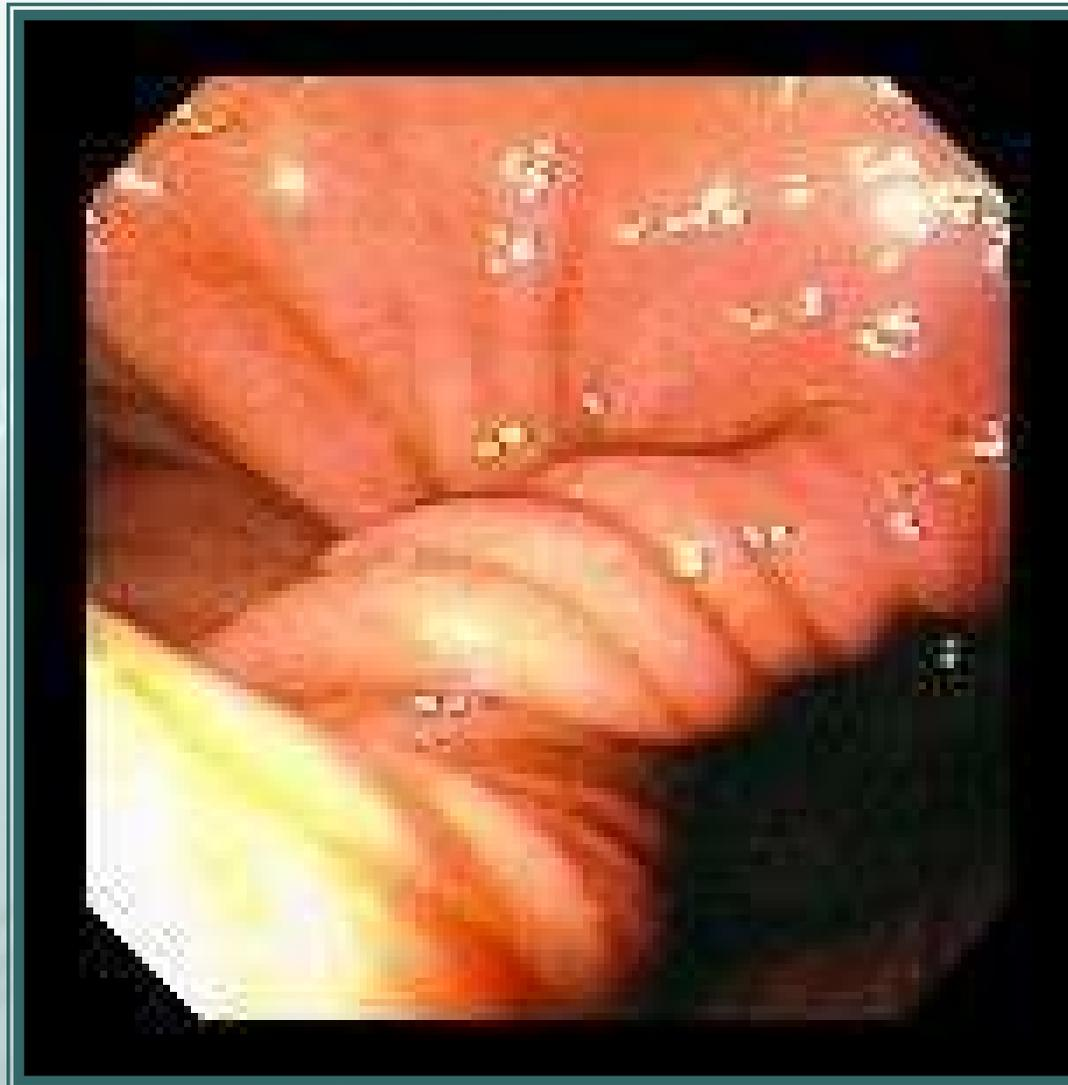

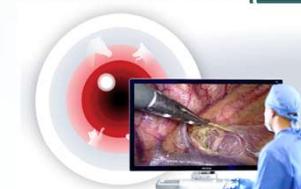

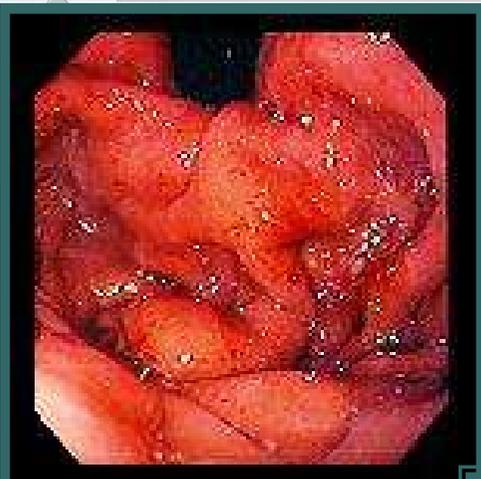

Gastritis





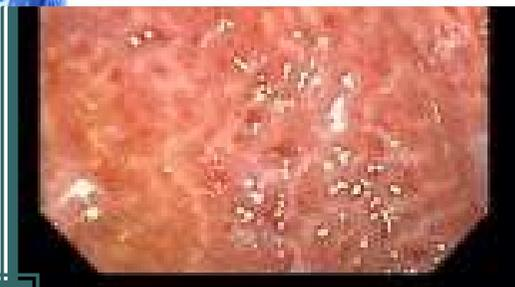

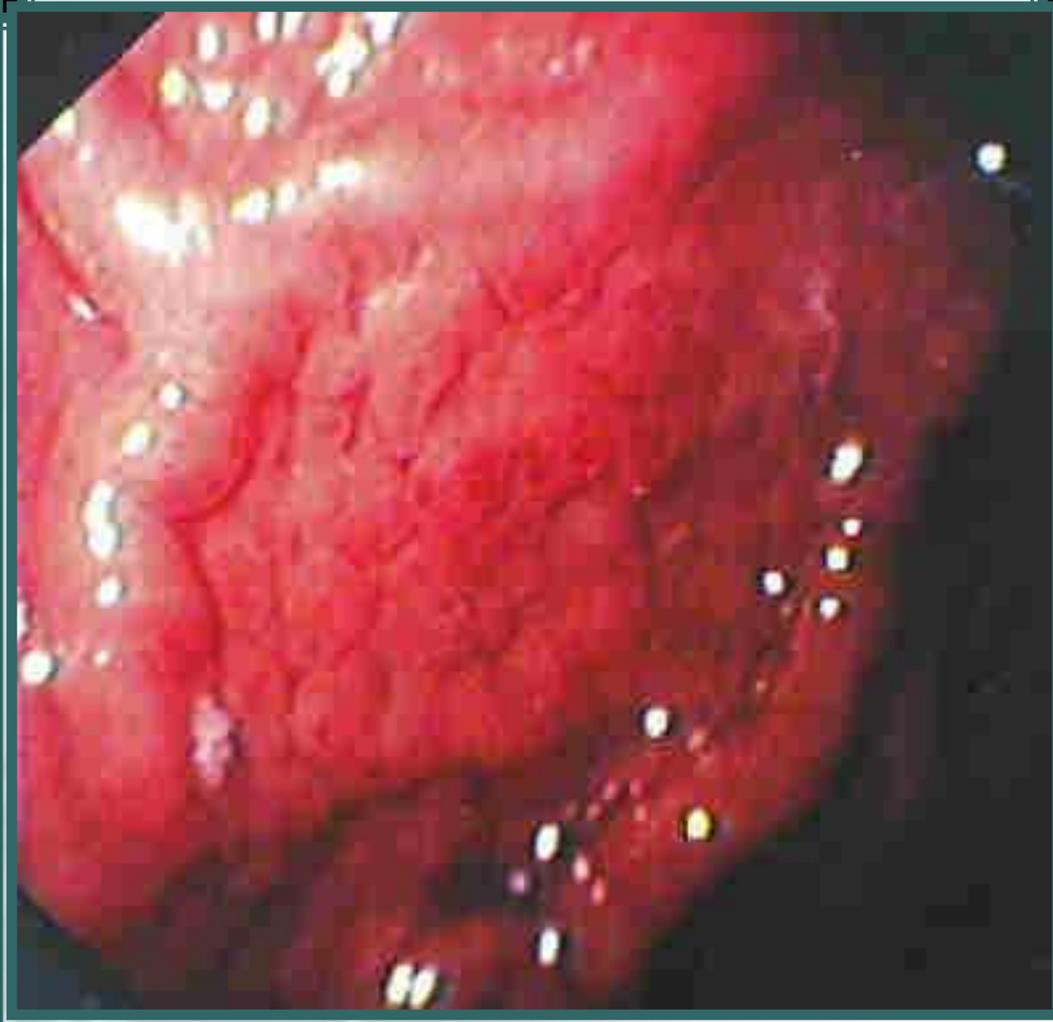

СТОМАХ - кървене





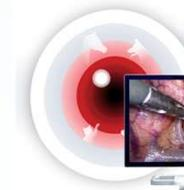

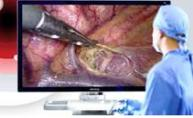

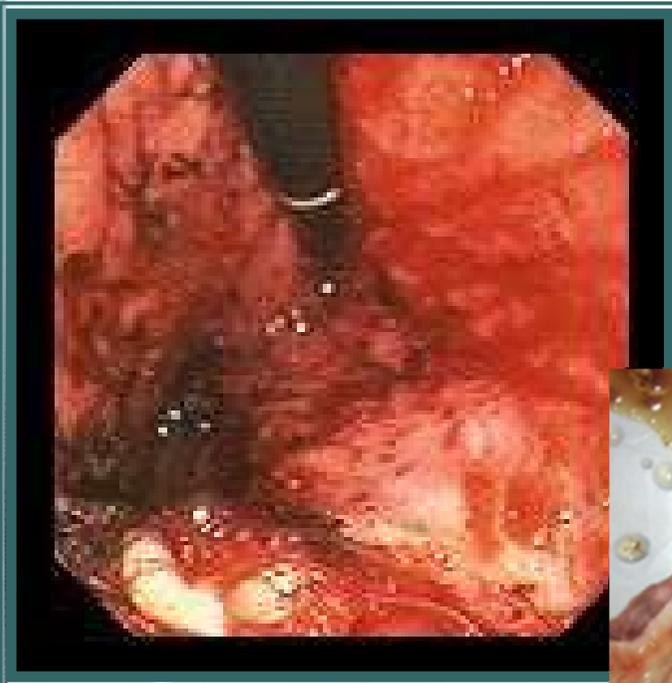

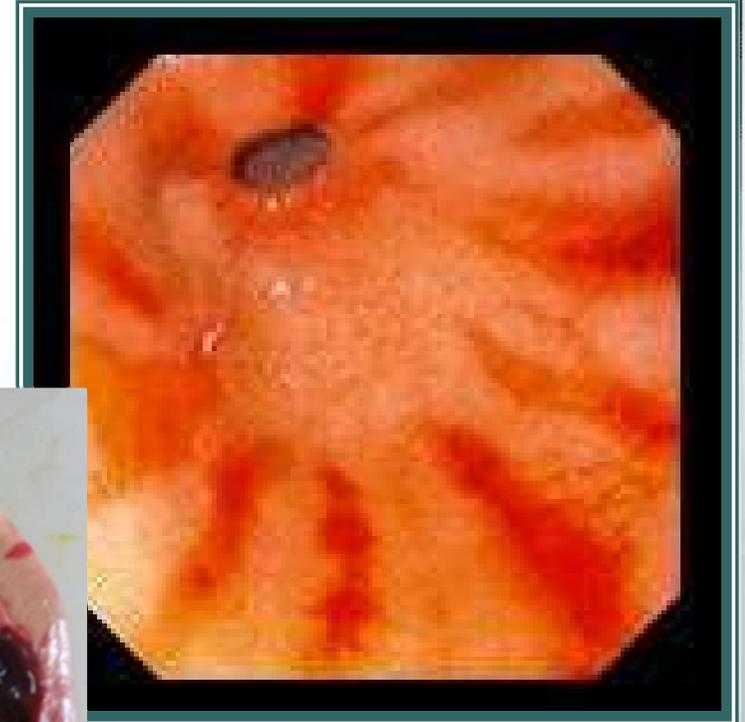

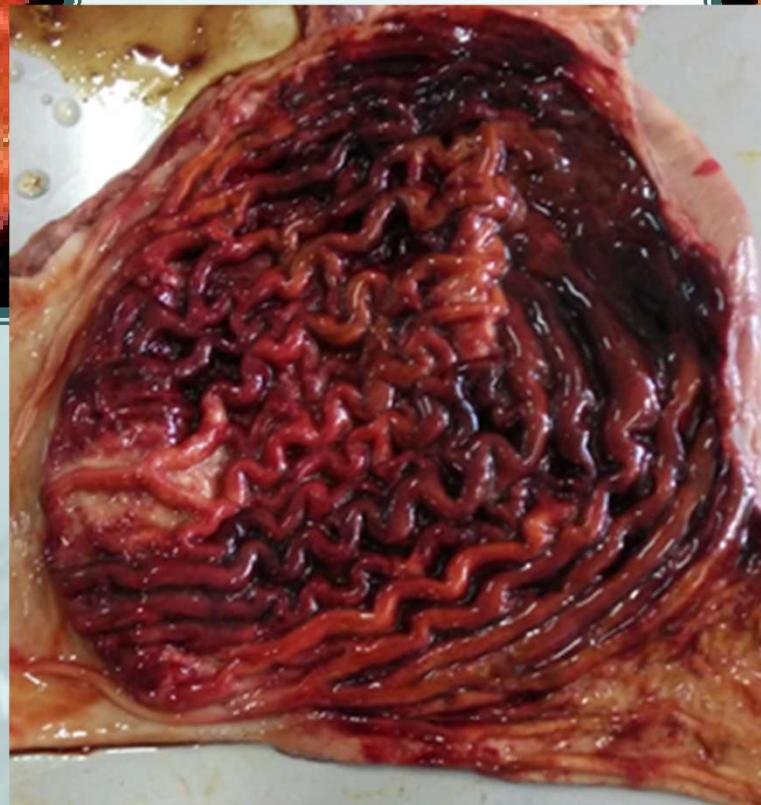

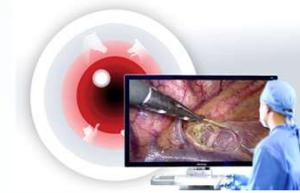

Ulcus ventriculi



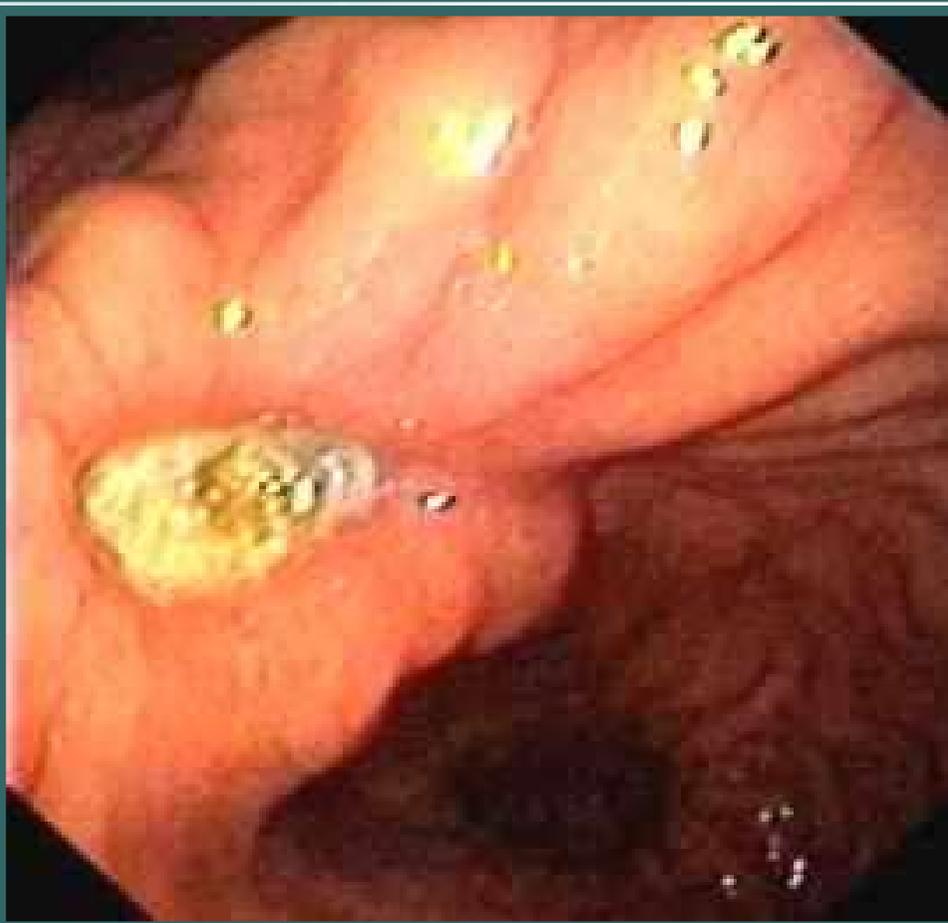

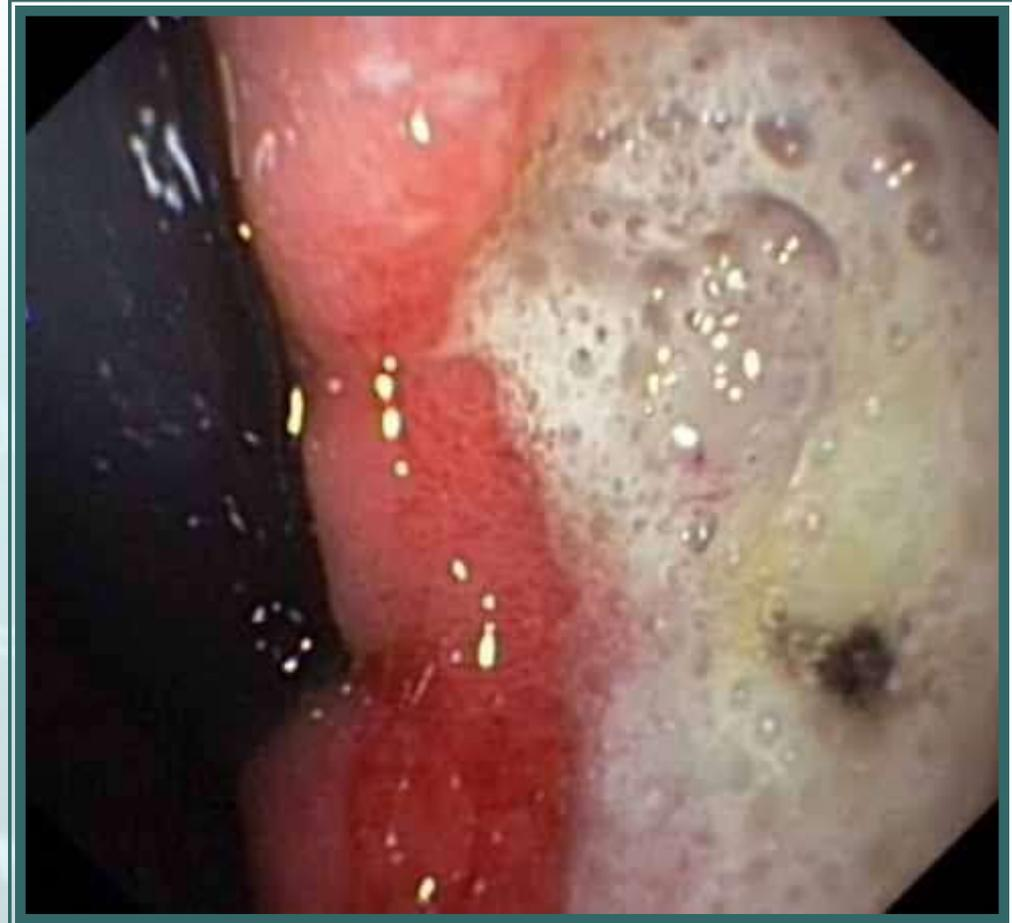

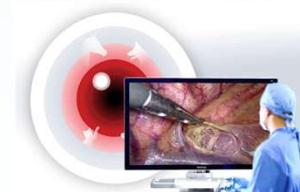

СТОМАХ – кървяща язва





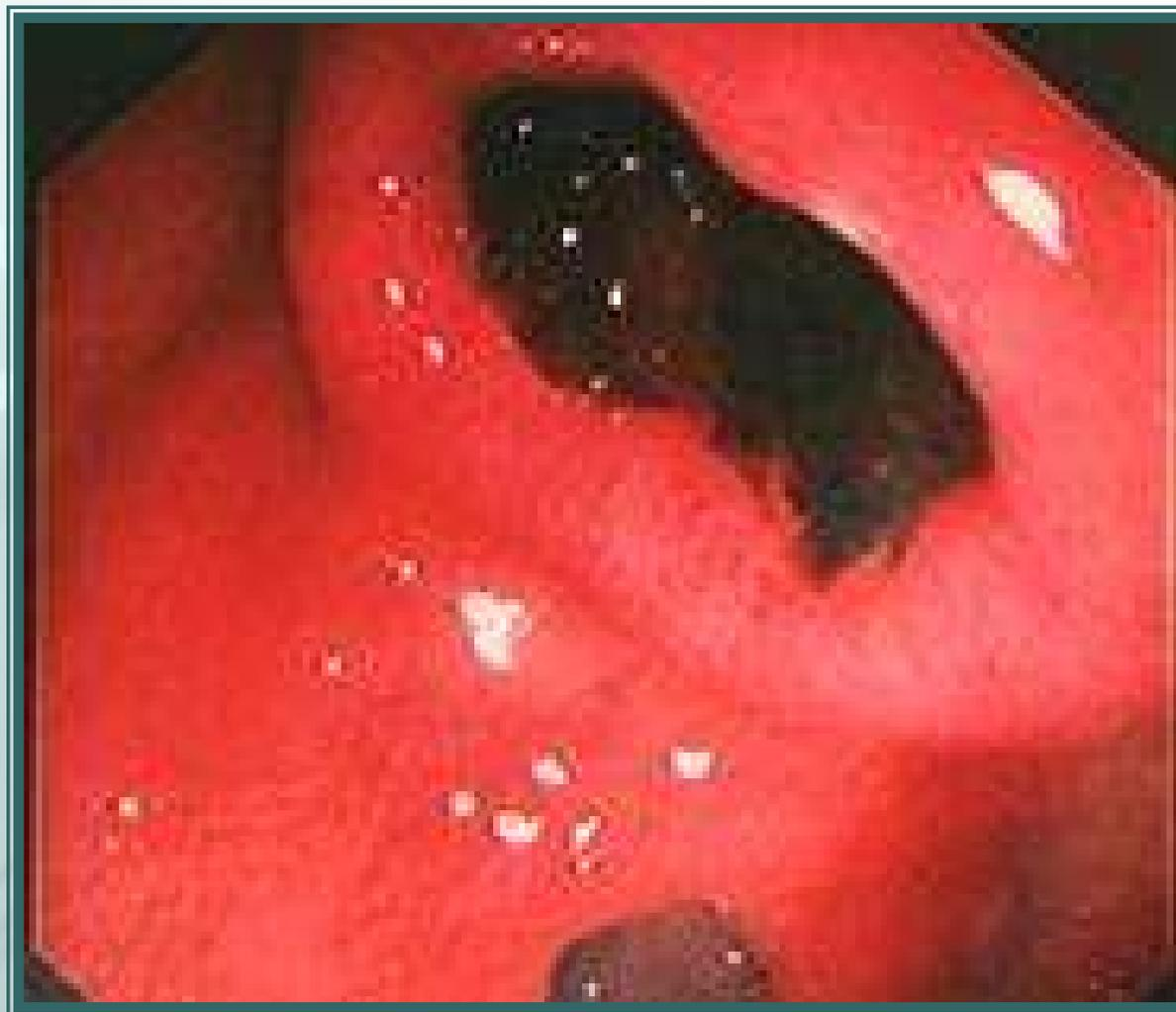

Ulcus pylori



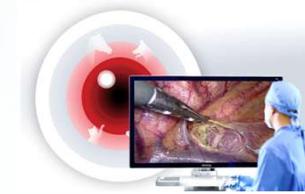

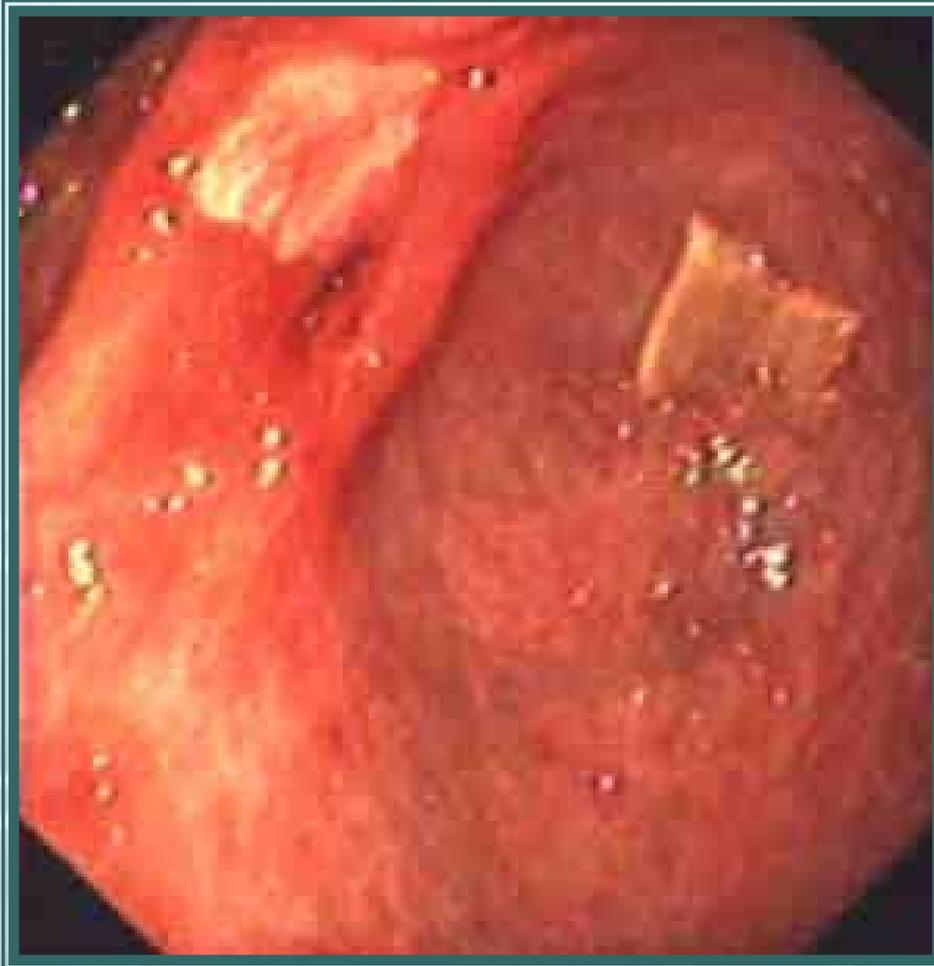

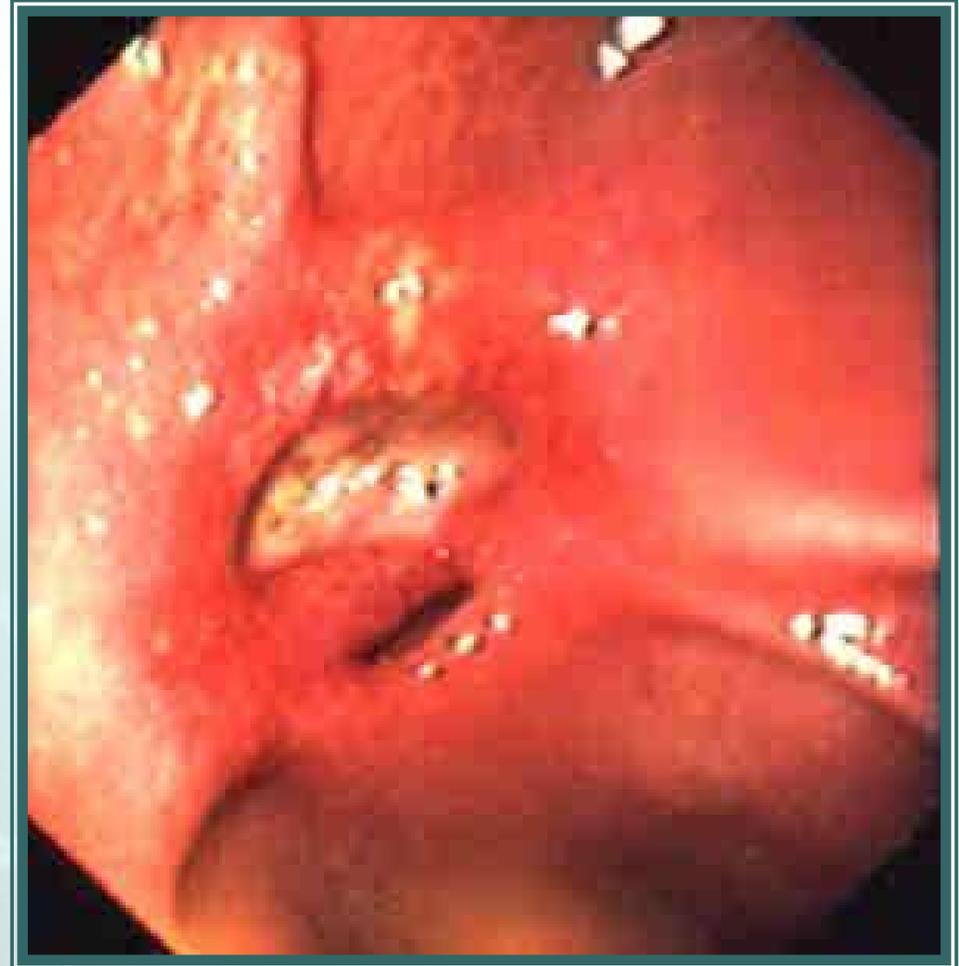

СТОМАХ - polyp





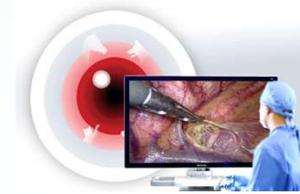

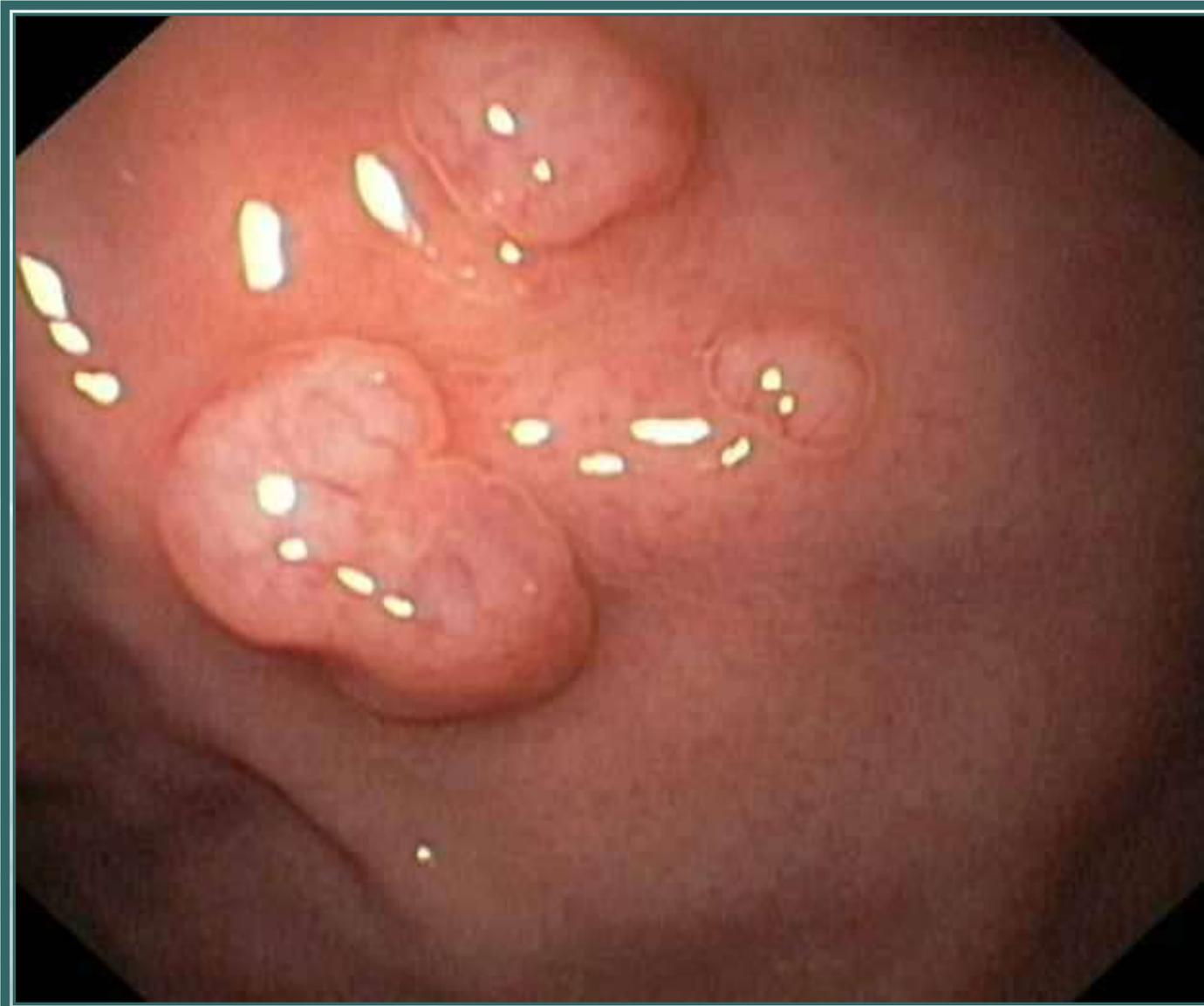

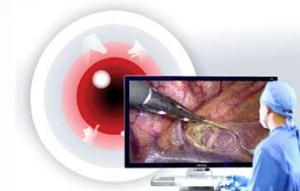

Пилорна стеноза





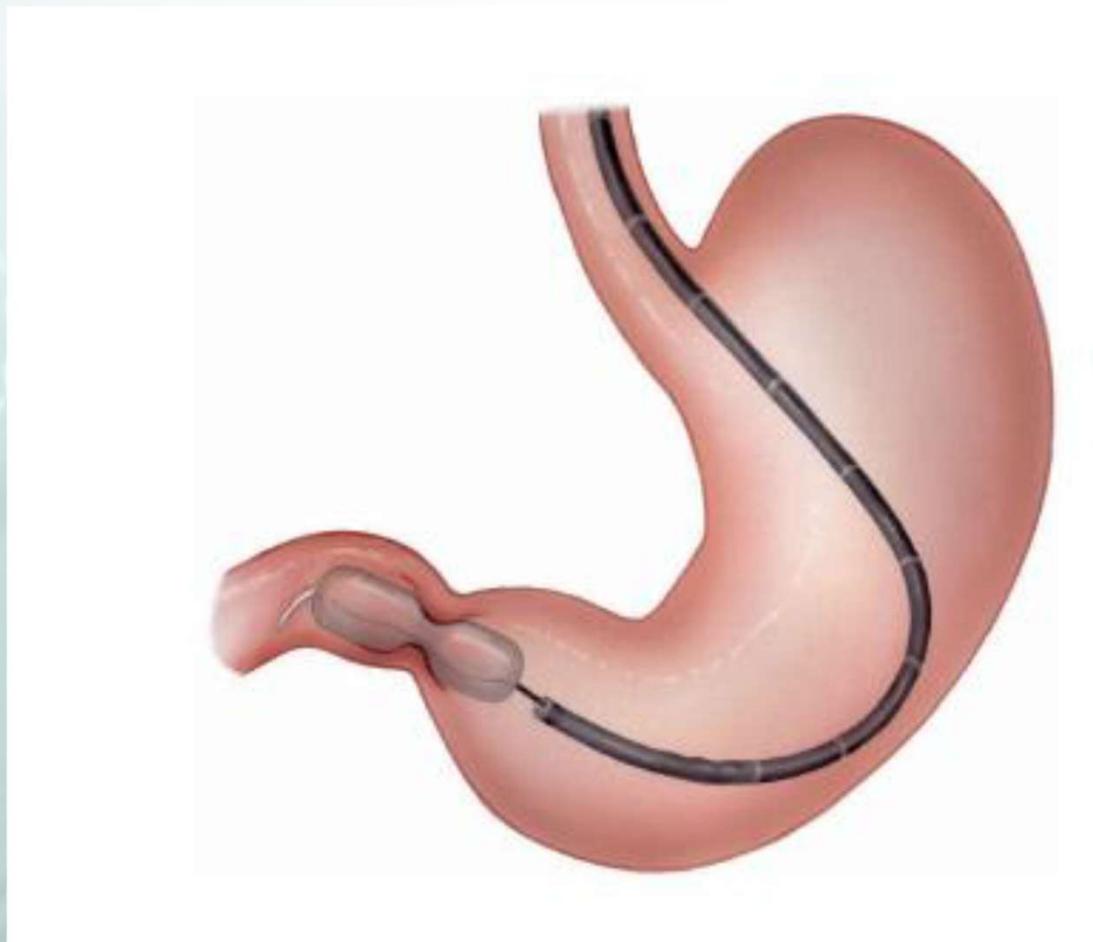

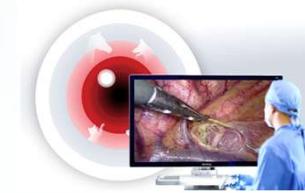

ЧЕСТОТА НА ДИАГНОЗИТЕ

